Anatomia patologica

Pancreas

Cisti peripancreatica



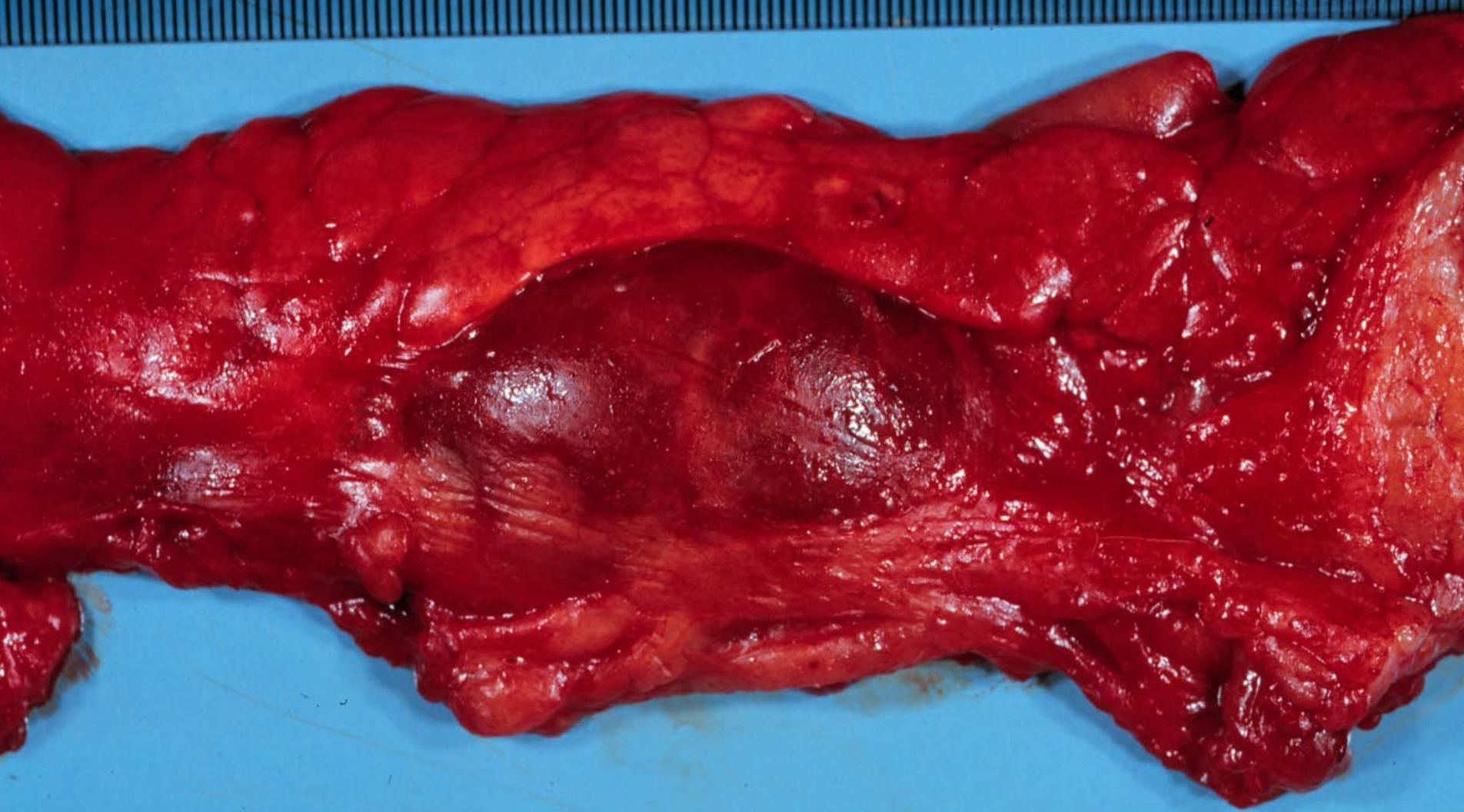

Gatto milze accessorie



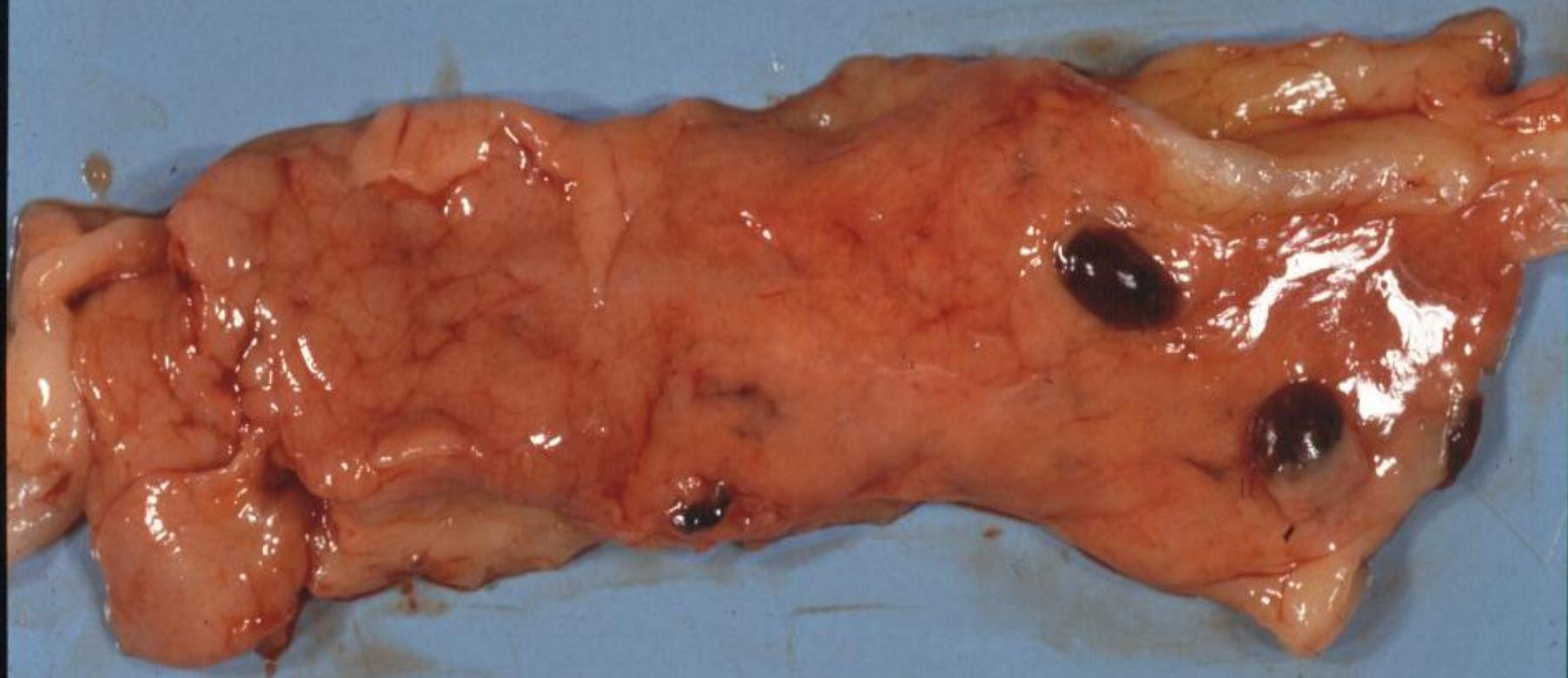

Cane atrofia



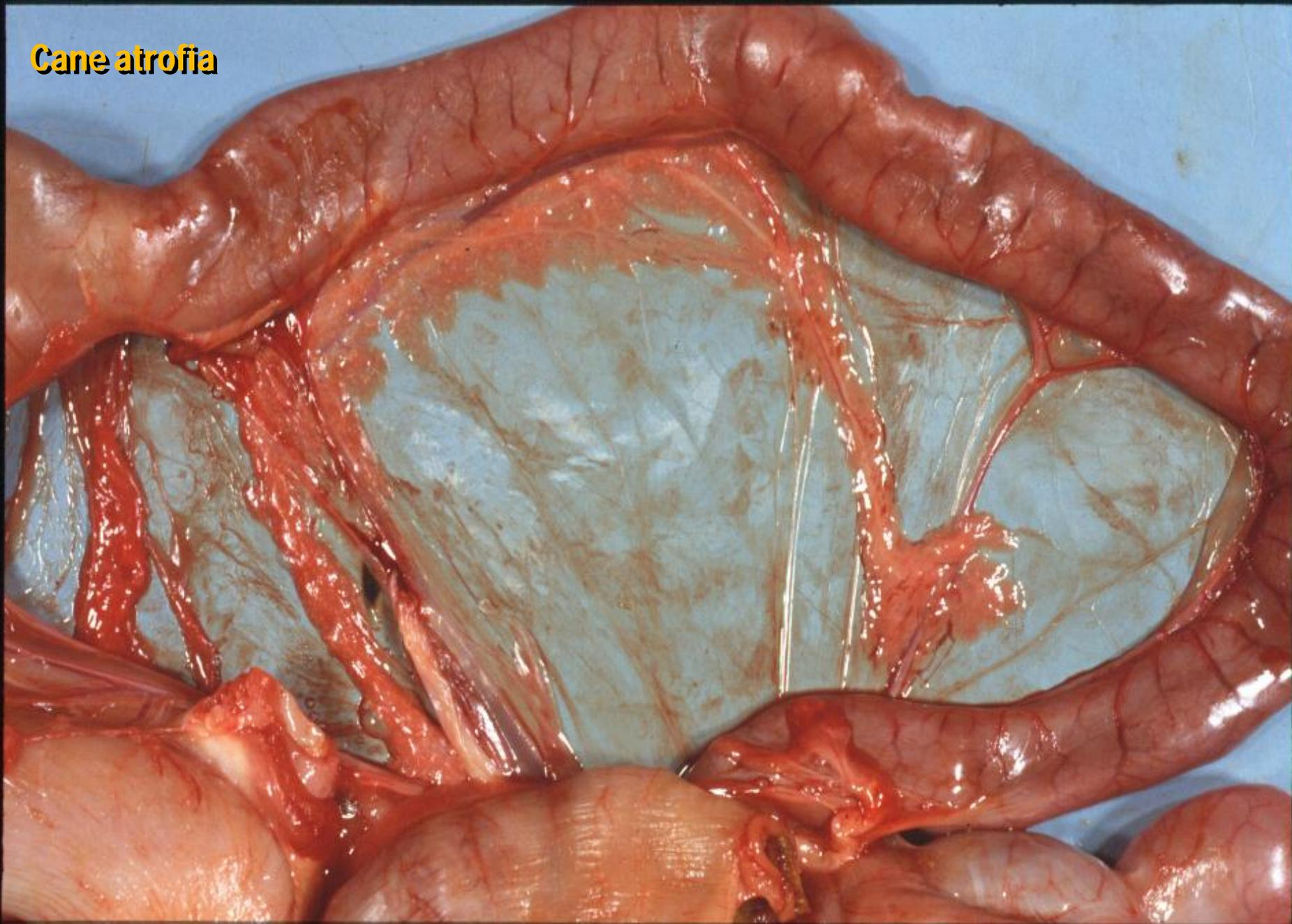

Suino edema



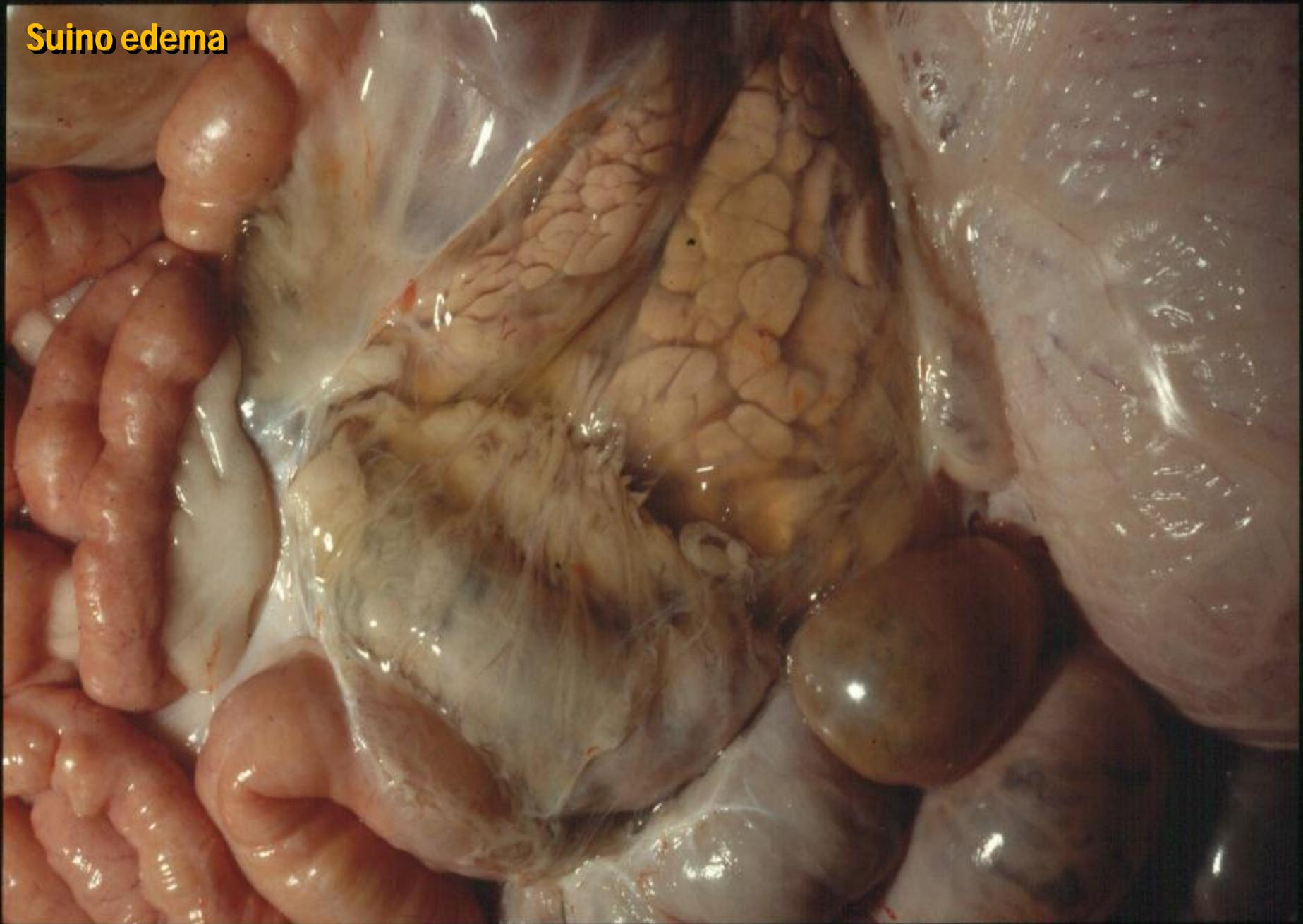

Gatto edema



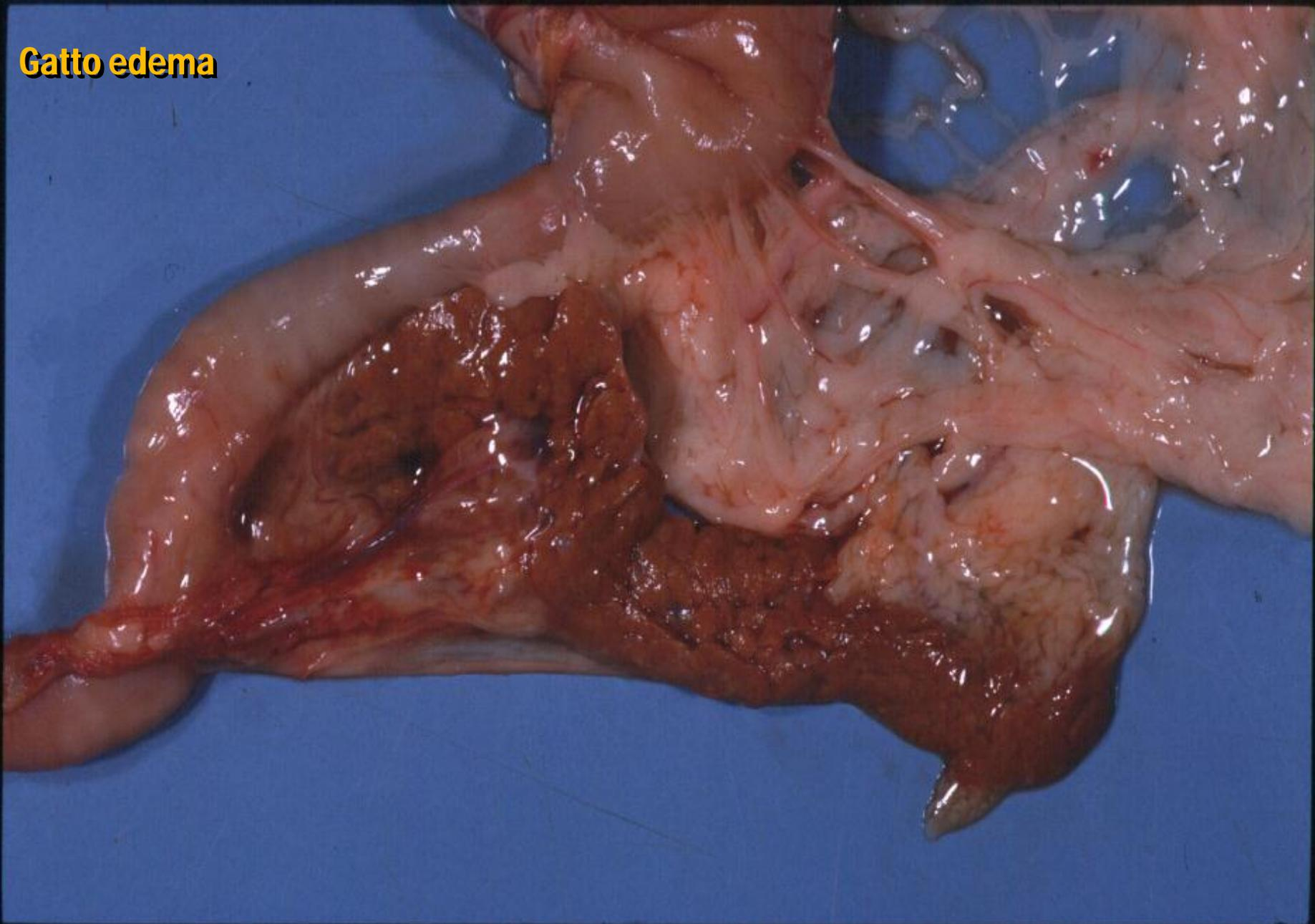

Cane emorragia



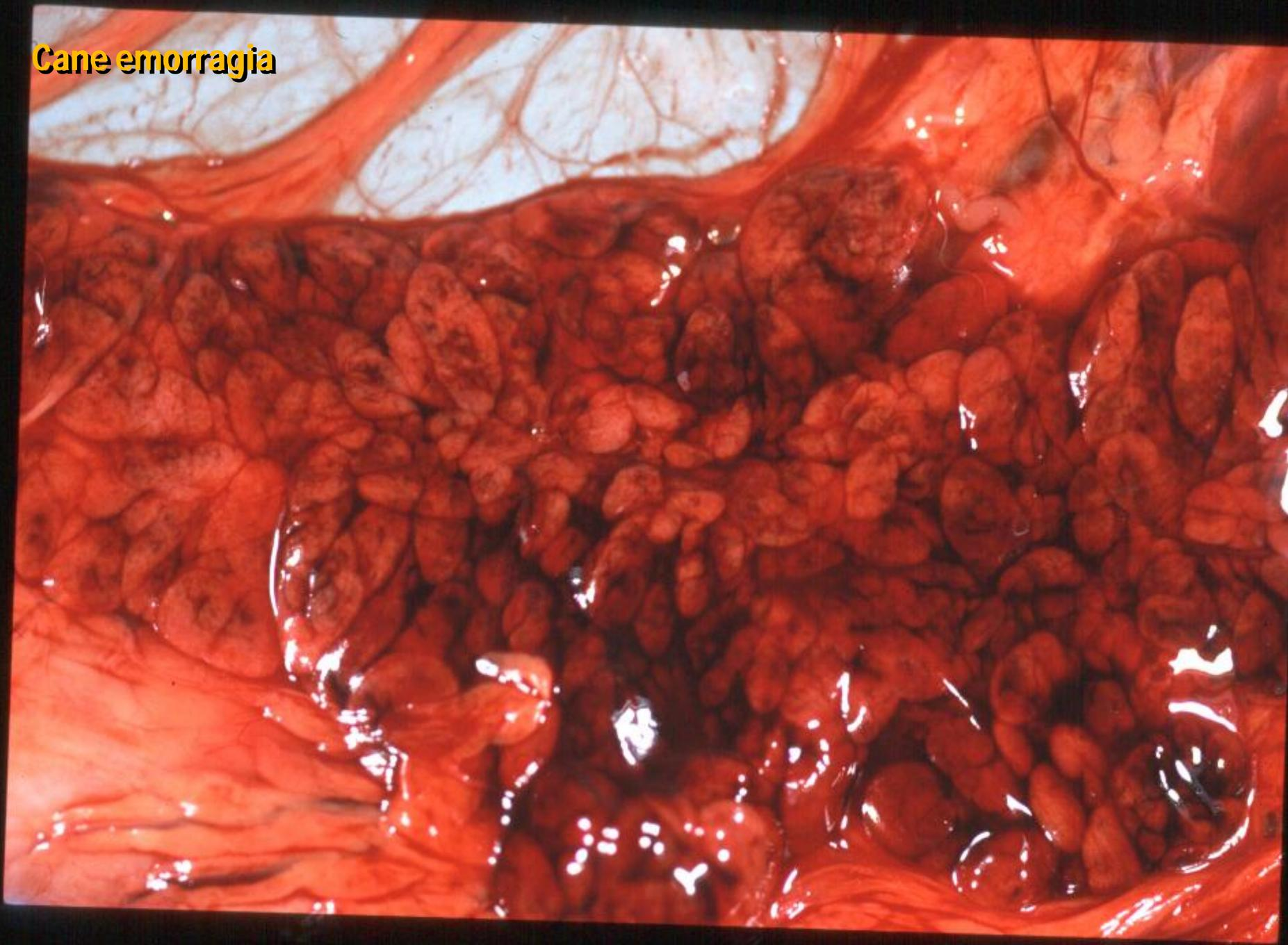

Gatto necrosi



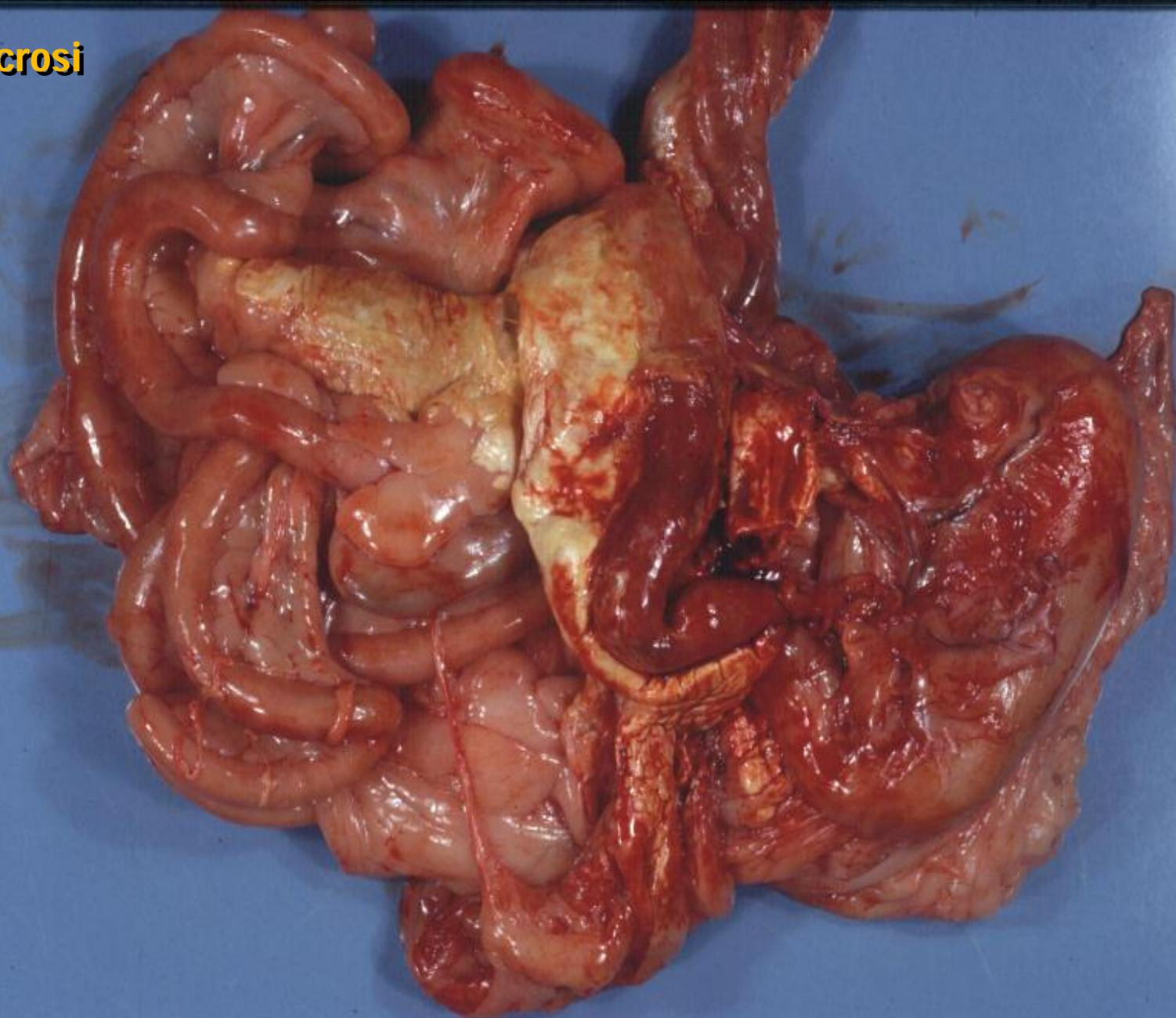

Gatto steatonecrosi

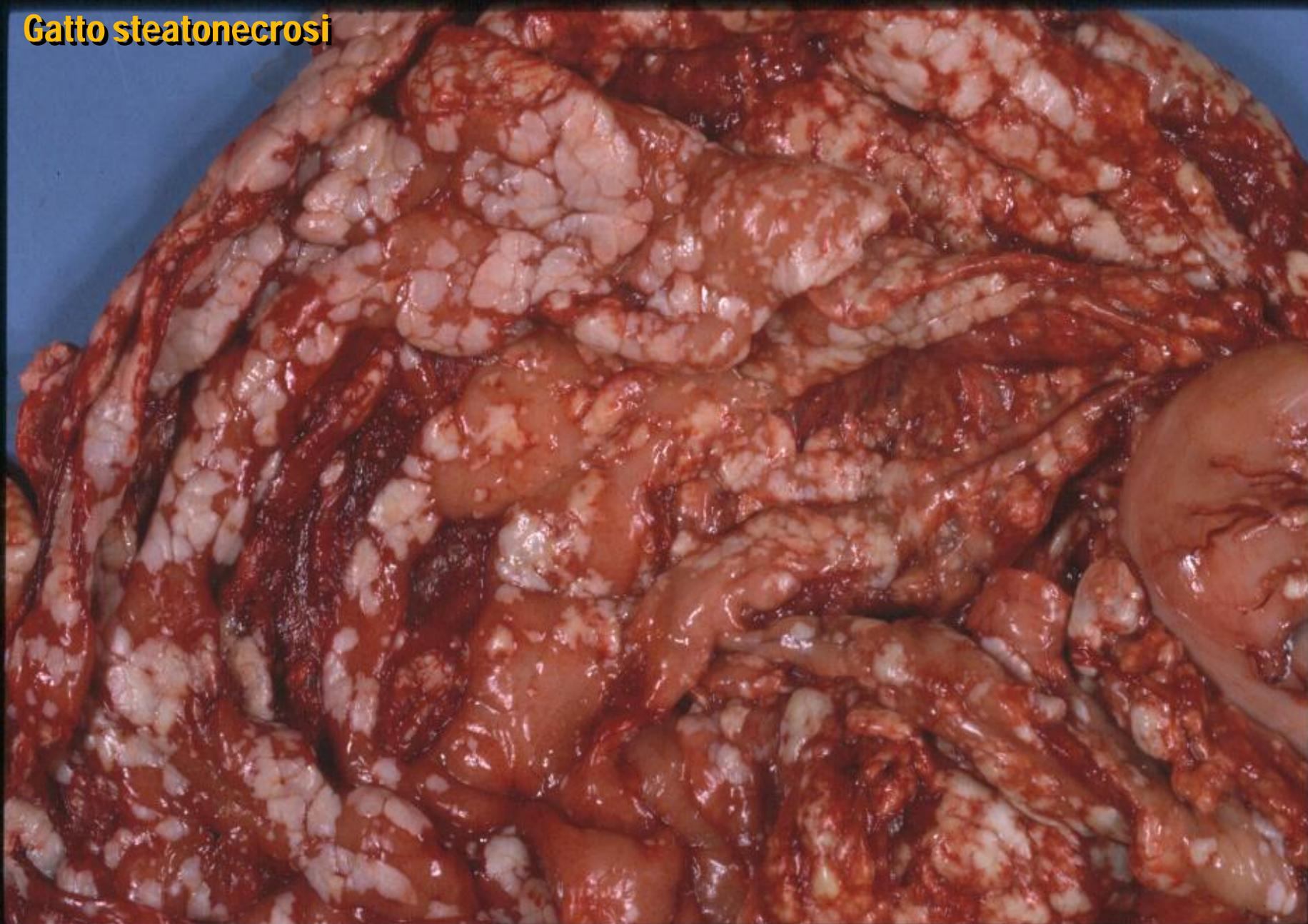

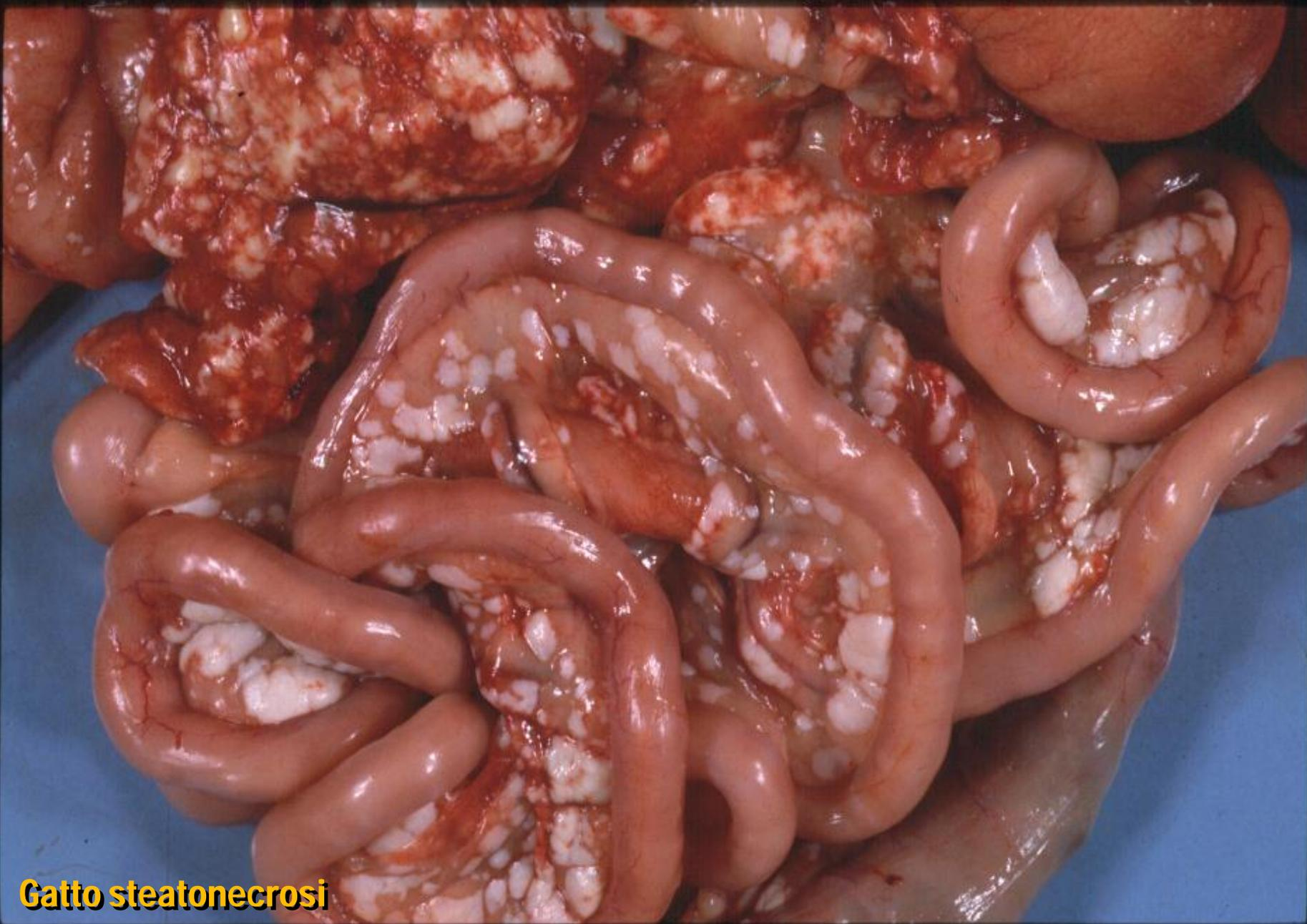

Gatto steatonecrosi

Visone scleria



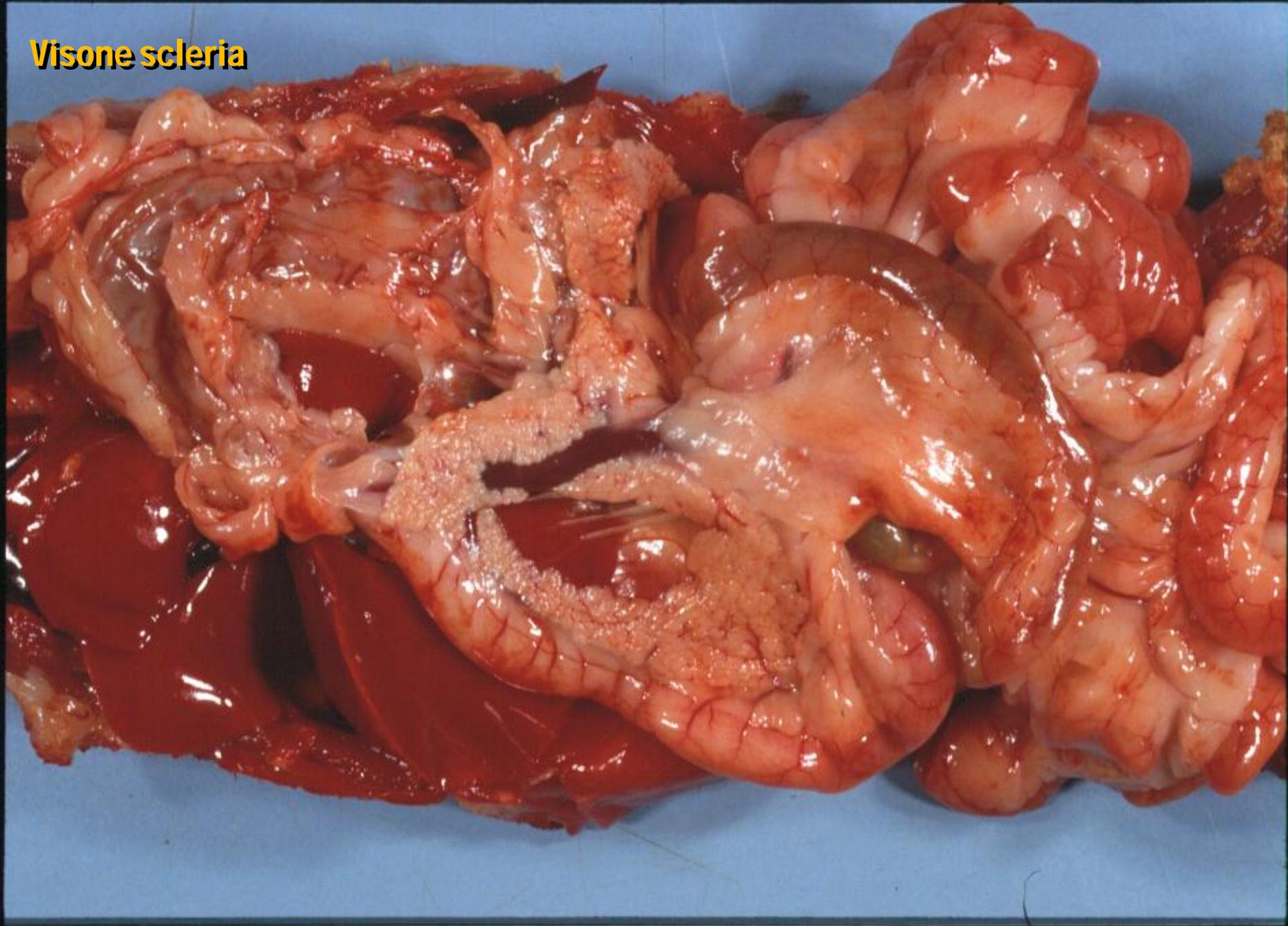

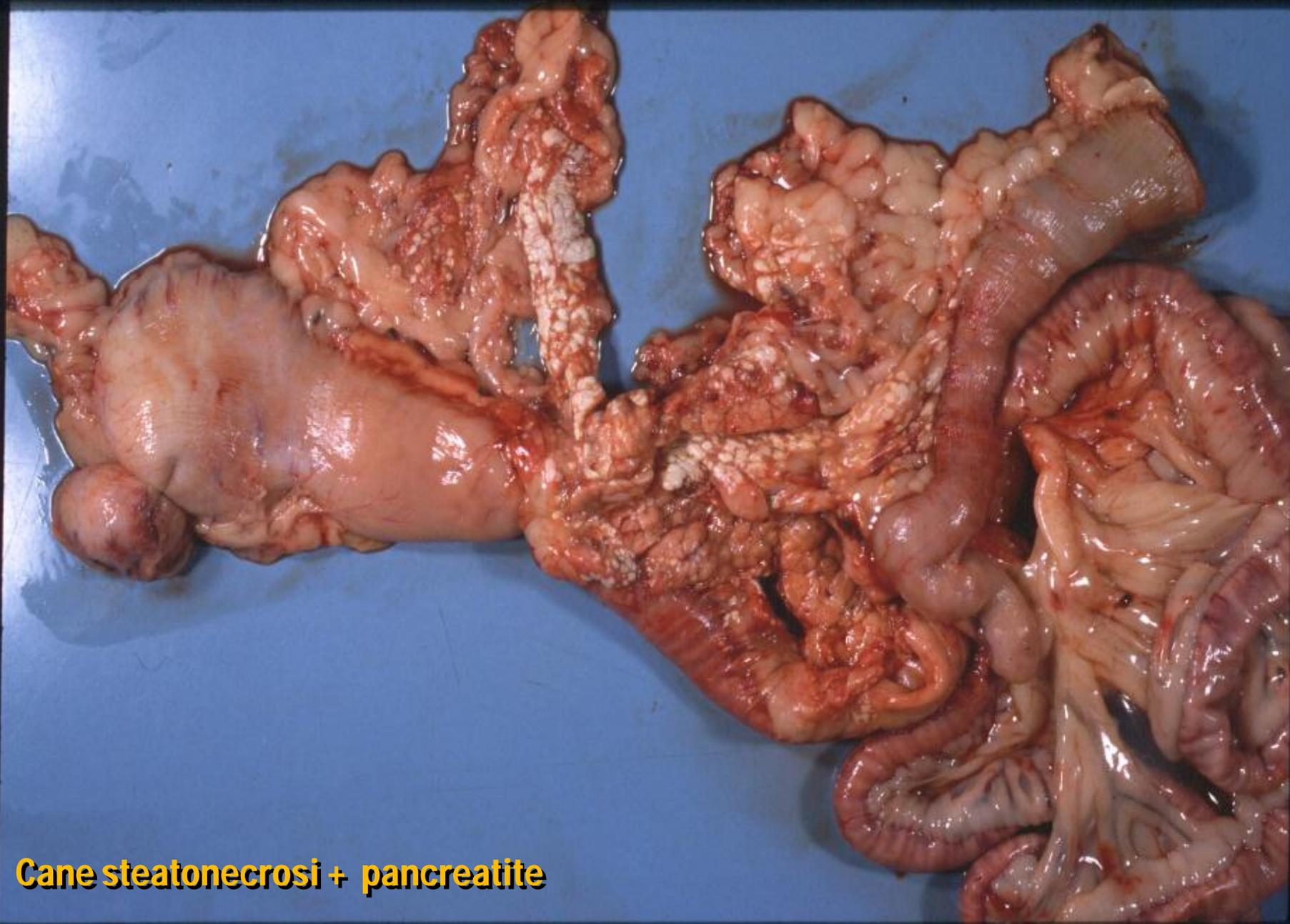

Cane steatonecrosi + pancreatite

Steatonecrosi + pancreatite



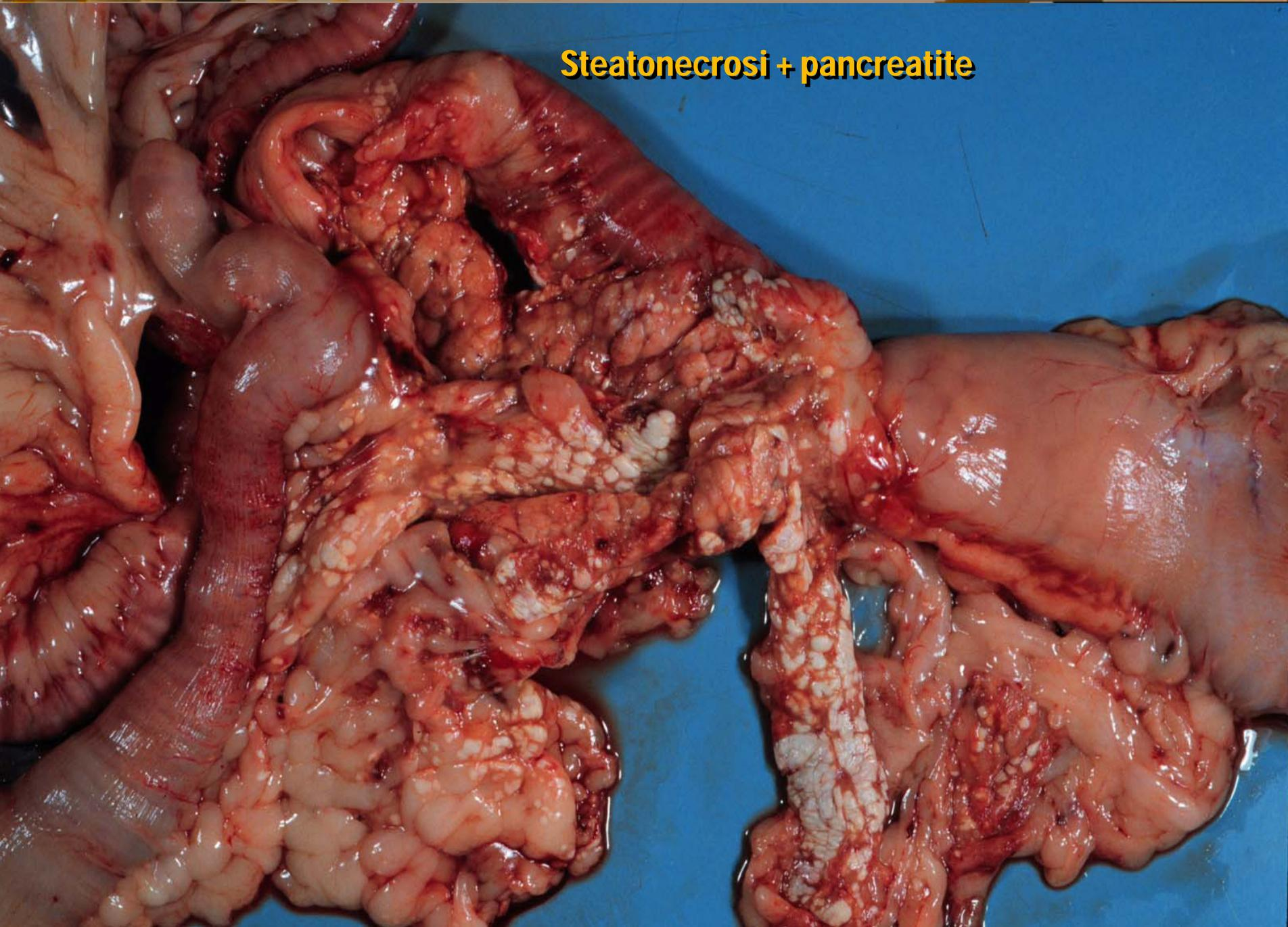

Cane pancreas e duodeno pancreatite acuta



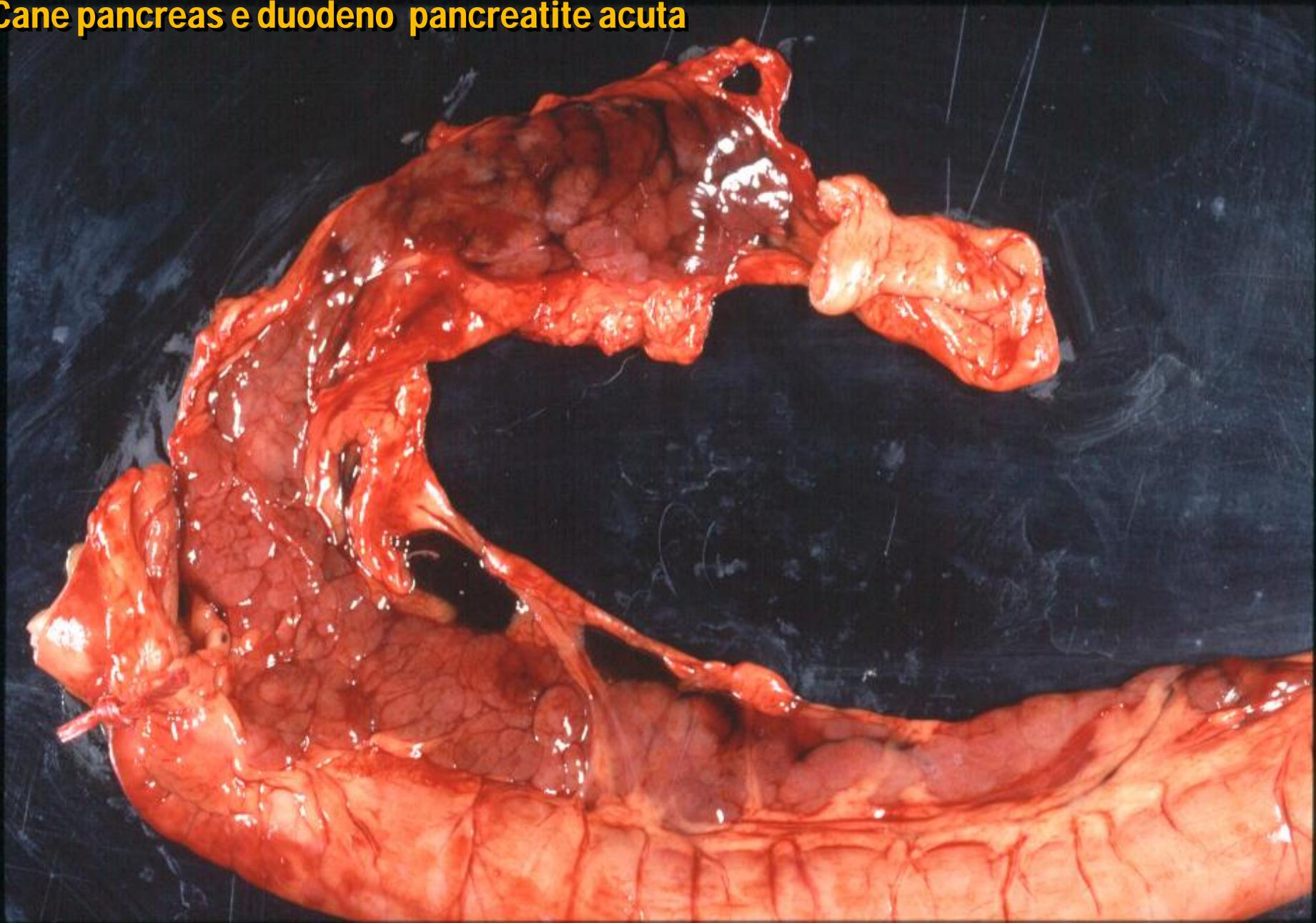

Cane pancreatite acuta



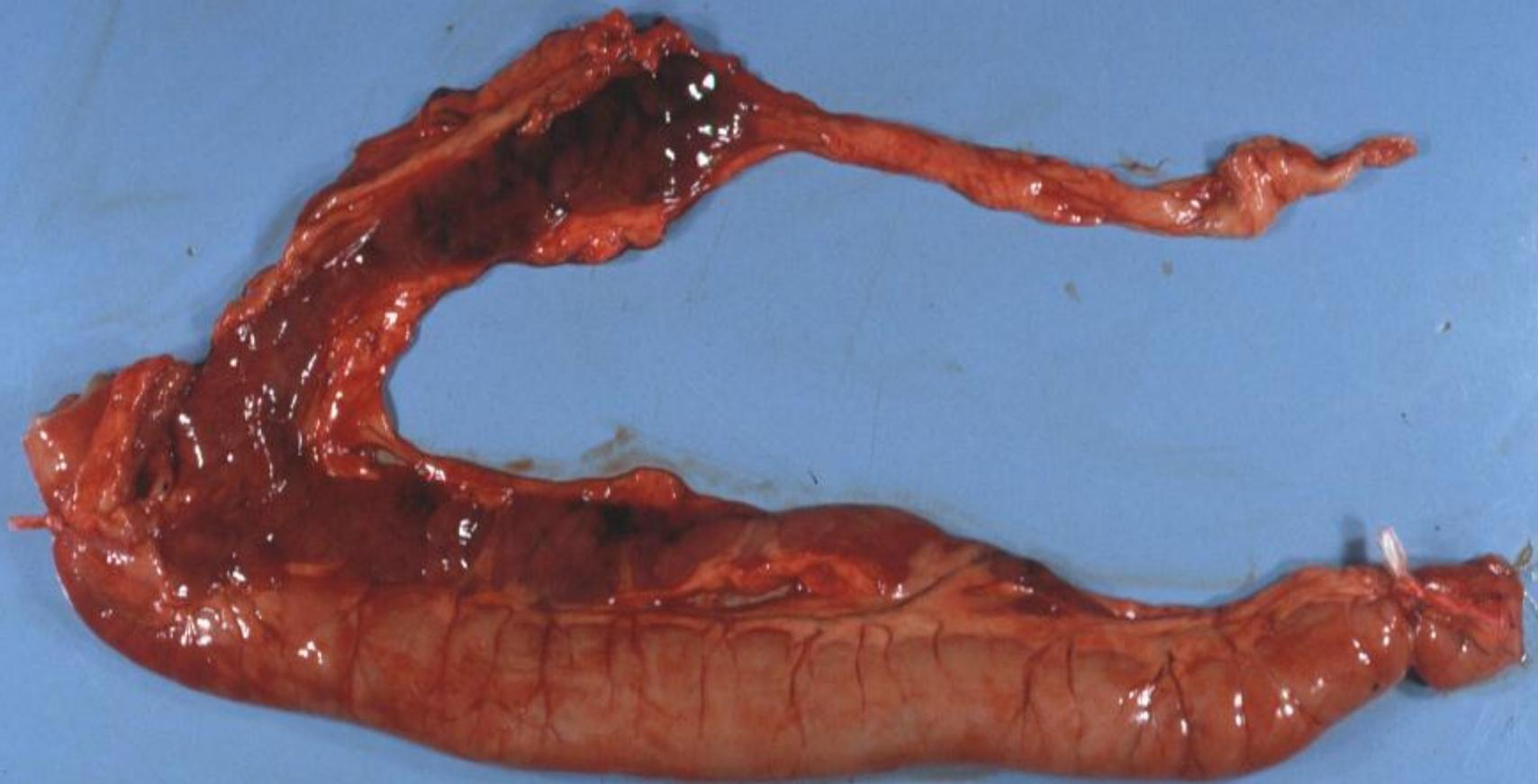

Gatto peritonite fibrinosa



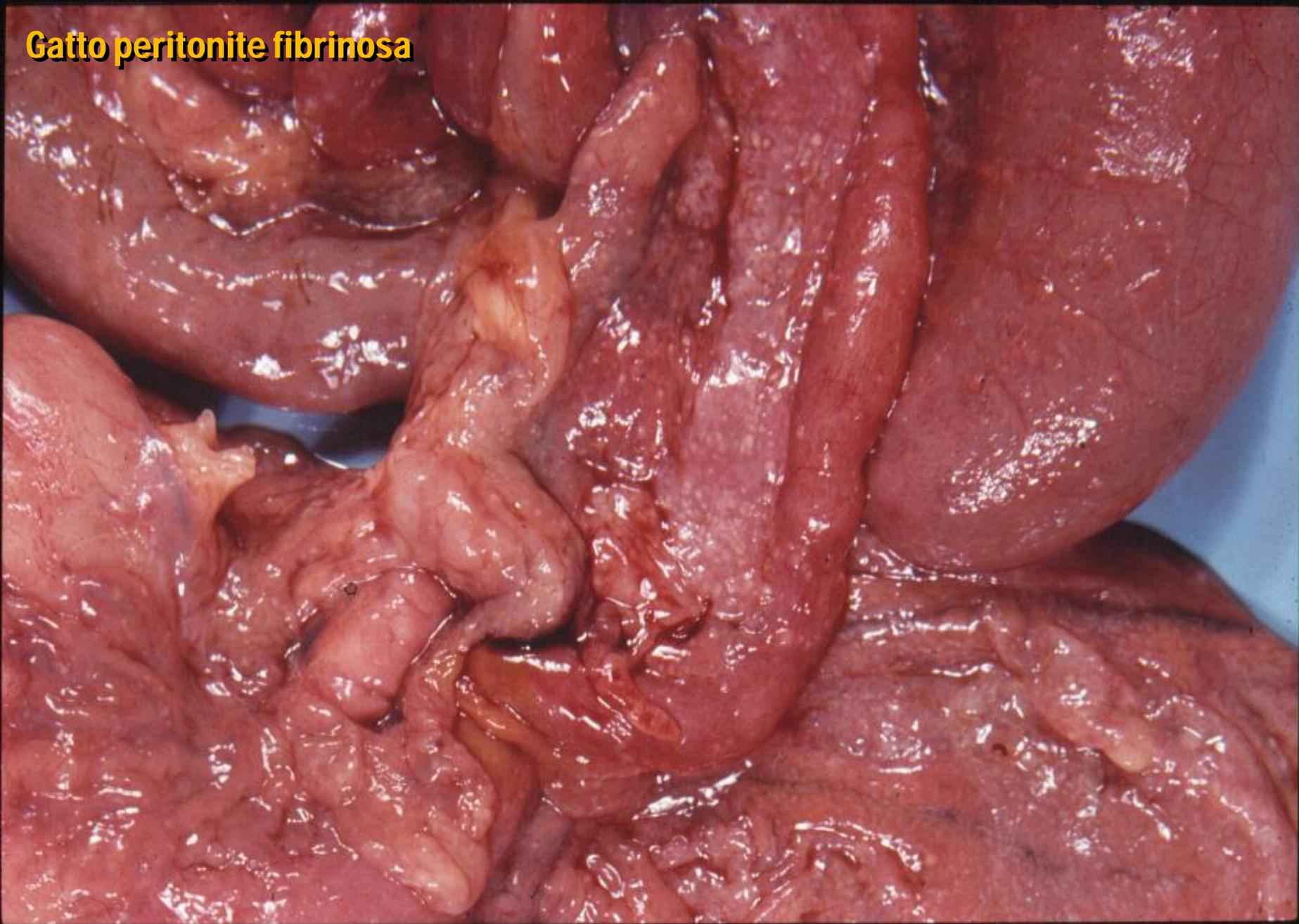

Gatto pancreatite acuta



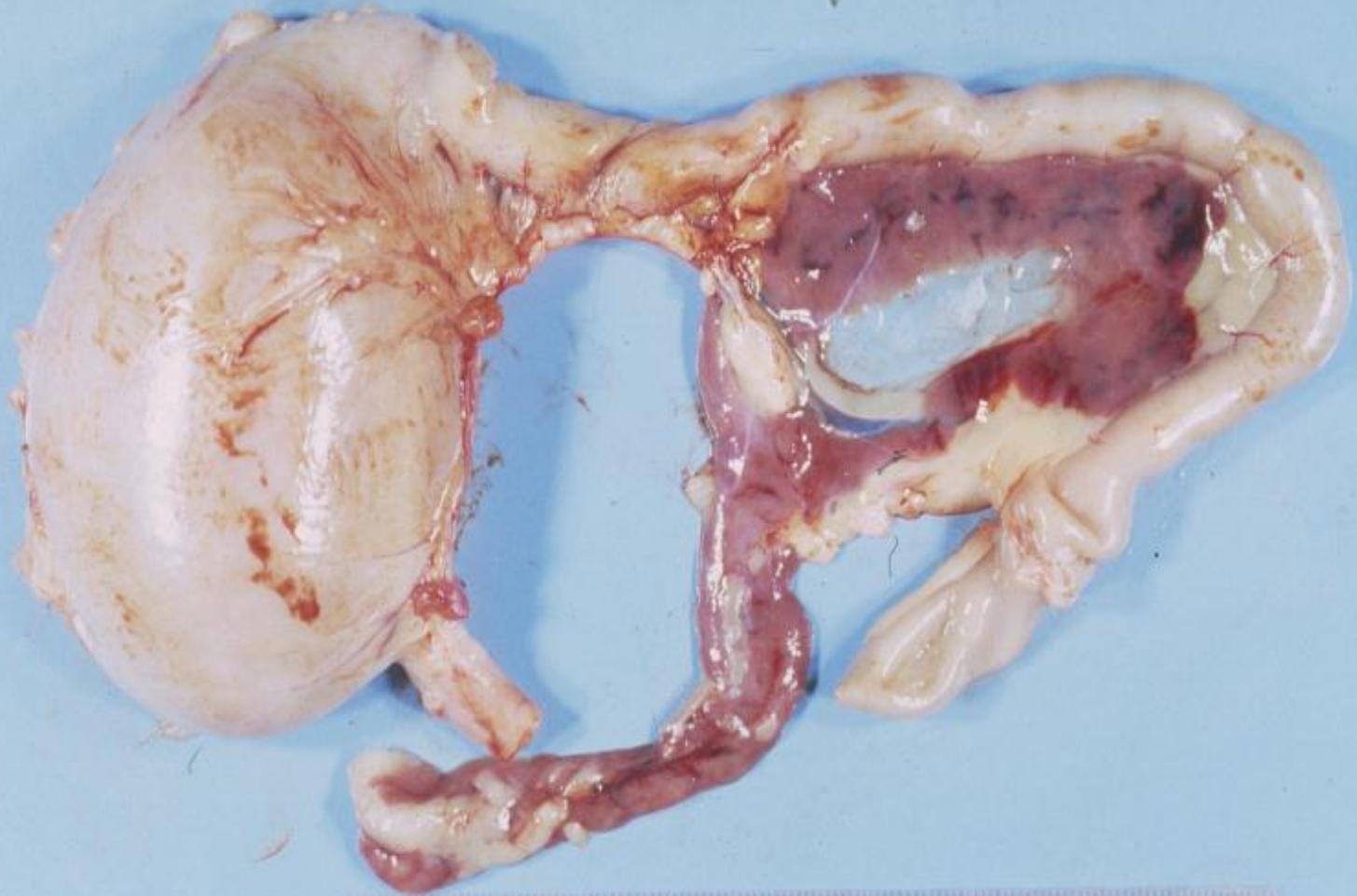

Pancreatite emorragica



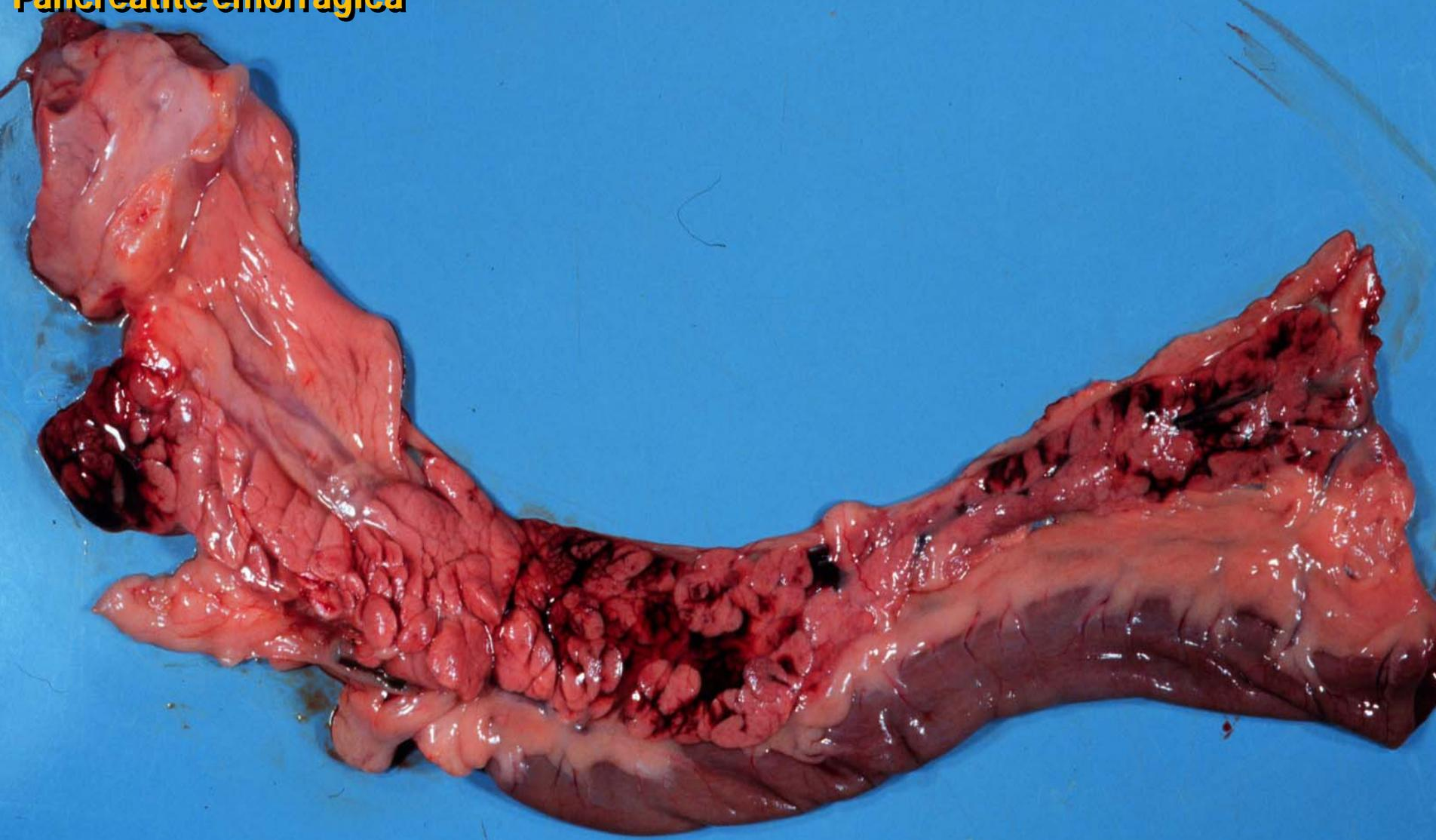

Gatto pancreatite cronica



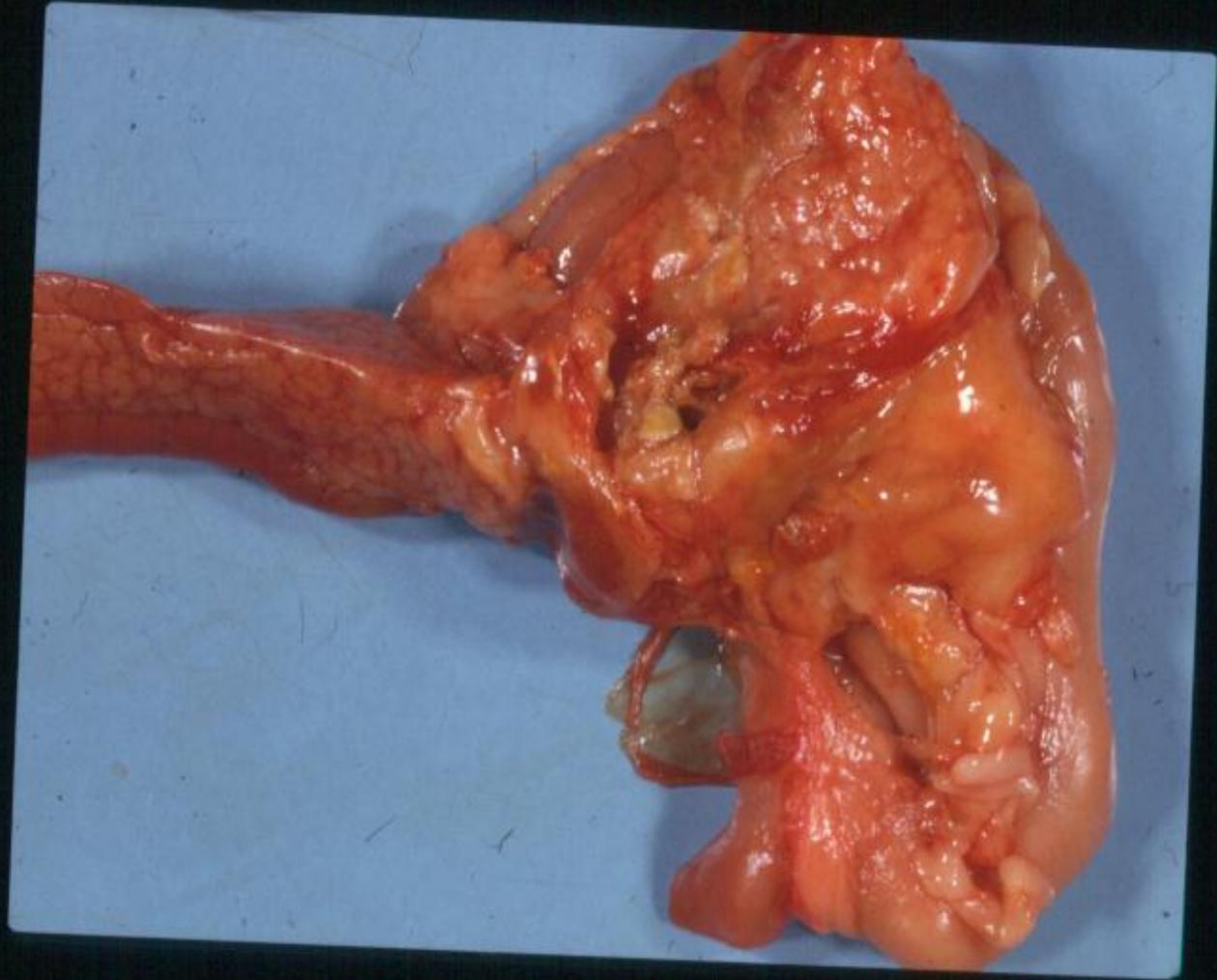

Ispessimento duodeno



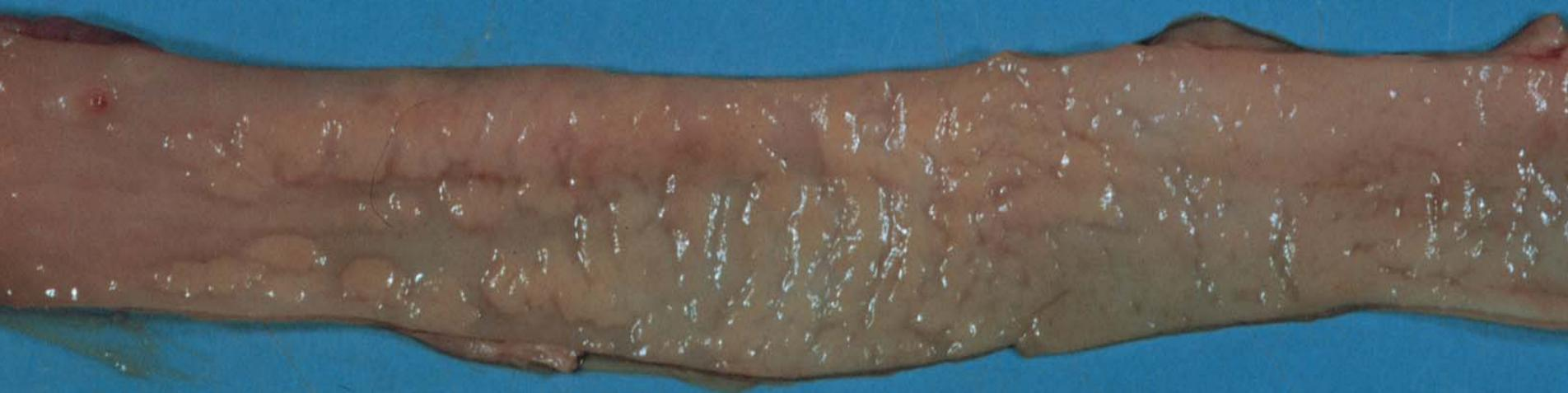

Gatto neoformazione cistica della testa del pancreas



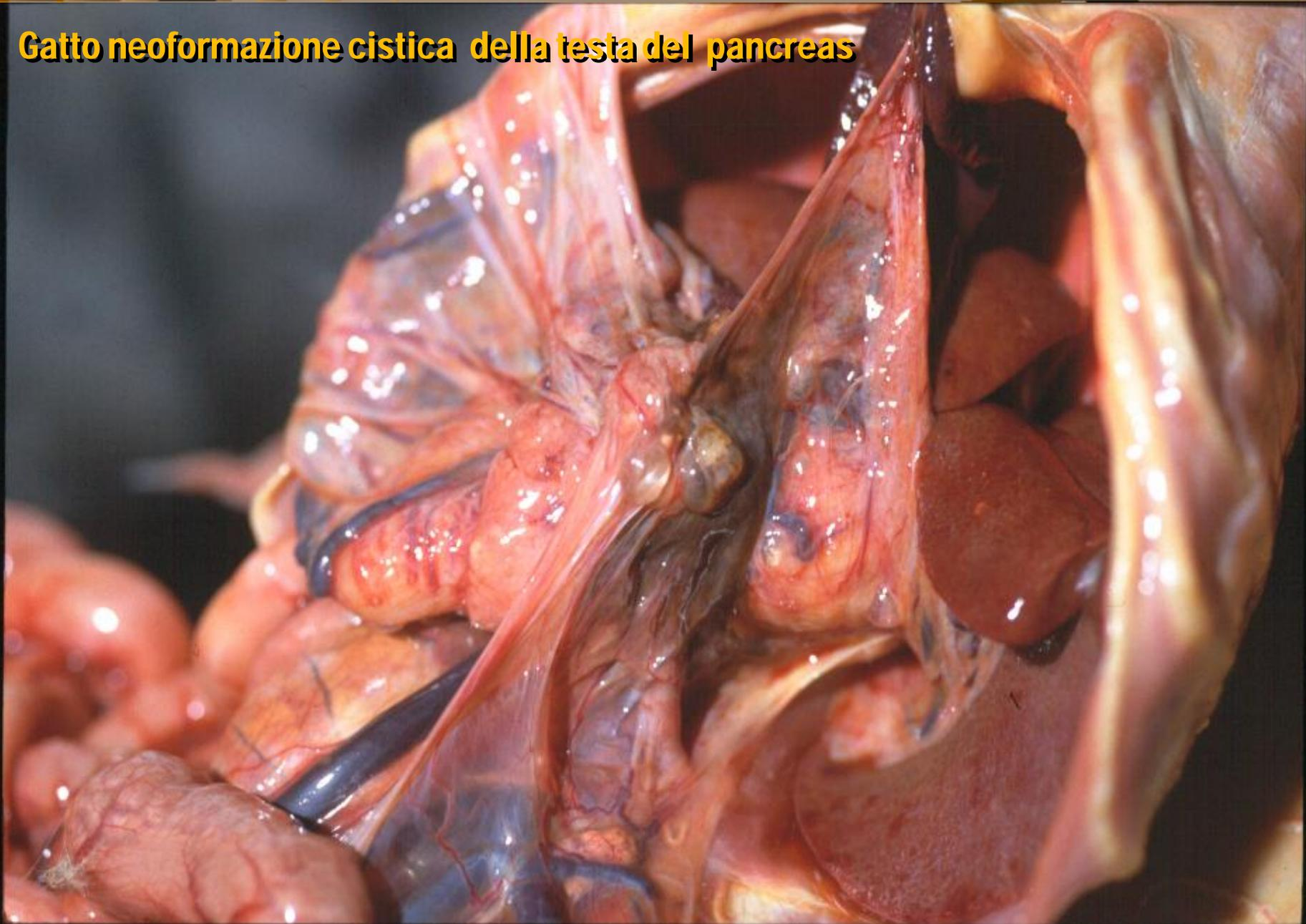

Gatto neoformazione cistica della testa del pancreas



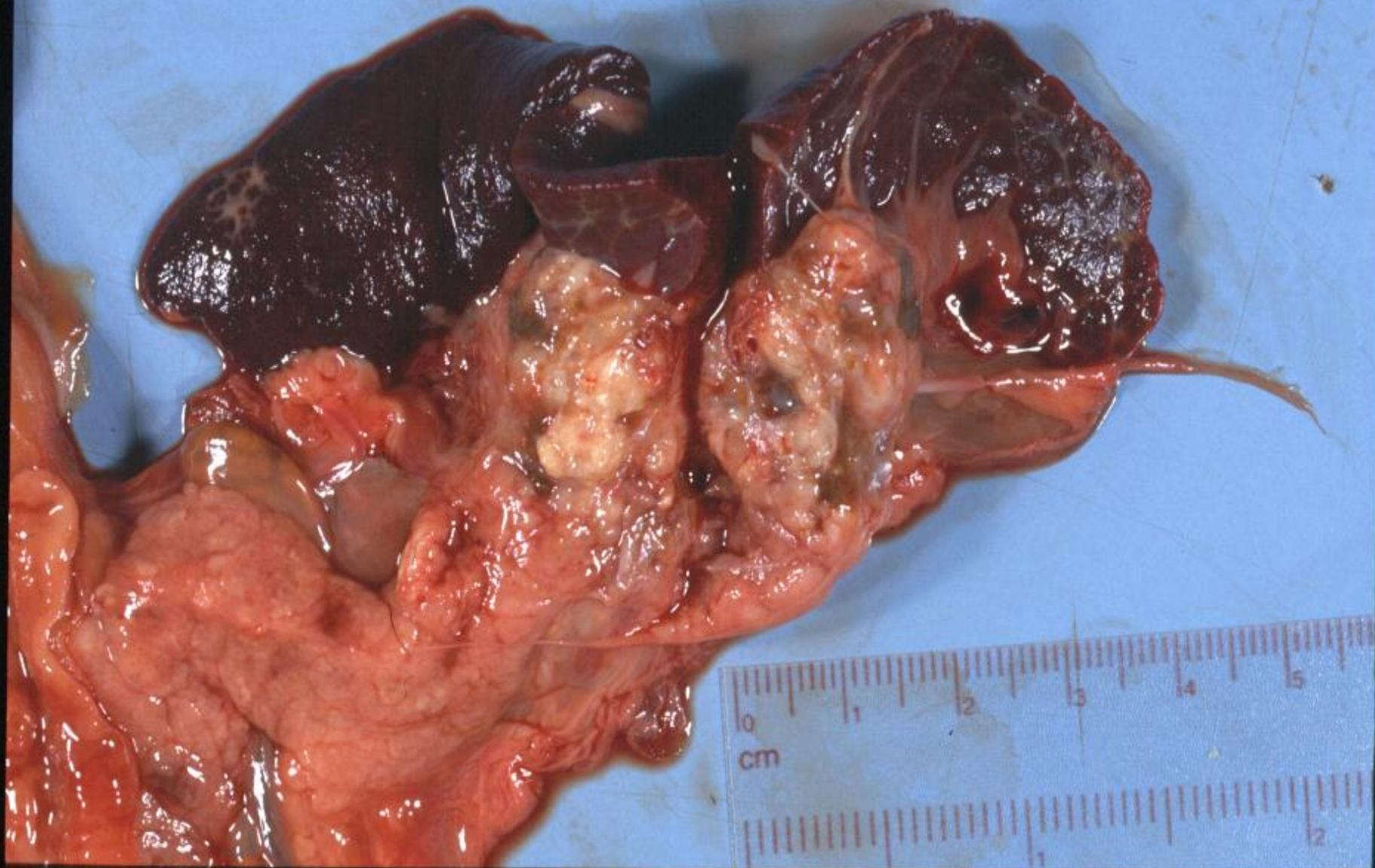

Gatto iperplasia nodulare



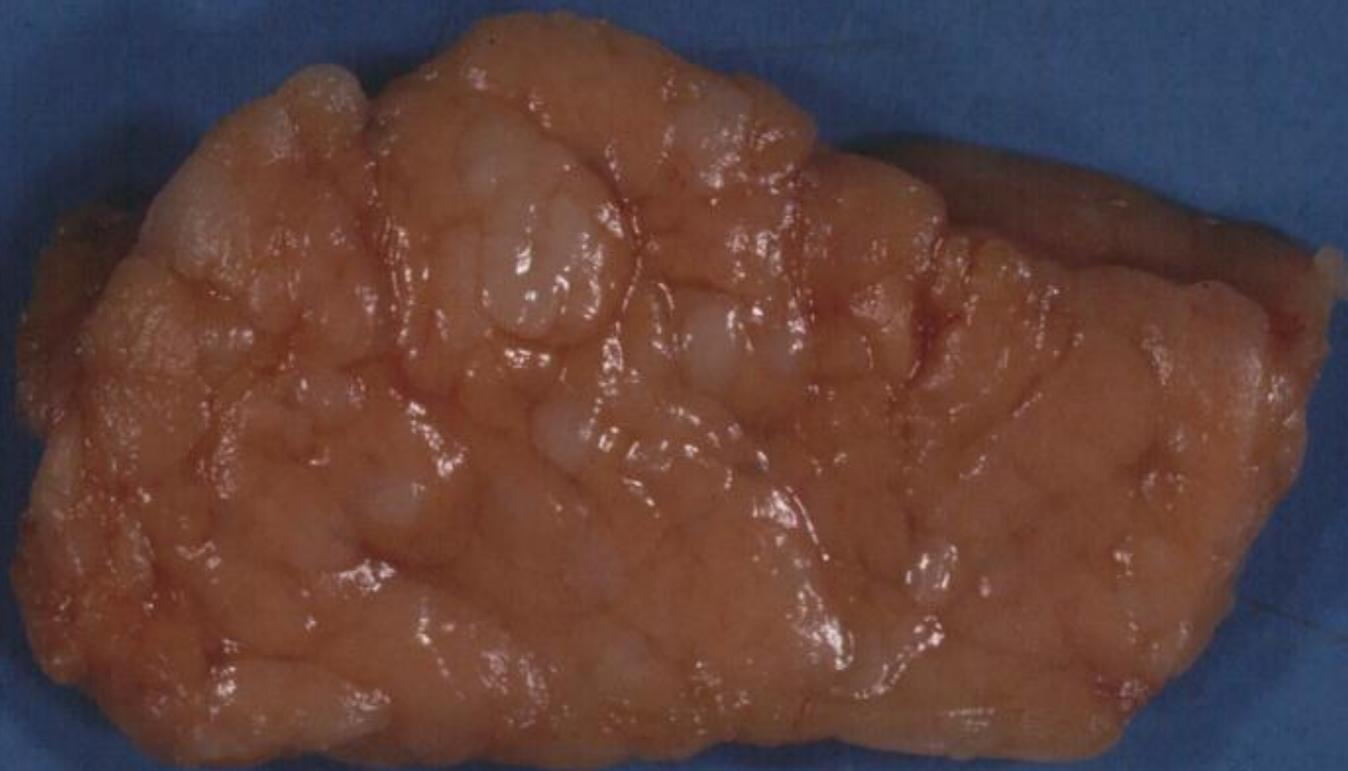

Cane adenocarcinoma



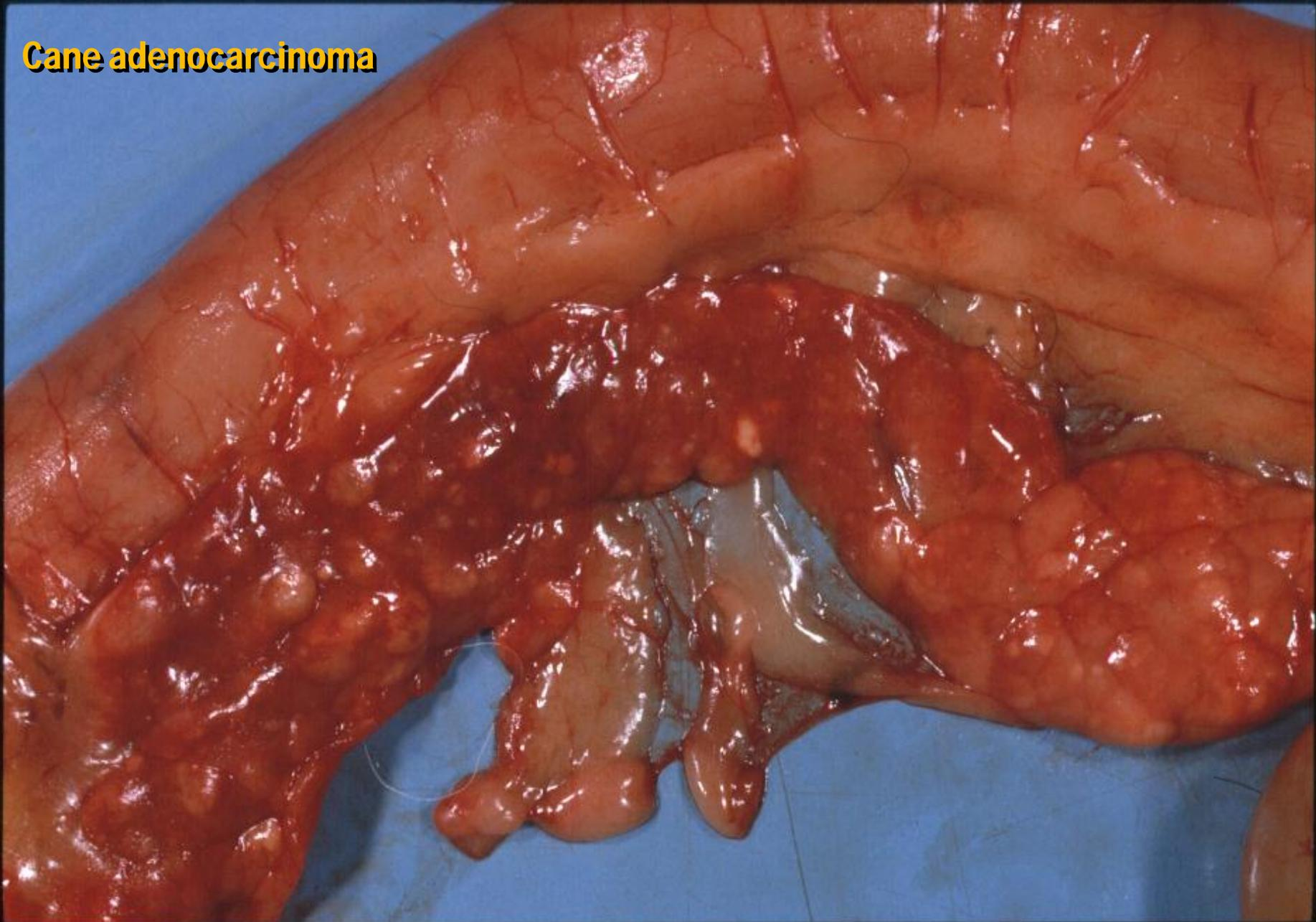

Gatto adenocarcinoma

