

Human and Animal Dirofilariasis: the Emergence of a Zoonotic Mosaic

Fernando Simón,^a Mar Siles-Lucas,^b Rodrigo Morchón,^a Javier González-Miguel,^a Isabel Mellado,^a Elena Carretón,^c and Jose Alberto Montoya-Alonso^c

Laboratory of Parasitology, Faculty of Pharmacy and IBSAL, University of Salamanca, Salamanca, Spain^a; Laboratory of Parasitology, IRNASA (CSIC), Salamanca, Spain^b; and Internal Medicine, Faculty of Veterinary Medicine, University of Las Palmas de Gran Canaria, Las Palmas, Spain^c

INTRODUCTION	507
ESSENTIAL FEATURES OF THE BIOLOGY OF <i>DIROFILARIA</i> SPECIES	508
Life Cycle	508
Development in the definitive host	508
Development in mosquito vectors	509
Role of <i>Wolbachia</i> Symbiotic Bacteria in Development and Biology of <i>Dirofilaria</i> Species	509
Classical and Proteomic Approaches to the Study of Proteins in <i>Dirofilaria</i> spp.	510
Energy Generation and Molting in <i>Dirofilaria</i> Species	510
Nutrient uptake and energy metabolism	510
Molting	512
PREVALENCE AND DISTRIBUTION DYNAMICS	513
Canine Dirofilariasis	513
The Americas	513
Europe	514
Africa	514
Asia and Australia	514
Feline Dirofilariasis	514
Dirofilariasis in Wild Carnivores	515
Dirofilariasis in Human Hosts	515
<i>Dirofilaria</i> spp. in Vector Species	517
Relevant Research Approaches to Climatic Change and Other Factors That Influence Transmission and Distribution Dynamics of <i>Dirofilaria</i> spp	517
Novel tools for the study and prediction of changes in the distribution of dirofilariasis	518
CLINICAL FEATURES OF HUMAN AND ANIMAL DIROFILARIASIS	519
Heartworm Disease in Dogs, Cats, and Ferrets	519
Dogs	519
Cats	521
Ferrets	521
Subcutaneous and Ocular Dirofilariasis in Animal Reservoirs	522
Human Dirofilariasis	522
Pulmonary dirofilariasis	522
Subcutaneous/ocular dirofilariasis	523
Questionable paradigms related to human dirofilariasis	523
Diagnosis	524
Laboratory diagnosis	524
Clinical diagnosis	526
Treatment and Prevention	527
<i>Wolbachia</i> as a Therapeutic Target	528
THE HOST-PARASITE RELATIONSHIP IN DIROFILARIASIS	529
Immune Response: Basic Facts	529
Both the Presence of Microfilariae and the Clinical Status of <i>Dirofilaria</i> -Infected Hosts Influence the Intensity of the Antibody Response	529
Immunopathogenic Mechanisms in Dirofilariasis	530
Pathogenic Mechanisms Unrelated to the Immune Response	531
Parasite Survival Mechanisms	532
CONCLUSIONS AND FUTURE TRENDS	533
ACKNOWLEDGMENTS	534
REFERENCES	534

INTRODUCTION

A Lombard noble named Francesco Birago made the first known reference to canine filariae in the 17th century by describing the presence of adult *Dirofilaria immitis* worms inside the hearts of his hunting dogs, although he erroneously identified them as larvae of another parasitic worm, possibly *Dyoctophyma renale* (49). Currently, dirofilariasis is understood as a group of parasitoses caused by species of the genus *Dirofilaria* transmitted by vectors. Among all *Dirofilaria* species, the most relevant are *D.*

immitis and *D. (Noctiella) repens* due to their severe pathological effects and their high prevalence and incidence. *D. immitis* pro-

Address correspondence to Fernando Simón, fersimon@usal.es.

Supplemental material for this article may be found at <http://cmr.asm.org/>.

Copyright © 2012, American Society for Microbiology. All Rights Reserved.

doi:10.1128/CMR.00012-12

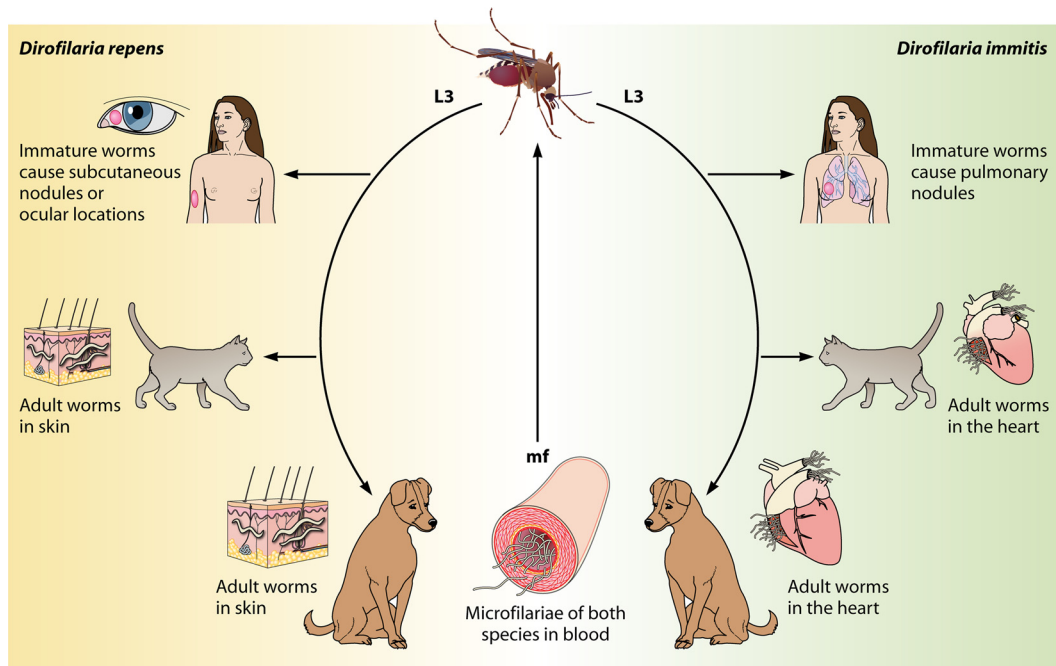

FIG 1 Biological life cycles of *D. immitis* and *D. repens*. mf, microfilaremia.

duces both canine and feline cardiopulmonary dirofilariasis, whereas *D. repens* causes both canine and feline subcutaneous dirofilariasis. In addition, *D. immitis* and *D. repens* are responsible for human pulmonary and subcutaneous/ocular dirofilariasis, respectively, throughout the world (324, 391). Therefore, these infections represent a zoonotic mosaic, which in practice includes two main filarial species that have adapted to canine, feline, and human hosts to various degrees. In each of these hosts, *D. immitis* and *D. repens* exhibit specific developmental patterns, each with distinct biological and clinical implications. At the same time, both *D. immitis* and *D. repens* are themselves hosts to symbiotic bacteria of the genus *Wolbachia*, the study of which has resulted in a profound shift in the understanding of filarial biology, the mechanisms of the pathologies that they produce in their hosts, and issues related to the treatment of this parasitosis. Additionally, the involvement of vectors in the parasite life cycle makes dirofilariasis transmission and distribution susceptible to global climate change, and rates have undergone rapid and significant changes in defined geographic regions in recent years. Despite advances in our knowledge of *D. immitis* and *D. repens* and the pathologies that they inflict on different hosts, dirofilariasis remains a priority subject of study in veterinary medicine nearly 400 years after its discovery. Therefore, there is greater interest in and attention to the increasing incidence and severity of human dirofilariasis cases. In consideration of all of these issues, we review human and animal dirofilariasis here, including the basic morphology, biology, protein composition, and metabolism of *Dirofilaria* species; the climate and human behavioral factors that influence distribution dynamics; disease pathology; the host-parasite relationship; the mechanisms involved in parasite survival; the immune response and pathogenesis; and the clinical management of human and animal infections.

ESSENTIAL FEATURES OF THE BIOLOGY OF DIROFILARIA SPECIES

Life Cycle

The life cycle of *Dirofilaria* species comprises a definitive vertebrate host and a vector (Fig. 1). Both *D. immitis* and *D. repens* demonstrate poor vertebrate host specificity given that they can infect numerous mammalian species (34). Among mammalian hosts, they are best adapted to domesticated and wild dogs, which function as reservoirs. Humans and cats are less suitable hosts (261), in which parasite development is dramatically modified compared with the patterns in dogs. The vectors are females of various mosquito species of the *Culicidae* family (75).

Development in the definitive host. During a blood meal, mosquitoes deposit a hemolymph on the wound, which carries infectious “larvae 3” (L3) stage larvae that penetrate the host’s skin on their own (435). The molt from L3 to L4 occurs soon after *D. immitis* infection, between 3 and 12 days postinfection (d.p.i.), and the subsequent molt, which produces preadult worms, takes place between 50 and 70 d.p.i. The first preadult worms arrive in the pulmonary artery and right ventricle of canine hearts at between 70 and 85 d.p.i. and reach sexual maturity at 120 d.p.i. Adult *D. immitis* worms have a filiform appearance, with females measuring 250 to 300 μm in length and 1 to 1.3 mm in diameter and males measuring 120 to 200 μm in length and 0.7 to 0.9 mm in diameter (252) (Fig. 2). Females start producing the first larval stage (microfilariae) between 6 and 9 months postinfection (m.p.i.) (261). Microfilariae that live in the bloodstream are 290 to 330 μm in length and 5 to 7 μm in diameter, with a straight tail and a spindle-shaped cephalic extremity. Adults can live over 7 years, and microfilariae live as long as 2 years (435). Some infected dogs do not harbor microfilariae in the blood, resulting in occult or amicrofilaremic infections, possibly due to factors such as the

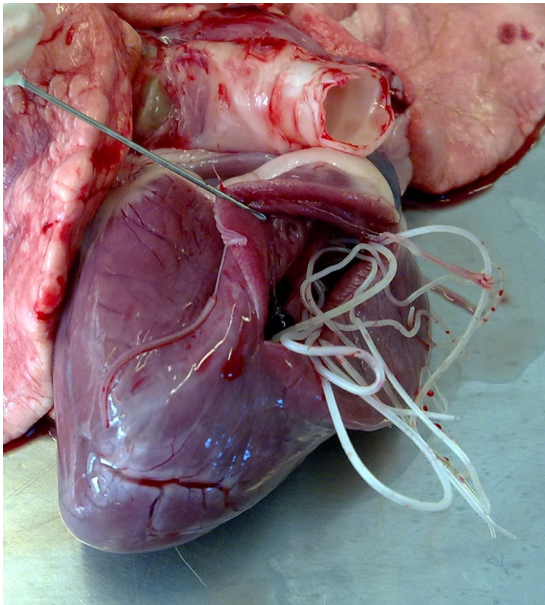

FIG 2 Male and female adult worms of *D. immitis* in the heart of a dog.

aging of female worms, single-gender worm infections, and/or host immune responses (388). In cats, the maturation of adult *D. immitis* worms extends up to 8 m.p.i.; these worms are shorter than those found in dogs, with a shorter life expectancy (approximately 2 years maximum), and they generally do not produce microfilariae. When microfilaremia does occur in this host, it is transient and of a low intensity (252, 261).

Adult *D. repens* worms generally take residence in the subcutaneous tissues of definitive hosts, although they can also be found in the abdominal cavity and within connective muscular fasciae (148), where they achieve sexual maturity at 6 to 9 m.p.i. (252). *D. repens* worms are smaller than *D. immitis* worms: females are 100 to 170 mm in length and 4.6 to 6.3 mm in diameter, and males are 50 to 70 mm in length and 3.7 to 4.5 mm in diameter (252). Like those of *D. immitis*, *D. repens* microfilariae reside in the bloodstream, measuring between 350 and 385 μm in length and 7 to 8 μm in diameter, with a curved tail and rounded cephalic extremity (435). The finding that cats harbor *D. repens* microfilariae in their blood suggests that feline hosts may serve as reservoirs for this species (419).

Humans are not suitable hosts for *Dirofilaria* species, as demonstrated by their deviation from the developmental patterns described above. Immature *D. immitis* worms can reach a branch of the human pulmonary artery, triggering an inflammatory response that destroys the worms, occasionally resulting in pulmonary nodules (391). *D. repens* worms cause subcutaneous nodules and can reach the ocular region in human patients (321). Both species can infect anatomical regions other than those described above but only incidentally (328, 423).

Development in mosquito vectors. *D. immitis* and *D. repens* microfilariae are ingested by mosquitoes during a blood meal on an infected host. Within approximately 24 h, the ingested microfilariae reach the Malpighian tubules from the digestive tract, where they molt to the L2 larval form within approximately 8 to 10 d.p.i. and from L2 to L3 approximately 3 days afterwards. The environmental temperature is the key factor that determines the

length of the L3 developmental period in mosquitoes. The infective L3 larvae migrate to the mouthparts of the vector, where they reside until the next blood meal. L3 larvae are approximately 1 mm in length and grow to 1.5 mm in the subcutaneous tissues of definitive hosts upon inoculation (252). The invasion of Malpighian tubules and migration to the mouthparts of the parasite are critical for mosquito survival. The vectors limit the number of larvae that can progress to L3 via antigenic recognition and humoral and cellular defense mechanisms (83). An antimicrobial polypeptide, defensin, has been identified in mosquito hemolymph inoculated with *D. immitis* L3 larvae. In addition, *D. immitis* vectors exhibit the capacity for the melanization and encapsulation of L3 larvae. Melanin is a pigment produced in hemocytes via the conversion of tyrosine to dopamine through hydroxylation by a phenoloxidase (181). Tyrosine, the limiting factor for the entire process, can be obtained exogenously or can be derived from phenylalanine by phenylalanine hydroxylase (PAH), which is an enzyme that is required for a complete melanization reaction in vectors (185). Melanization concludes with the formation of a membrane-like structure on the external zone of the cellular capsule (83). The melanization efficiency varies across species and among members of the same species due to differences in phenoloxidase activity, which is more robust during the initial 14 days of the life of the mosquito (91, 232). Other mechanisms and structures contribute to the destruction of larvae, such as the buccopharyngeal armature (cibarial armature), which can damage microfilariae during a blood meal; the secretion of molecules that lyse the epicuticle of worms; and blood coagulation, which traps microfilariae in the digestive tract of mosquitoes, thereby impeding their passage to the Malpighian tubules (74). Mosquitoes' susceptibility and resistance to infection are genetically determined and controlled by a gender-linked recessive allele, with separate genes coding for susceptibility and resistance to *D. immitis* and *D. repens* (74). Genetic differences that influence transmission may also exist within a single species: a study performed in a western region of Spain where *D. immitis* is endemic found *D. immitis* larvae only in the H1 haplotype of *Culex pipiens* but not in haplotypes H2 and H3 (286).

Role of *Wolbachia* Symbiotic Bacteria in Development and Biology of *Dirofilaria* Species

The first intracellular bacterium-like bodies in filariae were found in *D. immitis* (174). Later research demonstrated the bacterial nature of these bodies (266) and their presence in other species of filariae, such as *Onchocerca volvulus* (210). Two decades later, studies using electron microscopy and molecular techniques demonstrated that these bacteria belong to the order *Rickettsiales* (alpha-2-proteobacteria) and the genus *Wolbachia* (399). These bacteria have been also found in other organisms, including hexapods, crustaceans, and chelicerates. *Wolbachia* bacteria are intracellular, are observed in isolation or in clusters (81, 133), and seem to have developed a symbiotic relationship with these and other organisms, including filariae of the family Onchocercidae, of which *D. immitis* and *D. repens* are members (134). Studies of the antibiotic treatment of filaria-infected hosts and genome sequencing of *Wolbachia* have provided information about the nature of the interactions between bacteria and filariae and the molecules involved (140, 454). Those studies suggested that *Wolbachia* bacteria are involved in molting and embryogenesis of filariae (28), whereas filariae contribute amino acids for bacterial

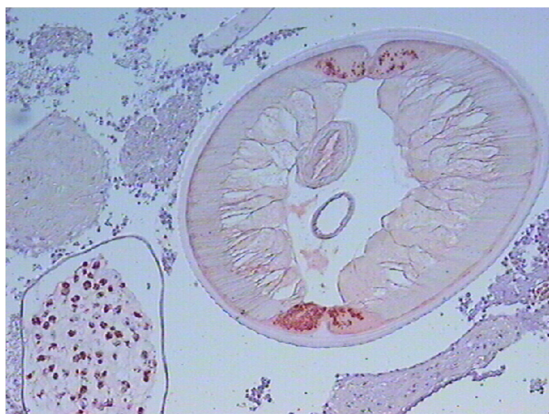

FIG 3 Immunohistochemical positive reaction (red) against the *Wolbachia* surface protein (WSP) reveals the presence of symbiont bacteria in the hypodermal cords of a *D. repens* adult worm. (Courtesy of L. H. Kramer, University of Parma, Parma, Italy.)

growth (140). *Wolbachia* are transmitted maternally, are found in all individuals at all filarial developmental stages, and are particularly abundant in larvae that develop in vertebrate hosts (L3 and L4), in the hypodermal cords of adults of both genders (Fig. 3), and in the genital organs of females. These findings suggest that symbiotic bacteria are essential for larval development in vertebrate hosts and for the long-term survival of adult worms (263). *Wolbachia* was recently found in new species of filariae from the family Onchocercidae in various organs, such as somatic gonads (epithelial layer) and the intestinal wall, suggesting that the bacterium-filaria relationship is far more complex and diverse than previously estimated (135).

Classical and Proteomic Approaches to the Study of Proteins in *Dirofilaria* spp.

Databases of protein sequences from the National Center for Biotechnology Information (NCBI) contain approximately 136 records for *D. immitis*, a very limited amount of genetic information compared with those for other nematodes (for example, 23,329 records for *Brugia malayi*). Several studies in the 1980s and 1990s identified single molecules in the different developmental stages of *D. immitis* and some of their characteristics. In adult worms, a significant proportion of the molecules identified were acidic polypeptides that ranged in size from 82 kDa to >200 kDa and were susceptible to various collagenases (381). Later, the antigenic repertoires of L2 and L3 larvae were found to be similar to but different from that of L4 larvae (382). Among the differences, a 35-kDa polypeptide was identified and characterized as an immunodominant surface antigen that is present in L3 larvae but not in larvae at subsequent developmental stages (340). A nonimmunogenic 6- to 10-kDa glycolipid was also identified (381). Both the 35-kDa and 6-kDa molecules are shed from the surface of L3 larvae during the early days of development *in vivo* and *in vitro*, and the released material is not replenished (184).

Later, several other proteins from *D. immitis* were identified, cloned, and characterized, among which the heat shock protein p27 is noteworthy due to its potential role in the host-parasite relationship. p27, to which repair functions during development have been attributed, is localized to the hypodermis of L3 and L4 larvae and adults (236). Additionally, various enzymes with redox

potential have been described, including peroxiredoxins in somatic extracts and excretory-secretory (E/S) products from adults and microfilariae (88, 463) and glutathione peroxidase in adult worms and L4 larvae (428), which is a precursor of a neutrophil chemotactic factor (320). Two nuclear receptors, Di-nh-7 and Di-RXR-1, the latter being related to cell proliferation, differentiation, and apoptosis (99, 385), have also been reported. A chitin synthase (175) and an ivermectin-sensitive glutamate-gated chloride channel subunit (458) have also been characterized.

In addition to those single-molecule identification approaches, proteomics were later applied to the study of dirofilarial proteins. Together with mass spectrometry, proteomics allowed the simultaneous identification of numerous proteins, comprising 39 proteins from *D. immitis* and 15 from *D. repens*, many of which were represented by several isoforms (157, 158, 313). These proteins belong primarily to four functional groups, including metabolic enzymes, enzymes with redox or detoxification potential, and molecules involved in motility and the stress response (Table 1). The most represented enzymes are those involved in energy metabolism, eight of which participate in anaerobic glycolysis in *D. immitis*, among them enolase, glyceraldehyde-3-phosphate dehydrogenase (GAPDH), and lactate dehydrogenase. Five proteins with redox potential and four with roles in stress responses, including various heat shock proteins, were also identified. Many of these molecules have antioxidant and detoxification properties and have been linked to the parasites' capacity to neutralize reactive oxygen species released by macrophages and neutrophils (158). Many of the proteins within these groups have also been found in *D. repens* albeit in a lower number than in *D. immitis* (Table 1). Antigenic extracts of *D. immitis* contain an abundance of glycosylated molecules, although glycosylated residues are not exposed on the surface of intact worms. Glycosylated residues contain primarily mannose, glucose, fucose, *N*-acetylglucosamine, and *N*-acetylgalactosamine. *N*-Acetylgalactosamine has been found in an unusual terminal via a β -linkage to the sequence GalNacGlcNacMan-R, which is a structure similar to *N*-union glycoproteins in mammals albeit with significant differences, such as the lack of both sialic acid and galactose (195, 196, 272).

Energy Generation and Molting in *Dirofilaria* Species

Nutrient uptake and energy metabolism. Although the molecules involved in *Dirofilaria* energy metabolism could provide excellent targets for future therapeutic or control measures, few studies have been conducted on this topic. Recently, studies of the relationship between filariae and *Wolbachia* and some proteomic analyses of worms have begun to yield valuable information about the molecules involved in the various metabolic processes that are key to the survival and development of *D. immitis* and *D. repens*.

The routes for nutrient acquisition are different in the several developmental stages of *Dirofilaria* spp. Adult *D. immitis* worms have a functional digestive tract, whereas microfilariae do not, and the digestive tract of L3 larvae is nonfunctional in vectors but becomes functional in the vertebrate host (33, 70). In adult worms, nutrient uptake is performed in the digestive tract, in which erythrocytes have been found (33), and the cuticle *in vivo*, whereas the transcuticular route is the main means for the uptake of low-molecular-weight molecules *in vitro* (207) (Fig. 4). Transcuticular uptake is a selective process, as demonstrated by the finding that worms acquire D-glucose and some precursors of nucleic acids but not L-glucose, sucrose, or thymidine via this route.

TABLE 1 Proteins of *D. immitis* and *D. repens* identified by mass spectrometry^a

GenBank accession no.	Protein	Species	No. of isoforms	Mascot score	Biological process
<i>D. immitis</i> proteins					
CAA34719	Actin	<i>Caenorhabditis elegans</i>	4	202–450	Cell motility
P30162	Actin-1	<i>Onchocerca volvulus</i>	1	321	Cell motility
P30163	Actin-2	<i>Onchocerca volvulus</i>	2	245–367	Cell motility
NP_508842	ACTin family member (act-4)	<i>Caenorhabditis elegans</i>	3	146–180	Cell motility
ID4X_A	Chain A, crystal structure of Mg-ATP actin	<i>Caenorhabditis elegans</i>	1	355	Cell motility
AAF32254	Heat shock protein 70	<i>Wuchereria bancrofti</i>	4	285–679	Stress response
CAA61152	Small heat shock protein	<i>Brugia pahangi</i>	4	86–116	Stress response
AAB08736	Small heat shock protein p27	<i>Dirofilaria immitis</i>	1	203	Stress response
CAA48632	OV25-1 protein	<i>Onchocerca volvulus</i>	5	123–232	Stress response
XP_001896281	Enolase	<i>Brugia malayi</i>	6	115–427	Glycolysis
AAB52600	Fructose-bisphosphate aldolase	<i>Onchocerca volvulus</i>	7	112–248	Glycolysis
XP_001899850	Glyceraldehyde-3-phosphate dehydrogenase	<i>Brugia malayi</i>	4	100–349	Glycolysis
AAV33247	Phosphoglycerate mutase	<i>Onchocerca volvulus</i>	2	152–158	Glycolysis
XP_001891892	Phosphoglycerate kinase	<i>Brugia malayi</i>	3	104–149	Glycolysis
EDP29666	Glucose phosphate isomerase	<i>Brugia malayi</i>	2	128–133	Glycolysis
XP_001897269	Triosephosphate isomerase	<i>Brugia malayi</i>	4	163–448	Glycolysis
XP_001900208	Lactate dehydrogenase	<i>Brugia malayi</i>	1	113	Anaerobic glycolysis
XP_001900957	Fumarase	<i>Brugia malayi</i>	3	91–200	Aerobic metabolism
A8NLA3	Hypothetical FAD-dependent oxidoreductase	<i>Brugia malayi</i>	3	123–153	Electron transport
XP_001901495	Nucleoside diphosphate kinase	<i>Brugia malayi</i>	2	136–139	Nucleotide metabolism
XP_001897743	Oxidoreductase, aldo/keto reductase family protein	<i>Brugia malayi</i>	1	130	Redox process
AAC24752	Transglutaminase precursor	<i>Dirofilaria immitis</i>	3	109–115	Redox homeostasis
CAE11787	Protein disulfide isomerase	<i>Brugia malayi</i>	1	234	Redox homeostasis
AAC38831	Thioredoxin peroxidase	<i>Dirofilaria immitis</i>	2	118–124	Redox homeostasis
P52033	Glutathione peroxidase, Di29 precursor	<i>Dirofilaria immitis</i>	1	121	Oxidative stress response
CAA73325	Glutathione transferase	<i>Brugia malayi</i>	1	99	Detoxification
AAC47233	Cyclophilin Ovcyp-2	<i>Onchocerca volvulus</i>	2	118–231	Protein folding
AA799423	Peptidylprolyl isomerase	<i>Taenia solium</i>	1	119	Protein folding
XP_001902628	Bmcp-2	<i>Brugia malayi</i>	1	144	Protein folding
EDP37909	Rab GDP dissociation inhibitor alpha	<i>Brugia malayi</i>	1	596	Protein transport
BAA96354	Phosphatidyl-ethanolamine-binding protein	<i>Dirofilaria immitis</i>	2	129–230	Signal transduction
XP_001899662	OV-16 antigen precursor	<i>Brugia malayi</i>	1	97	Signal transduction
AAZ42332	G protein β subunit	<i>Caenorhabditis remanei</i>	1	134	Signal transduction
AAF37720	Galectin	<i>Dirofilaria immitis</i>	5	132–203	Immune response
XP_001899521	Disorganized muscle protein 1	<i>Brugia malayi</i>	3	358–439	Cell adhesion
Q27384	Pepsin inhibitor Dit33 precursor	<i>Dirofilaria immitis</i>	4	178–379	
XP_001670614	Hypothetical protein CBG05397	<i>Caenorhabditis briggsae</i>	4	85–140	
AAD11968	P22U	<i>Dirofilaria immitis</i>	2	510–582	
BAA02004	Neutrophil chemotactic factor precursor	<i>Dirofilaria immitis</i>	2	124	
<i>D. repens</i> proteins					
ABH11671	Actin	<i>Chara contraria</i>	3	128–145	Cell motility
XP_001898433	Actin 2	<i>Brugia malayi</i>	2	485–541	Cell motility
NP_508842	ACTin family member (act-4)	<i>Caenorhabditis elegans</i>	8	132–274	Cell motility
XP_001898461	Troponin family protein	<i>Brugia malayi</i>	1	101	Cell motility
XP_001895017	Heat shock 70-kDa protein C precursor	<i>Brugia malayi</i>	2	124–138	Stress response
XP_001896281	Enolase	<i>Brugia malayi</i>	5	87–226	Glycolysis
AAB52600	Fructose-bisphosphate aldolase	<i>Onchocerca volvulus</i>	6	101–129	Glycolysis
XP_001899850	Glyceraldehyde-3-phosphate dehydrogenase	<i>Brugia malayi</i>	3	101–125	Glycolysis
XP_001901359	Proteasome subunit alpha type 7-1	<i>Brugia malayi</i>	1	100	Protein catabolism
AAC24752	Transglutaminase precursor	<i>Dirofilaria immitis</i>	3	104–137	Redox homeostasis
AAC47233	Cyclophilin Ovcyp-2	<i>Onchocerca volvulus</i>	1	112	Protein folding
BAA96354	Phosphatidyl-ethanolamine-binding protein	<i>Dirofilaria immitis</i>	1	110	Signal transduction
XP_001898507	Immunoglobulin I-set domain-containing protein	<i>Brugia malayi</i>	1	103	Signal transduction
XP_001900812	Galectin	<i>Brugia malayi</i>	3	98–191	Immune response
XP_001899521	Disorganized muscle protein 1	<i>Brugia malayi</i>	3	124–328	Cell adhesion

^a The Mascot score is the score given as $S = -10 \times \log(P)$, where P is the probability that the observed match would be a random event. Mascot score values above 80 are considered significant ($P < 0.05$). FAD, flavin adenine dinucleotide.

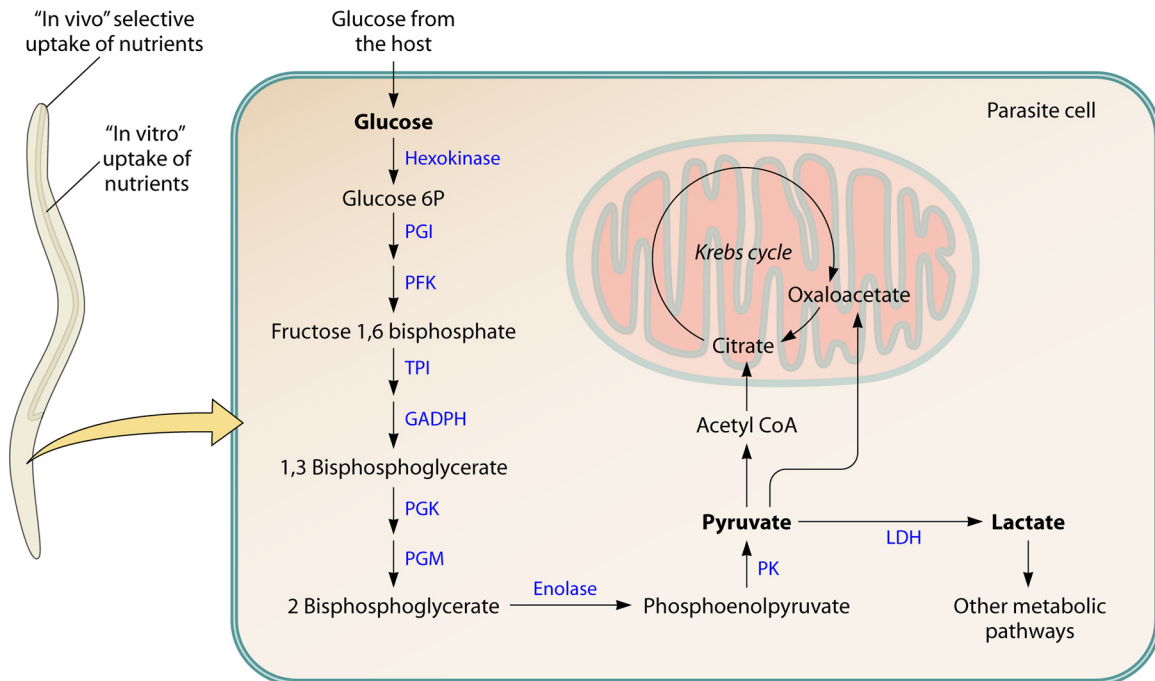

FIG 4 Nutrient uptake and energy metabolism of *D. immitis*. There is a selective uptake of nutrients through both the digestive tract and the cuticle in microfilariae and adult worms. The main route for energy generation is anaerobic glycolysis with lactate as a main end product. Enzymes involved in glycolysis identified in *D. immitis* are indicated. PGI, phosphoglucose isomerase; PFK, phosphofructokinase; TPI, triosephosphate isomerase; GAPDH, glyceraldehyde-3-phosphate dehydrogenase; PGK, phosphoglycerate kinase; PGM, phosphoglycerate mutase; PK, pyruvate kinase; LDH, lactate dehydrogenase; bisP, bisphosphate; CoA, coenzyme A.

In microfilariae, nutrient acquisition is exclusively transcuticular, and only glucose, some amino acids, and RNA precursors are taken up (8, 188). Regarding protein digestion, significant protease activity has been observed in the subcutaneous tissue and, to a lesser extent, in the intestine and other anatomical sites, such as the testes, germ cells, uterine wall, and fertilized eggs of adult worms (249, 456). These findings suggest that protease activity is related not only to nutrition but also to other processes, such as spermatogenesis in males and the production of microfilariae in females (373). In addition, L3 and L4 larvae from *D. immitis* secrete proteases that lyse proteins in subcutaneous tissues, doubling the collagen lysis capacity of L3 larvae during molting, in a process essential for the completion of their life cycle (355).

With respect to energy metabolism, it is known that the majority of the glucose absorbed by *D. immitis* is metabolized via different pathways, and only trace amounts are accumulated as glycogen (188), showing the presence of hexoses, pentoses, and their derivatives in extracts of the parasite (430). Adult *D. immitis* worms are regarded as homolactic fermenters because lactate is the main (or only) product of monosaccharide lysis produced by the worms (Fig. 4), indicating that their metabolism is mainly anaerobic (207). The ratio of pyruvate kinase activity to phosphoenolpyruvate carboxykinase activity is an indicator of the relative importance of anaerobic versus aerobic metabolism (33). This ratio is significantly elevated in adult *D. immitis* worms, confirming the dominantly anaerobic nature of their energy metabolism (64). Many glycolytic enzymes have been found in *D. immitis* (70). The presence of several isoforms of some of those glycolytic enzymes has been demonstrated for both *D. immitis* and *D. repens* (158, 313), which could provide parasites with an increased ability

to thwart any host interference in the energy generation processes required for parasite survival. In contrast, the aerobic metabolism of carbohydrates predominates in microfilariae (188), and oxygen is required for motility although apparently not for survival (207).

The relevance of mitochondrial respiration in *Dirofilaria* and other filariae is not fully known, because although they possess all of the enzymes required for the Krebs cycle, no malate dehydrogenase activity has been detected, and levels of aconitase and isocitrate dehydrogenase activities are low. The low levels of activity or the lack of these enzymes suggests that the Krebs cycle is not essential for the metabolism of adult worms (70).

Molting. With each of the four molts that occur in nematodes, a new cuticle develops, with a characteristic structure and collagen profile (322). Structural changes of the cuticle along the various *D. immitis* developmental stages have been studied. In L3 and L4 larvae, the cuticle has a trilaminar appearance and exhibits a complex structure. Several proteases, such as transglutaminase and cysteine protease, assist in the release of the old cuticle during the L3-to-L4 molt (87, 354), indicating that inhibitors of these enzymes could halt molting and the subsequent development of adult worms within vertebrate hosts. The cuticle of the adult worms shows a cortical envelope divided into an outer layer and an inner layer. The internal layer is similar to a trilaminar cellular membrane, whereas the external layer consists of an amorphous osmophilic layer. In the space between the layers, fibers reminiscent of collagen surround keratin-like material, the arrangement of which confers flexibility to the worms, which is required for their survival. The epicuticle is lined with a thin glycocalyx (1, 48, 233, 234, 265). Nematode molting is regulated by ecdysteroid hormones, which play a similar role in insects (31). A receptor for

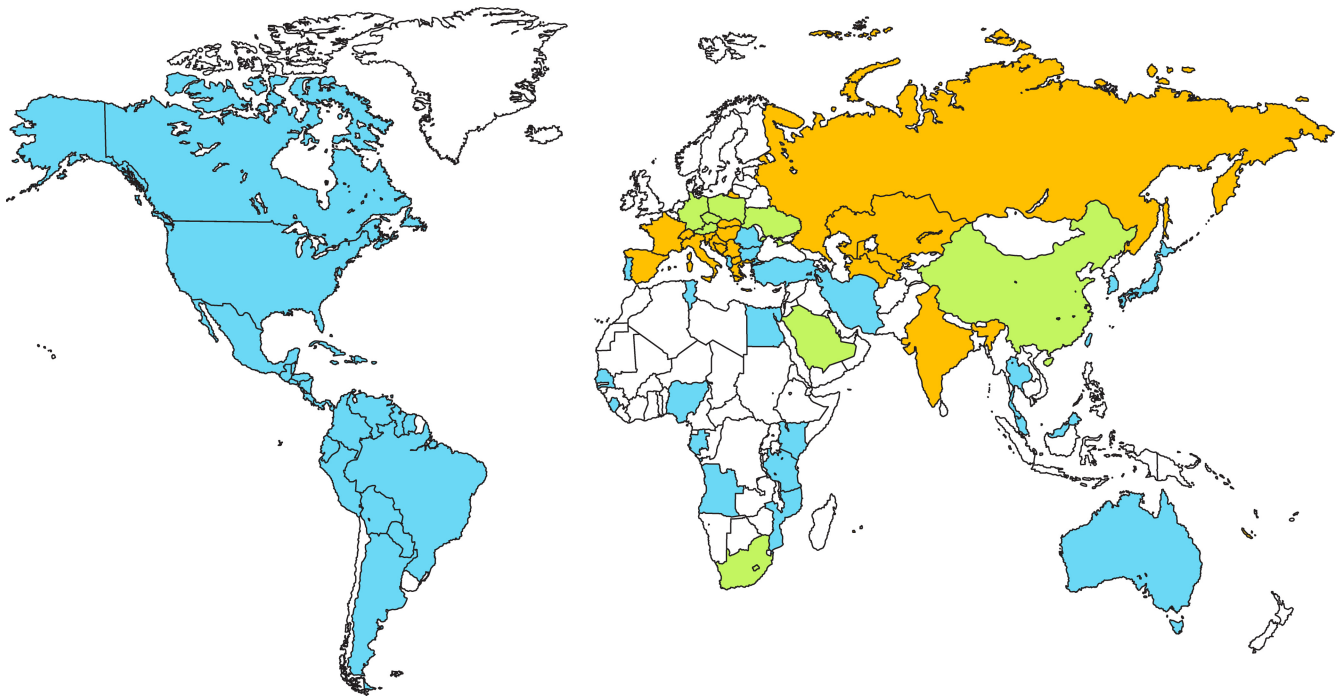

FIG 5 Current geographical distribution of canine dirofilariasis. Blue, *D. immitis* infections; green, *D. repens* infections; orange, presence of both species.

20-hydroxyecdysone (DiEcR) that shares multiple biochemical features with a similar receptor in insects has been identified in *D. immitis* and characterized. This type of receptor is found in filariae whose life cycle includes a mosquito vector, but it has not been found in either nematode species that do not require vector-based transmission, e.g., the plan parasite *Meloidogyne incognita*, or free-living nematode species such as *Caenorhabditis elegans* (386). Both ecdysone and 20-hydroxyecdysone have been found free in the reproductive tract and body wall and as conjugates in the reproductive system and the digestive tract of *D. immitis* (93). Nevertheless, the ability of nematodes to synthesize such molecules has not been demonstrated to date (32). In this respect, *Wolbachia* provides the heme group to filariae, which is an essential component of cytochrome P450, required for the biosynthesis of steroidal hormones, among others (305). Since the elimination of symbiotic bacteria leads to the inhibition of the molting process in filariae, future research may provide precise information regarding how *Wolbachia* participates in the biosynthesis of steroidal hormones related to molting, helping worms with synthesis through their above-mentioned molecular contributions. Recently, a new actor in the molting process in nematodes, Di-nhr-6, an ortholog of the E75 (NR1D3) gene from *Drosophila melanogaster*, involved in molt control and metamorphosis, was characterized in *D. immitis*. This gene encodes canonical protein receptors, is developmentally regulated, and is expressed in a gender-specific manner in adults (100).

PREVALENCE AND DISTRIBUTION DYNAMICS

D. immitis affects wild and domestic canines and felines and human populations in tropical and temperate regions throughout the world, whereas *D. repens* is exclusive to the Old World. Most of the available epidemiological information originates from a limited number of countries in which these illnesses have been con-

sidered both veterinary and medical concerns for decades. Nevertheless, with increasing frequency, data are being generated in countries where dirofilariasis was not previously documented or for which information was limited. A comparison of the historical epidemiological data in a 10-year period shows that changes in the distribution and prevalence of dirofilariasis are occurring throughout the world. These changes could be partially attributed to the growing interest of the scientific community in dirofilariasis, especially with respect to human infections, and to climate change, which has increased the range of specific vectors of *Dirofilaria* spp. in some regions.

Canine Dirofilariasis

The Americas. *D. immitis* affects canine populations in most countries of the Americas except Chile, where it has not been found despite epidemiological surveys, and French Guiana and Uruguay, where studies have not been conducted (170, 220, 278, 442, 445) (Fig. 5). Dirofilariasis is spread throughout the United States, with a 1 to 12% prevalence rate (226). Initially, it was enzootic in states along the Atlantic Coast; the Mississippi, Missouri, and Ohio rivers; and the Gulf Coast, where the prevalence can reach 48.8% (58, 229, 261), and new foci have been documented in central and Western states (Wyoming, Utah, Montana, California, Oregon, and Washington) (147). In Central and South America, dirofilariasis prevalence rates range from 20% to 42% in cities on the Gulf Coast of Mexico, from 20.4% to 63.2% in the Caribbean (the Bahamas, Curaçao, Cuba, the Dominican Republic, and Puerto Rico), from 2.3% to 45% in Brazil, and from 5% to 74% in Argentina (6, 211, 218, 220, 251, 442). In Bolivia, dirofilariasis has been found in dogs and in wild canids (67, 136) and has been found only in dogs in the Galapagos Islands of Ecuador (228). Prevalence rates are much lower in regions with colder climates, such as Canada, where the reported mean prevalence rate is 0.24%

(402). However, prevalences in cold areas can reach up to 8.4%, such as in southern Ontario (204).

Periodic surveys have shown an increasing trend in the prevalence of dirofilariasis. Studies performed in the United States from 2002 to 2005 demonstrated that the incidences of cardiopulmonary dirofilariasis had increased in 30 states, decreased in 17 states, and remained steady in 3 states, with a total increase of over 5,000 infected animals during this period (170). In 2008, diagnosed cases of cardiopulmonary dirofilariasis were reported in every U.S. state (306), although transmission in Alaska is not well documented (226). In South America, Labarthe and Guerrero (220) found increasing prevalence rates in Colombia (from 4.8% to 8.4%) and Argentina (from 3.5% to 5.1%) and declining rates in Brazil (from 7.9% to 2%) based on comparisons of the earliest and most recently published reports from those countries.

Europe. As described above, the epidemiological profile of canine dirofilariasis in Europe is characterized by the presence of *D. immitis* and *D. repens*, the coexistence of both species in some countries, and their expansion within countries where they are traditionally endemic and toward northern and central Europe (most noticeably *D. repens*) (Fig. 5). Among countries with historical records on dirofilariasis, only Portugal reported the presence *D. immitis*, with the highest reported prevalence rate (30%) for the island of Madeira (11). *D. immitis* is present throughout most of Spain (although some regions have not been surveyed), with prevalence rates of 33 to 40% in the Canary Islands and some humid peninsular regions (280), whereas *D. repens* has been reported only along the Mediterranean coast, with a markedly elevated prevalence in some locations (37.1%) (73). In France, *D. repens* was reported to be more common than *D. immitis* (89) and is present in 19 of 62 districts, with an estimated mean national prevalence of 1.3% (418). The geographic distribution of *D. immitis* reaches a latitude of 50°N (124). In Italy, the prevalence of *D. immitis* exceeds 50% in the broad area of endemicity of the Po river valley, and more moderate rates are observed in the central areas (147); in contrast, *D. repens* is present throughout the country (420), with a prevalence rate of 30% in the Po river valley (418). The prevalence rates of *D. immitis* and *D. repens* in Greece are 10% and 30%, respectively (333), and historical data revealed the presence of *D. repens* in the Ukraine by Petropaulovsky in 1904 and in Russia by Gurvich in 1929, as reviewed by Artamonova (13).

Epidemiological studies and recent clinical reports on the expansion and emergence of dirofilariasis described a significant prevalence of autochthonous infections of dogs with *D. immitis* and/or *D. repens* in central and northern European countries where canine dirofilariasis was previously not reported or where cases were only sporadically found (see Fig. S1 in the supplemental material) (108, 123, 126, 149, 312, 319, 332, 349, 398, 409, 410, 455, 459). Cases of dirofilariasis were first reported in southern Switzerland in 1995 (109). A subsequent epidemiological study found *D. immitis* and *D. repens* in 6% of the dogs surveyed in this country, which was regarded as being free of dirofilariasis until those reports were published (339), with the most likely source of the introduction of the parasite being the border region near the Po river valley (Italy) (147). In the area surrounding Rostov-on-Don (southern Russia), the epidemiological profile has substantially changed over the last decade. In 1997, a prevalence of 30% was reported for *D. repens* (14), whereas in 2011, 20.25% of dogs were infected with *Dirofilaria* spp., 44.7% of which were infected with *D. repens*, 30.3% of which were infected with *D. immitis*, and

25% of which were coinfecting with both species (197). Distribution patterns are also changing in the countries of southern Europe where *Dirofilaria* spp. are traditionally endemic. In Spain, a significant prevalence of *D. immitis* has been reported for two northern provinces for which historical data on dirofilariasis are not available (294, 392). In Italy, epidemiological data from several decades (1960 to 2000) reveal both a geographical expansion and an increasing prevalence of *D. immitis* in northern regions where it is hyperendemic (147), the establishment of new foci of *D. immitis* and *D. repens* in the central regions (426), and an increase in their prevalence in regions that previously experienced only sporadic cases (137, 149, 376).

Africa. The distribution of canine dirofilariasis in Africa is not well known due to the paucity of epidemiological studies, the lack of methodological details regarding the assays employed for those studies, and the large variety of filaria species endemic to this continent. Genchi et al. (147) reported the presence of *D. immitis* in dogs in Morocco, Tunisia, Egypt, Tanzania, Kenya, Mozambique, Malawi, Senegal, Angola, Gabon, and Nigeria and in both dogs and cats in Sierra Leone (Fig. 5). In South Africa, autochthonous *D. repens* infections have been reported, whereas *D. immitis* infections seem to have been imported (147).

Asia and Australia. Historical data reviewed previously by Artamonova et al. (14) indicate the presence of *D. immitis* in various countries of central Asia. *D. immitis* has also been found in canine populations in Iran, with variable prevalence rates in different regions of the country (24). In India, *D. immitis* is distributed primarily across the northeastern region, and the presence of both *D. immitis* and *D. repens* in the province of Delhi has been confirmed (271, 334). To date, the highest prevalence rates of *D. repens* are found in Iran (61%) and in Sri Lanka (60%) (418). In Malaysia, the prevalence of *D. immitis* has reached 70% in some areas (reviewed in reference 147). In Japan, studies reported in the last decades showed high prevalence rates for *D. immitis* (46.8% and 59%) (143, 310). Elevated prevalence rates have also been found for South Korea and Taiwan (227, 403, 453). In Australia, *D. immitis* is endemic along the coast and in the eastern provinces, with prevalence rates similar to those found for the southwestern coast of the United States (46) (Fig. 5). Both *D. immitis* and *D. repens* have been reported in New Zealand but do not seem to be established in this country, with *D. immitis* periodically being diagnosed in dogs imported from Australia (264).

Feline Dirofilariasis

An exhaustive review of the status of global feline dirofilariasis based on clinical reports and epidemiological surveys was presented previously by Newcombe and Ryan (309). According to that study, feline *D. immitis* infections tend to be detected in the same areas as canine infections albeit with prevalence rates that are the 5 to 20% of those found for dogs. In the United States, feline dirofilariasis has been reported in 29 states, with prevalence rates from 3% to 19%, with the highest rates in the areas with the highest levels of endemicity in dogs, and has been found in both feral and domestic cats. Reports have also described the presence of feline dirofilariasis in Canada, Brazil, and Venezuela (309).

In Europe, feline dirofilariasis has been found in northern Italy, where Kramer and Genchi (212) reported a prevalence rate of 7 to 27% in the hyperendemic region of the Po river valley. In the Canary Islands, two seroepidemiological studies showed an increase in feline dirofilariasis prevalences from 18.3% to 33% be-

tween 2004 and 2011 (281, 289). In Japan, a prevalence rate of 2% has been shown for the Kanto region (143), and a prevalence rate of 3 to 5.2% has been found for domestic cats on the islands of Honshu and Kyushu (362), whereas in South Korea, 2.6% of feral cats harbored parasites (240). In Australia, adult worms were found in 2 of 101 analyzed cats from the suburbs of Sydney, and 3 others tested positive for antigens (199). Various studies have shown that feline dirofilariasis is present in other countries, such as Sierra Leone, Armenia, China, the Philippines, Malaysia, Tahiti, and Papua New Guinea (309).

Dirofilariasis in Wild Carnivores

Microfilaremic infections of various species of wild carnivores by *D. immitis* in many U.S. states have well documented (101, 141, 308, 318). Most of those studies were performed on carnivores with peridomestic habits, such as coyotes (*Canis latrans*), which may constitute an excellent sentinel for the spread of *D. immitis* (308, 367, 452), and foxes (*Vulpes vulpes*) (105, 452), with additional sporadic reports of infections in other wildlife carnivores (261). Highly variable prevalence rates have been reported, ranging from 16% in Illinois (308) and 43% in Florida (139) to 71 to 100% in coyotes, red wolves, and their hybrids in Texas, where *D. immitis* is considered an important cause of morbidity and mortality for these species (101). The expansion of dirofilariasis in coyote populations has been studied in California, where it has been demonstrated that the Sierra Nevada focus is stable, because the prevalence in this area did not change substantially from the period of 1975 to 1985 to the period of 2000 to 2002 (from 35% to 42%). However, in two other foci, the Northern California Coastal Range and south of the San Francisco Bay, the prevalence increased 4-fold throughout the same period and reached levels similar to those reported for the Sierra Nevada region, suggesting a spread of the parasite from this region toward the Pacific coast (366). *D. immitis* has also been identified in wild canines of South America. In a study of disease incidence among protected and released wolves (*Chrysocyon brachyurus*) on a natural reserve in Bolivia, most of the captive animals were infected with *D. immitis* (67). One epidemiological study revealed that 6.4% of red foxes in the areas surrounding Sydney (Australia) were infected with *D. immitis* (257).

The presence of *D. immitis* in foxes and jackals (*Canis aureus*) in numerous European countries has been described. In Spain, one infection of a wolf and sporadic infections of foxes have been reported for different areas of the country (154, 250, 383). In a study conducted on different ecosystems, the highest prevalence rate was found for agricultural areas (32%), whereas semiarid regions showed much lower rates (1.7%), and no infections were found in mountain foxes (161). Foxes infected with both *D. immitis* and *D. repens* in Italy (247, 254) and foxes and jackals infected with *D. immitis* in Bulgaria (reviewed in reference 261) have been found. Although infections in wild carnivores have been considered accidental and irrelevant for pets (318), interactions among wildlife reservoirs, pets, and humans may be intense in agricultural or suburban areas, where peridomestic interactions could occur (161, 257). Thus, the true impact of wild infections on the transmission dynamics of dirofilariasis should be carefully assessed.

The presence of *D. immitis* in many wild cats (ocelots, jaguars, lions, tigers, cougars, and leopards) and in black bears, both in the wild and in captivity in zoos, has also been reported. Nevertheless,

the lack of microfilariae in the reported infections indicates that these hosts play no significant role in the transmission of this disease (261).

Dirofilariasis in Human Hosts

Wherever canine dirofilariasis exists, there is a risk of human infection. Epidemiological studies of human dirofilariasis have followed two different approaches: retrospective reviews of previously published cases and seroepidemiological analyses. Each of these approaches provides information on different yet complementary aspects of human infections. The following data are based on previously reported retrospective reviews (103, 148, 197, 226, 302, 328, 391) and on bibliographic searches for recently reported cases. The worldwide distribution of human dirofilariasis, as it is currently known (Fig. 6), does not coincide exactly with that of canine dirofilariasis, mainly due to the lack of data. There are countries with reported human cases in which data regarding canine infection are unavailable and vice versa; e.g., cases of human subcutaneous dirofilariasis caused by *D. repens* have been found in countries where only canine *D. immitis* dirofilariasis has been described. Approximately 1,782 human dirofilariasis cases have been reported, 372 of which were pulmonary and 1,410 of which were subcutaneous/ocular cases.

In the Americas, *D. immitis* pulmonary dirofilariasis predominates. In the United States, 116 cases have been reported, originating primarily in the southeast regions, where canine prevalence rates are highest (47, 226, 285, 299, 300, 400, 411, 423, 448). In South America, around 50 cases have been found, mainly in southwestern Brazil (273, 358, 442) and sporadically in Costa Rica, Argentina, Venezuela, and Colombia (39, 65, 370, 442). Regarding reported cases of subcutaneous/ocular dirofilariasis in North America, these have been frequently attributed to *Dirofilaria tenuis* and *Dirofilaria ursi* or *D. ursi*-like species (92, 113, 173, 179, 200, 314, 315, 450, 451) and to *Dirofilaria* spp. and *D. immitis* in a single case (423). In South America, two cases were recently reported: one subcutaneous infection in Chile which was attributed to *Dirofilaria* spp. (the first report from Chile) (337) and one ocular infection in Brazil caused by a species that was morphologically and phylogenetically similar, but not identical, to *D. immitis* (317).

In the Old World, where *D. immitis* and *D. repens* cocirculate in populations of animal reservoirs, subcutaneous/ocular dirofilariasis cases involving *D. repens* ($n = 1,370$) largely predominate over pulmonary dirofilariasis cases (35), even in areas where *D. immitis* is highly endemic (391). On the contrary, in Japan, most human cases (152) have been attributed to *D. immitis* (226, 275, 368). Numerous human cases have also been reported for the European Union (586 subcutaneous/ocular and 33 pulmonary cases), Russia (622 subcutaneous/ocular and 3 pulmonary cases), and Sri Lanka (more than 132 subcutaneous/ocular cases). Subcutaneous/ocular infections caused by *Dirofilaria* species other than *D. repens* are quite rare in the Old World (45, 315). Until 1999, most reported cases originated from Mediterranean nations where *Dirofilaria* spp. are traditionally endemic (Italy, France, Greece, and Spain) (302, 328), with sporadic reports of small outbreaks of subcutaneous/ocular infections in Germany, the Netherlands, the United Kingdom, and Norway (302). Over the following decade, more cases were reported in Mediterranean countries (5, 9, 106, 128, 138, 155, 160, 177, 183, 201, 274, 323, 325, 326, 329, 331, 343, 353, 357, 379, 387); at the same time, a series of cases was described

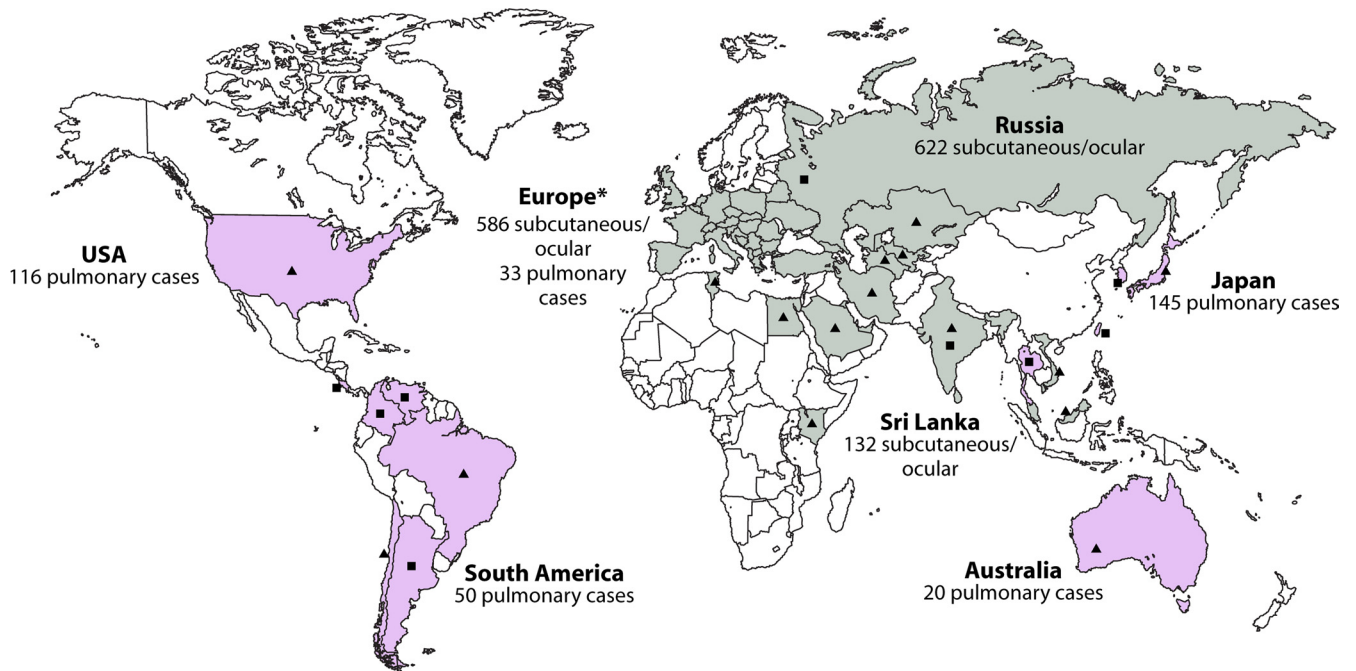

FIG 6 Current distribution of human dirofilariasis. Purple, countries in which *D. immitis* cases predominate; gray, countries in which *D. repens* cases predominate; ■, sporadic pulmonary cases; ▲, sporadic subcutaneous/ocular cases. The asterisk indicates that data from European countries except for the former Soviet Union were included.

in Turkey, Serbia, Croatia, Hungary, and Austria, and sporadic cases occurred in seven other countries (Table 2) (19, 20, 25, 44, 54, 127, 148, 209, 217, 244, 341, 412, 461). In this decade (2000 to 2010), subcutaneous/ocular dirofilariasis expanded from southern to central and northern Europe (149, 391, 393). By reviewing

TABLE 2 Epidemiological data on human dirofilariasis, with special reference to Europe

Country	No. of cases					
	Pulmonary dirofilariasis			Subcutaneous dirofilariasis		
	Until 1999	2000–2011	Total	Until 1999	2000–2011	Total
Spain	5	3	8	6	2	8
France	2	2	4	24	63	87
Italy	3	10	13	135	188	323
Greece		3	3	10	25	35
Hungary			0		31	31
Croatia			0		10	10
Serbia			0	3	19	22
Germany	2	1	3	6	3	9
Turkey			0	1	21	22
Russia		2	2	61	561	622
Austria			0		>16	>16
Ukraine			0	23	1	24
Others ^a						170

^a Countries with subcutaneous/ocular sporadic or imported cases due to *D. repens* include Bulgaria, Dubai, Georgia, Kazakhstan, Kenya, Iran, Israel, India, Japan, Malaysia, Poland, Romania, Slovakia, Slovenia, Sri Lanka (>132 cases), Tunisia (10 cases), Turkmenistan, Vietnam, Uzbekistan, Egypt, Saudi Arabia, Kuwait, Norway, Belgium, Australia, Brazil, Chile, and the United States. Countries with pulmonary sporadic dirofilariasis cases attributed to *D. immitis* include India, South Korea, Thailand, Taiwan, Costa Rica, Argentina, Venezuela, and Colombia.

data for the whole territory of Russia between 1915 and 2008, we have found that researchers reported 570 subcutaneous/ocular dirofilariasis cases (103). Fifty-two additional cases have been reported for various regions throughout Russia after that date (13, 35, 110, 408), along with three more cases of pulmonary filariasis (132, 197), with the nation’s southwestern regions accounting for the majority of cases (197). In Australia, 18 pulmonary cases had been reported until 1999 (66, 176, 283, 284), and only two additional cases, one pulmonary (303) and one subcutaneous (404), have been reported since then. One pulmonary case (probably imported from Fiji) has been reported for New Zealand (189).

Retrospective reviews of reported cases offer only a partial view of human dirofilariasis; i.e., they portray only “the tip of the iceberg” (391), and regions of endemicity showing vectors with zoonanthrophilic habits probably have higher frequencies of human infections than reported in the literature. This underreporting could be related to the fact that symptoms in dirofilariasis patients, especially in pulmonary infections, may go unnoticed or be misdiagnosed.

Antibody detection in the blood allows the evaluation of the risk of dirofilariasis infection in a defined geographical region. Seroepidemiological studies of residents of areas of endemicity reported high rates of infection similar to those of canine reservoirs of the same areas: 21% and 28% for *D. immitis* in the western Iberian Peninsula and Tenerife (Canary Islands), respectively (129, 344, 395); 10 to 30% in different isoclimatic regions of Grand Canary Island (282); 32.3% for *D. immitis* in northern Italy and 19.5% for *D. repens* in Sicily (345); and 10.4% for *Dirofilaria* spp. in southern Russia (197). In the United States, some epidemiological studies have registered seroprevalences of 13.8% and 16.3% for anti-*D. immitis* IgG and IgE, respectively, in children of Hawaii (112); 27% (IgG) and 5% (IgE) in inhabitants of Maryland

TABLE 3 Species of mosquitoes whose vector capacities for *D. immitis* have been demonstrated

Species	Location (reference[s])
<i>Aedes aegypti</i>	French Polynesia (365) Argentina (442)
<i>Aedes albopictus</i>	Italy (74, 77) United States (95, 235) Taiwan (221)
<i>Aedes caspius</i>	Italy (76)
<i>Aedes crucians</i>	United States (235)
<i>Aedes notoscriptus</i>	Australia (366)
<i>Aedes ochlerotatus</i>	America (243)
<i>Aedes punctipennis</i>	United States (235)
<i>Aedes punctor</i>	Italy (75)
<i>Aedes scapularis</i>	Brazil (219)
<i>Aedes sierrensis</i>	Utah (United States) (380)
<i>Aedes taeniorhynchus</i>	Brazil (4, 59) Yucatan (Mexico) (253)
<i>Aedes triseriatus</i>	Missouri (United States) (107)
<i>Aedes vexans</i>	Turkey (460)
<i>Anopheles maculipennis</i>	Italy (76)
<i>Culiseta incidens</i>	California (United States) (424)
<i>Culex annulirostris</i>	Australia (366)
<i>Culex pipiens</i>	Italy (74, 76) Argentina (442) Spain (286) Turkey (460)
<i>Culex quinquefasciatus</i>	Brazil (4)
<i>Culex theileri</i>	Madeira (Portugal) (371) Iran (23)

(230); and 5.2% in Illinois (378). In addition, serological techniques have allowed the identification of human dirofilariasis in areas and contexts in which it otherwise would not be detected due to their isolation and lack of diagnostic resources, such as in an indigenous Tikuna community in the Amazon in which dogs carry *D. immitis* (445). These data suggest that the risk of human infection by either *D. immitis* or *D. repens* is much higher than retrospective reviews of previously reported cases would indicate.

Dirofilaria spp. in Vector Species

Culicid mosquitoes are highly diverse. More than 3,000 species have adapted to a range of habitats that extend from coastal areas to mountain ranges. Few studies have aimed at determining how many of those species are involved in the transmission of *D. immitis* and *D. repens*. Reviews by Cancrini and Kramer (75) and Cancrini and Gabrielli (74) reported that multiple species of *Aedes*, *Culex*, and *Anopheles* allow the development of both of the above-mentioned *Dirofilaria* species. Further studies with animal/human bait traps performed in the United States, Italy, and Brazil have determined which vector species are preferentially attracted by different hosts of *Dirofilaria* spp. Specific identification by the localization of enzymatic activity in recovered larvae or PCR-based filarial DNA amplification (130) has demonstrated vector activity for *D. repens* by *Anopheles maculipennis* (142), *Aedes aegypti* (94), *Mansonia uniformis* (41), *Mansonia annulifera* and *Armigeres obturbans* (171), and *Aedes albopictus* (77). The species that have been implicated in *D. immitis* transmission (all of which belong to the genera *Culex*, *Aedes*, *Anopheles*, and *Culiseta*) are listed in Table 3. Epidemiological studies of vectors from around the world indicate that the prevalence of *Dirofilaria* is lower in

mosquitoes than in vertebrate hosts: 1.06 to 1.77% in *Aedes poly-nesiensis* in American Polynesia (85), 1.04% in *Aedes vexans* in Turkey (51), 6.2% in *Aedes taeniorhynchus* in the Yucatan Peninsula (Mexico) (253), 10% in *Culex theileri* in Iran (23), 2.3% in *Ae. albopictus*, 1.38% in *Anopheles crucians* and 0.85% in *An. punctipennis* in Georgia (235), and 3.8% in *Culex pipiens* in Turkey (460).

Relevant Research Approaches to Climatic Change and Other Factors That Influence Transmission and Distribution Dynamics of *Dirofilaria* spp.

The transmission of *Dirofilaria* spp. in a given region depends on the presence of a minimum number of dogs infected with adult worms producing microfilariae and on the presence of one or more mosquito species capable of transmitting the parasite. Therefore, dirofilariasis transmission is influenced by two factors that affect each of the two components of the worms' life cycle: (i) human behavior with respect to pets and (ii) climatic factors that allow for the presence of competent vector populations and *Dirofilaria* sp. larval development in these vectors.

The presence of infected dogs depends largely on pet management approaches, including the correct diagnosis and application of chemoprophylaxis, trips to and from regions of endemicity, and changes of residence. Some of the facts reported in the literature demonstrate this influence. In Canada, the emergence of infection foci in British Columbia has been documented and was attributed to hunting dogs imported from Texas (462). In the United States, after Hurricane Katrina, many dogs and cats were relocated to other regions of the United States and Canada. Among the relocated animals, 48.8% of dogs and 3.9% of cats were positive for heartworm, thus contributing to the geographical dissemination of dirofilariasis (229). In Grand Canary Island, the prevalence of *D. immitis* increased from 28% to 58.9% between 1988 and 1998 (279, 360), followed by a decrease to 19.2% in 2011 (281), coinciding with the widespread use of chemoprophylaxis. However, the prevalence remains at 40% in Podenco Canario hounds (a native breed of hunting and guard dog), which are kept in poor conditions and exposed to mosquitoes without chemoprophylaxis (279, 282). Compared with *D. immitis*, the rate at which *D. repens* is being introduced into central and eastern European nations is attributed to, among other factors, dogs acquiring subcutaneous dirofilariasis in southern regions of endemicity that go undiagnosed due to the asymptomatic course of the disease, with the dogs thus remaining untreated and becoming reservoirs that spread the infection beyond the region of endemicity in which they were originally infected when moved (148).

Mosquito colonization, development, and activity are regulated by climate, primarily temperature and humidity, and temperature also influences *Dirofilaria* sp. L3 development inside mosquitoes. It has been experimentally demonstrated that the development of infectious L3 larvae requires 8 to 10 days at 28°C to 30°C, 11 to 12 days at 24°C, and 16 to 20 days at 22°C. Below 14°C, development arrests, although it can be restarted when the temperature increases above this threshold (74). Consequently, the climate and its changes determine the presence and dynamics of transmission of dirofilariasis in temperate regions (149). A good example of the impact of climate on the distribution and prevalence of dirofilariasis is illustrated by Grand Canary Island, where the semitropical climate changes with altitude. Four isoclimatic zones have been defined, with marked temperature and humidity differences

among them, and the prevalences of *D. immitis* among the canine populations of each zone are significantly different: 25.47% and 30.4% in the stepparic and mild climate zones, respectively; 13.57% in the dry desert climate zone; and 10% in the temperate cold climate zone (282).

There is currently a scientific consensus regarding the phenomenon of climate change due to human activities (427). It is estimated that a total increase of 1.1°C to 6.4°C in temperature all over the world will be effected by the end of this century (186). Global warming affects host-parasite systems by influencing the amplification and emergence of parasite populations, inducing changes in the development and survival rates of both parasites and vectors, and altering seasonal transmission dynamics (68). With respect to dirofilariasis, climate change is lengthening annual periods of mosquito activity, shortening larval development periods, and increasing transmission in many geographical regions.

Human activities such as the urbanization of wilderness areas at city peripheries and the construction of irrigation and artificial aqueduct systems also contribute to the spread of dirofilariasis by creating microhabitats that favor vector population growth in regions where such habitats do not naturally exist. The combination of those changes with climate change is driving mosquitoes into large areas of temperate regions and contributing to changes in the global distribution of dirofilariasis. One example is the Asian tiger mosquito, *Ae. albopictus*, which was introduced into the Americas and Europe by the commercial tire trade through tires harboring mosquito larvae and which is spreading rapidly in newly colonized areas (3, 165, 352) and becoming established in regions on both continents where dirofilariasis is endemic. *Ae. albopictus* feeds on a broad range of mammalian species, including humans, and has adapted its development to environmental conditions in temperate areas (120, 361). *Ae. albopictus* has been shown to be a natural vector for both *D. immitis* and *D. repens* in Italy and for *D. immitis* in Taiwan and the United States (79, 221, 235). It is likely that *Ae. albopictus* vector activity for *Dirofilaria* will continue to spread; indeed, its introduction into other areas where dirofilariasis is endemic, such as the Mediterranean coasts of France and Spain, has already been observed (359, 375). The stable presence of this vector increases the risk of infection for animals and humans because its diurnal activity adds to the nocturnal activity of indigenous mosquito species (74).

The variety and abundance of vector species, their feeding preferences and activity patterns, the numbers of parasitic mosquitoes that survive infection, and the number of larvae that complete development to L3 are all factors that determine the efficiency of dirofilariasis transmission in a given area (75). For example, *C. pipiens*, which has been found to be infected by *Dirofilaria* spp., is highly abundant in various regions of endemicity in Europe and Asia, and its populations remain active throughout the summer; consequently, *C. pipiens* is considered a potential primary vector for dirofilariasis wherever it resides (10, 30, 286), although other species in the same areas can contribute to transmission. Therefore, the influences of all of these factors must be evaluated together. When mosquitoes are abundant, a reduction of the number of reservoirs is not sufficient to reduce the risk of infection. Otherwise, the spread of the disease across previously infection-free regions permits parasite introduction into naïve canine populations, which are less resistant than those residing in regions of endemicity.



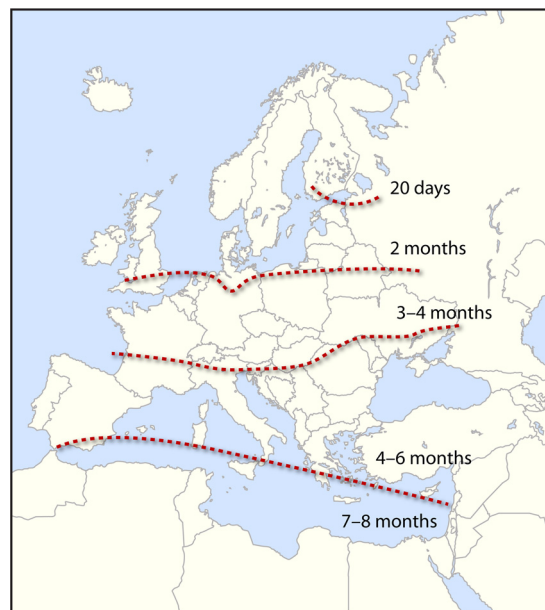

FIG 7 Approximate length of the transmission periods of *Dirofilaria* spp. per year in Europe (calculated with data from references 142 and 149).

Novel tools for the study and prediction of changes in the distribution of dirofilariasis. Because climate plays a fundamental role in the epidemiology of vector-borne diseases, including dirofilariasis, and considering the trend of increasing environmental temperatures, it is necessary to apply surveillance protocols to detect those changes and apply adequate preventive measures when needed (413). Geographic Information Systems (GIS) comprises tools for gathering, analyzing, and presenting spatial data, and remote sensing (RS) is a technique that allows the study of objects without direct contact via image capture. These systems have two important applications to health research: (i) disease mapping and (ii) the development of predictive models for disease transmission dynamics (356). Both of these applications are important as a basis for decision making regarding the control of parasitic diseases.

As mentioned above, L3 development progresses exclusively at temperatures above 14°C until the accumulation of enough “degree-days” allows the maturation of infective L3 larvae. Degree-days are calculated in terms of heartworm development units (HDUs) (401). Complete L3 development requires 130 HDUs within the mosquito life span, which is estimated to be 30 days, and development will be completed independent of temperature fluctuations below the 14°C threshold during this period (245). Based on these calculations and on temperature and rainfall records from meteorological stations, together with information on localization and other temporal and geographical factors in the regions studied, a series of surveys using GIS and RS has been performed to create predictive models for dirofilariasis. Studies in Europe have allowed the determination of the number of annual *D. immitis* generations and the length of periods of high infection risk throughout several regions of the continent (Fig. 7) (148, 149, 150). These studies have shown that summer temperatures are enough to foster the extrinsic incubation of *Dirofilaria* even in colder climates, if dirofilariasis were to be introduced to the reservoirs of these areas. Therefore, if the current trend of rising

temperatures continues, it is estimated that within a few years, dirofilariasis could be introduced into areas in central and northern Europe where it is not currently endemic. These predictions seem to have been confirmed by epidemiological studies over the past decade that demonstrate both the emergence and the reemergence of dirofilariasis in humans and in animal reservoirs, as mentioned above. Related calculations regarding L3 development in vectors and the temperature requirements for it have been used by other authors to study the epidemiology of dirofilariasis in very specific areas. For example, Medlock et al. (270) demonstrated that in the United Kingdom, the temperatures during two summer seasons between 1995 and 2000 were warm enough to allow the complete development of *Dirofilaria* larvae in the southern regions, and in five of those summers, such conditions allowed L3 transmission in the areas surrounding London. Previously, Medlock et al. (269) studied the likelihood of the introduction of *Ae. albopictus* into England and concluded that this species could adapt to conditions in the south of the island with potential activity in 4 to 5 months per year, thereby increasing the risk of dirofilariasis transmission. Studies by Vezzani et al. (441, 442) demonstrated that dirofilariasis in Argentina has a seasonal transmission pattern like that in Europe and established a potential transmission window of nearly 6 months for Buenos Aires.

CLINICAL FEATURES OF HUMAN AND ANIMAL DIROFILARIASIS

Heartworm Disease in Dogs, Cats, and Ferrets

Dogs. Canine cardiopulmonary dirofilariasis (heartworm disease) is a serious and potentially fatal disease caused primarily by adult *D. immitis* worms (144, 261, 440, 444) and their antigenic products, including *Wolbachia* symbiotic bacteria (216).

Heartworm disease usually develops a chronic progression, first showing vascular and pulmonary effects and eventually affecting the right chambers of the heart (Fig. 8) (432). The first lesions occur on the walls of the pulmonary arteries and are key to the subsequent development of pulmonary and cardiac pathology. After the arrival of worms in the pulmonary arteries, an enlargement of endothelial cells in the vascular tunica intima occurs, resulting in the narrowing of vessels (endarteritis). Additionally, intercellular spaces increase, cells begin to deform (their longitudinal axes are modified due to mechanical trauma) (440), and the elasticity of the arterial walls is altered (193). The damaged arterial surface facilitates the passage of albumin, plasma, and blood cells into the perivascular space, stimulating the proliferation of smooth muscle cells in the vascular tunica media, which migrate to the lumen and induce intravascular villus formation (proliferative pulmonary endarteritis) (Fig. 9A), to which endothelial-like cells and collagen fibers also contribute (72, 351). The severity of villus proliferation is related directly to the length of time of the infection, the parasite load, and the strength of the host's immune response. The arterial wall becomes rough and velvety in appearance, with a concomitant reduction of both the lumen and the compliance of the pulmonary arteries (440, 444). Pulmonary disease develops subsequent to these vascular changes. Fluids and proteins that diffuse across damaged vascular walls cause edema and inflammation of the lung parenchyma. Vascular lesions can lead to the rupture of lung vessels due to an abrupt increase in the cardiac load associated with exertion and due to hemoptysis or severe lung hemorrhage.

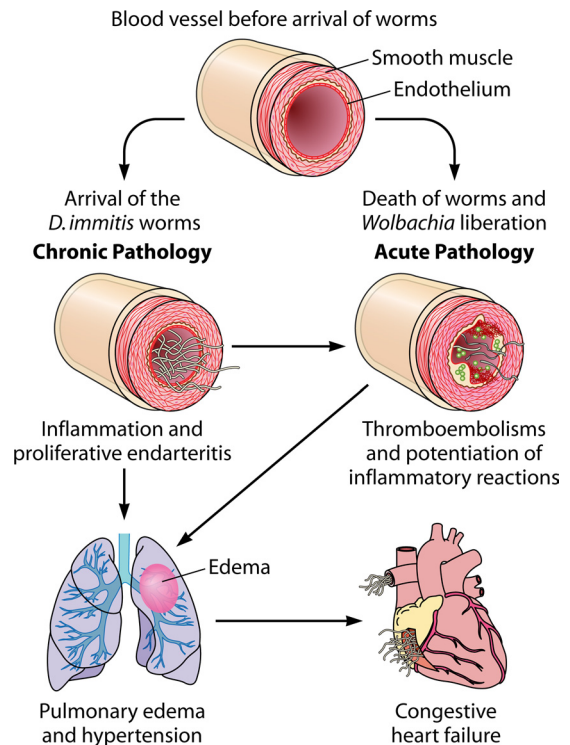

FIG 8 Progress of heartworm disease in dogs. The disease usually has a chronic progression. Initially, the damages affect the arteries, spreading later to the lung parenchyma and the right heart chambers. The simultaneous death of many worms contributes to the acute presentation.

Concurrent with the chronic progression of the disease, the death of worms, either spontaneously or by treatment with filaricides, causes acute adverse events characterized by thromboembolism (Fig. 9B) and severe inflammation, which threaten the survival of the affected animal.

The alteration of the arterial wall and the reduction in the luminal diameter of pulmonary arteries, which may be occluded by villi, thrombi, and/or the presence of worms, in conjunction with inflammatory mediators, can lead to pulmonary hypertension. This generates an overload of the right side of the heart, inducing cor pulmonale, a congestive right heart insufficiency with corresponding hypertrophy and dilation (Fig. 10A) that is worsened by changes in the tricuspid valve. In congestive right heart failure, there is generalized venous congestion as a consequence of increased systemic venous pressure.

D. immitis also causes severe renal dysfunction. Membranous glomerulonephritis has been described to be the result of alterations in the glomerular basal membrane in heartworm disease (2, 166, 203, 246). Glomerulonephritis is associated with the formation of immune complexes spurred by antigens from microfilariae, larvae, and adult worms, with the presence of microfilariae exacerbating the condition (321). Renal lesions can progress to severe nephrosis induced by proteinuria with renal insufficiency and azotemia.

A serious condition that is most frequently observed in small dogs is vena cava syndrome (VCS). This occurs via the displacement of a mass of worms from the pulmonary arteries to the right ventricle, where they interfere with the kinetics and function of the tricuspid valve, resulting in increased pressure in the right ventri-

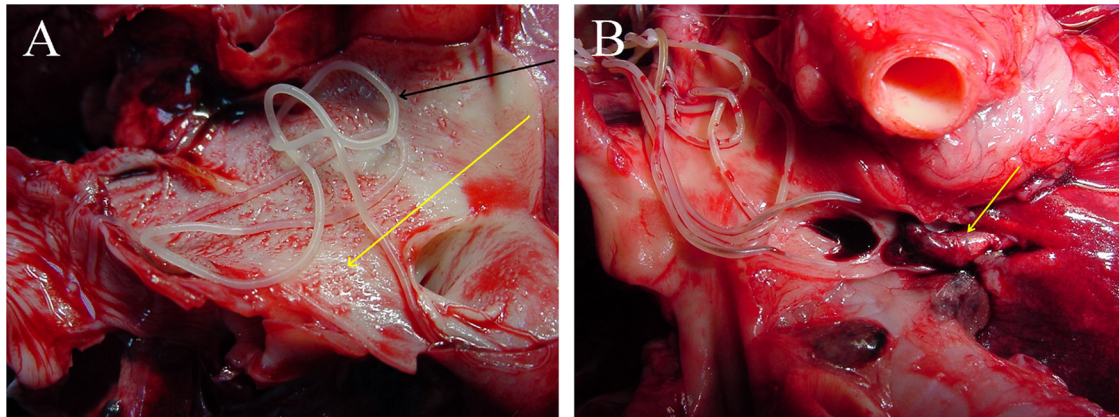

FIG 9 Pathological alterations in pulmonary arteries associated with canine heartworm disease. (A) Surface of the vascular endothelium of a pulmonary artery from a dog with heartworm disease showing well-developed intravascular villi (yellow arrow). The black arrow indicates the presence of an adult worm. (B) Large thromboembolism (yellow arrow) in a pulmonary artery of a dog that died of cardiopulmonary dirofilariasis. (Courtesy of L. Venco, Clinica Veterinaria Città di Pavia, Pavia, Italy.)

cle and the obstruction of the valve lumen and circulating blood, thereby producing tricuspid insufficiency (144). These factors produce both volumetric and pressure overloads in the right atrium and the caudal vena cava, with a significant elevation in venous pressure and difficulty in return circulation. This situation often leads to the death of the animal due to hemolysis, hemoglobinuria, and disseminated intravascular coagulation (DIC).

Some dogs with occult dirofilariasis exhibit eosinophilic pneumonia that produces severe respiratory distress. This respiratory syndrome is caused by an eosinophilic inflammatory reaction to microfilarial antigens, which leads to alveolar dysfunction and impaired gas exchange, resulting in hypoxemia, hypoxia, and severe respiratory insufficiency.

Dirofilariae can produce lesions in other organs due to aberrant localizations, including the brain, liver, eyes, and peritoneal cavity. Many dogs do not manifest symptoms of these ailments for months or years, depending on parasite loads, individual reactivity, and animal exertion; arterial damage is greatest among animals that exercise vigorously. A frequent symptom in dogs is a

persistent, chronic, unproductive cough, which increases with exercise, followed by moderate or severe dyspnea and/or stress tachypnea. Respiratory insufficiency increases with disease progression. Infected animals can present with epistaxis, hemoptysis, or pulmonary hemorrhage, which, if severe, can result in hypovolemic shock. Infected dogs exhibit intolerance to exercise and weakness that may be accompanied by syncope associated with excitement or increased physical activity. When congestive heart failure develops, ascites, peripheral edema, hydrothorax, and hydropericardium appear. Venous ingurgitation (jugular, cutaneous, episcleral, or retinal) and visceral congestion also occur, leading to varied symptomatology. At the hepatic level, venous congestion causes hepatomegaly. This hepatopathy leads to liver failure, which may be accompanied by jaundice, increased levels of transferases, and coagulation disorders. Congestive splenomegaly also develops. Sudden death is rare but can occur as a consequence of cardiorespiratory insufficiency, cachexia, or severe thromboembolic phenomena. VCS produces orthopnea with severe respiratory insufficiency (hypoxemia/hypoxia), pansystolic

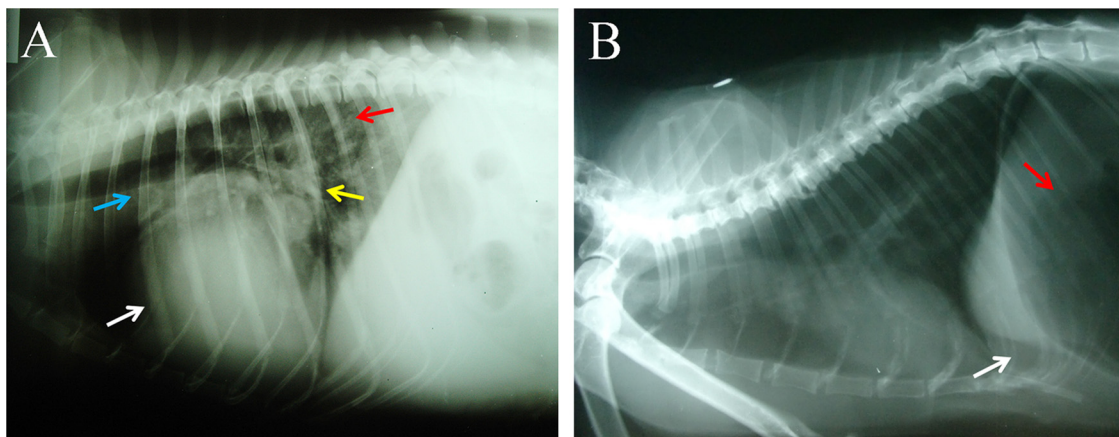

FIG 10 X-ray images of canine and feline heartworm disease. (A) Lateral thoracic radiograph of an 8-year-old dog heavily parasitized by *D. immitis*. Cardiomegaly on the right heart (white arrow), a mixed pulmonary pattern (red arrow), enlarged pulmonary vessels (blue arrow), perihilar edema (yellow arrow), and large areas of pulmonary densification are noted. (B) Lateral thoracic radiograph of a cat with heartworm-associated respiratory disease. Note the lung air trapping as evidenced by the flattened and caudally displaced diaphragm (white arrow) and the gas-filled stomach, caused by aerophagia (red arrow).

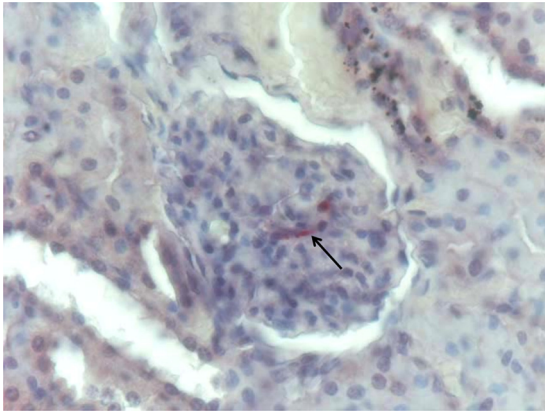

FIG 11 Anti-*Wolbachia* surface protein (WSP)-positive immunohistochemical reaction in a microfilaria from the kidney of a dog with heartworm disease (arrow).

heart murmur with tricuspid regurgitation, and hemoglobinuria by mechanical hemolysis due to turbulence caused by the interference of the accumulated worms with the blood flow (435). Extreme fatigue and complete exercise intolerance, as well as jugular pulse, DIC, decreased appetite, and, in the end, anorexia and death by cardiogenic shock, also occur. Finally, at the renal level, oliguria due to a decrease in filtration pressure and proteinuria following congestion-induced glomerular lesions may be present. Recently, IgG antibodies against *Wolbachia* were detected in the urine of dogs with heartworm disease, which is associated with the presence of microfilariae in renal capillaries (Fig. 11) and the release of *Wolbachia* when these microfilariae are destroyed (288).

Cats. Heartworm infection in cats is primarily pulmonary in nature. Infected cats can be asymptomatic carriers of the parasite or can present nonspecific clinical signs, most frequently respiratory or digestive in origin, such as chronic coughing, labored breathing, and vomiting. Some infected cats die suddenly without any premonitory signs (17, 239). When signs of infection are evident, they typically develop during the arrival of immature adult heartworms into the pulmonary vasculature and during the subsequent death of some of these worms, and signs may also develop during the death of adult heartworms. These signs are due to an acute vascular and parenchymal inflammatory response. Cats have specialized macrophages (pulmonary intravascular macrophages) in the capillary beds of the lung, and their activation is largely responsible for the exacerbated pulmonary reaction (119). The result is a nonfunctioning lung and an acute respiratory distress syndrome that is often misdiagnosed as asthma or allergic bronchitis but that is actually part of a syndrome known as heartworm-associated respiratory disease (Fig. 10B) (225). This term was coined to describe the lesions associated with the arrival and death of immature heartworms and can also be used for cats that develop the same symptoms due to the presence of adult heartworms (116). Heartworm-associated respiratory disease must be a part of the differential diagnosis when a cat presents with respiratory signs (119). In cats with either adult or immature heartworms, significant parenchymal and airway disease is manifested radiographically and histologically (17, 117). In addition, arterial and airway disease was demonstrated by Dillon et al. (117), who showed that histopathology scores for pulmonary arterioles, capillaries, bronchioles, and alveoli in *Dirofilaria*-positive cats are sig-

nificantly different from those of healthy cats (seronegative for *D. immitis*).

Histologically, the lung responds with eosinophil infiltrates in the parenchyma, pulmonary vasculature, and air spaces, causing pneumonitis. The pulmonary vessels may leak plasma and produce pulmonary edema, and due to the death of immature or adult heartworms, there is an increased level of activity of pulmonary intravascular macrophages. In conjunction with endotoxins from dead worms, cytokines, and possibly other inflammatory mediators, injury to type I alveolar cells occurs, with subsequent hyperplasia of type II alveolar cells (118). The result is diminished pulmonary function, hypoxemia, dyspnea, and cough; in some cats, this can lead to chronic respiratory disease. These findings provide evidence that pulmonary disease occurs in heartworm-infected cats, even when the infection does not progress to the adult worm stage, by inducing a strong vascular and parenchymal inflammatory response (53, 69, 114). This pronounced broncho-reactivity has been hypothesized to be due to the activity of pulmonary intravascular macrophages, a component of the reticuloendothelial system that cats, but not normal dogs, possess (118). The bronchial disease in cats with heartworm-associated respiratory disease is caused by a combination of epithelial disease, the proliferation of smooth muscle cells around the bronchioles, and an altered reactivity of bronchial smooth muscle cells to stimuli or an inhibited ability to respond to a bronchodilator; in fact, there is a loss of elasticity in the bronchioles, and the decreased lumen is more the result of epithelial infiltrates and smooth muscle cell proliferation than of bronchoconstriction (116). It has been hypothesized that the damaged cuticles of worms release large quantities of antigens and cause acute systemic shock. In an experimental model of acute systemic anaphylaxis in *D. immitis* antigen-sensitized cats, the intravenous inoculation of parasite antigens produced acute shock similar to that described above, which included dyspnea, hypoxia, and systemic hypotension (238) and for which a link between the severity of the response and the amount of inoculated antigen was demonstrated (237).

Hyperacute dirofilariasis involves severe respiratory symptoms (including respiratory insufficiency) and gastrointestinal, cardiovascular, and neurological signs (431). The most frequent symptoms include dyspnea, cough, tachypnea, vomiting that is not associated with food intake, and diarrhea. Aberrant L4 localization is more frequent in cats than in dogs, and larvae have been found in body cavities and the nervous system (16). In cases with an ectopic localization of worms, ataxia, syncope, vestibular alterations, and blindness may occur.

In nonfatal cases of acute infection, cats can transition to the chronic stage or become fully asymptomatic but later revert to the chronic form of the disease. Chronic dirofilariasis is generally associated with cases in which respiratory and/or gastrointestinal symptoms predominate, leading to severe organic degradation until the onset of cachexia (151, 431). There are no reports of congestive heart failure. In contrast, arterial wall lesions, although similar to those in dogs, are better endured by cats, which is attributed to the presence of fewer worms and a shorter duration of infection (115).

Ferrets. The ferret (*Mustela putorius*) has been an important hunting animal for centuries, and it has recently begun to be regarded as a pet. Ferrets are susceptible to dirofilariasis, and they have been used as an experimental host for heartworm studies (259). In ferrets, adult *D. immitis* worms are frequently located in

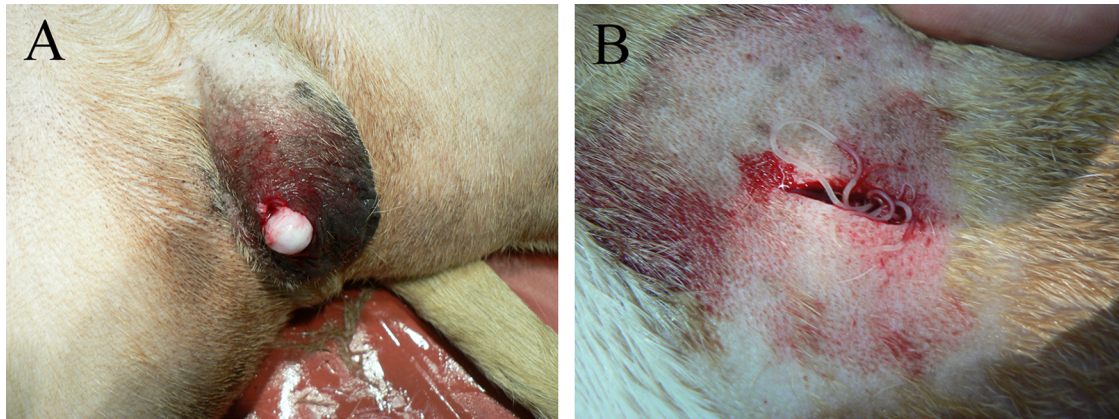

FIG 12 Canine subcutaneous dirofilariasis caused by *D. repens*. (A) Subcutaneous nodule in the scrotum of a male dog. (B) Adult worm in an open subcutaneous nodule. (Courtesy of Sergey Kartashov, Rostov, Russia.)

the cranial and cava veins as well as the pulmonary arteries and cardiac cavities (406). The presence of very few worms can cause serious symptoms and even the death of ferrets (198). Vena cava syndrome develops quite frequently, as indicated by a study by Supakorndej et al. (407) in which 1 out of 7 infected ferrets developed this syndrome. The symptoms are quite similar to those that occur in dogs, but they progress faster. These symptoms consist of lethargy, poor appetite, exercise intolerance, pleural effusion, cyanosis, and dyspnea. Hematological abnormalities such as anemia and monocytosis have also been shown. When sudden death occurs, this is caused by pulmonary embolisms (198).

Subcutaneous and Ocular Dirofilariasis in Animal Reservoirs

Subcutaneous dirofilariasis in dogs is commonly associated with the presence of adult *D. repens* worms in subcutaneous tissues (see Fig. S2 in the supplemental material) and/or subcutaneous nodules (Fig. 12) (164), although they can occupy other sites, including the ocular conjunctiva (178). The infection usually progresses asymptotically. Clinical manifestations have been classified into two clinical syndromes (377): multifocal nodular dermatitis, which is generally localized to the face, and prurigo papularis dermatitis. However, diverse dermatological signs that recur seasonally for years are common, such as pruritus in 100% of animals, erythema (79%), papules (62%), focal or multifocal alopecia (55%), hyperkeratosis (18%), crusting (14%), nodules (12%), acanthosis (5%), eczema (3%), pyoderma (3%), and edema (1%). Extradermic symptoms include conjunctivitis (46%), anorexia (35%), vomiting (26%), fever (25%), lethargy (20%), and lymphadenomegaly (10%) (417, 418). There are no experimental data regarding pathogenic mechanisms, although these alterations and lesions have been attributed to both mechanical and immunopathological processes (164).

Some reports described alterations to internal organs such as the spleen, liver, kidneys, lungs, heart, and brain that are associated with massive infections with adult worms and microfilariae (164). Cases involving intravitreal infection in dogs are unusual and may be caused by *D. repens* (172, 178) or, rarely, by *D. immitis* (102). The prognosis depends on the damage caused by the worms and the degree of success of surgical extraction (102).

Human Dirofilariasis

Pulmonary dirofilariasis. Human pulmonary dirofilariasis is characterized by the formation of pulmonary nodules (Fig. 13)

around immature adult worms that have recently molted from L4 larvae. When L4 larvae reach a small or medium branch of the pulmonary artery, they block its passage, causing embolism and localized inflammation (301). The most significant event with far-reaching consequences in human pulmonary dirofilariasis management is that the discovery of such nodules is frequently misdiagnosed as a malignant lesion (391). Gross histology reveals a central clot, which often traps a worm, surrounded by a yellowish or whitish fibrous wall 1 to 3 mm thick. In many cases, histopathology exposes worm structures at various stages of decomposition in the arterial lumen, surrounded by copious inflammatory infiltrates. In some cases, only a cellular reaction is observed because worms have already been destroyed by the time the nodule is found (391). Histological studies of lung nodules caused by *D. immitis* have shown that such cellular infiltration comprises eosinophils, lymphocytes, and plasma cells, accompanied by a histiocytic reaction and inflammatory changes in the tissues surrounding capillaries. These events are responsible for nodule for-

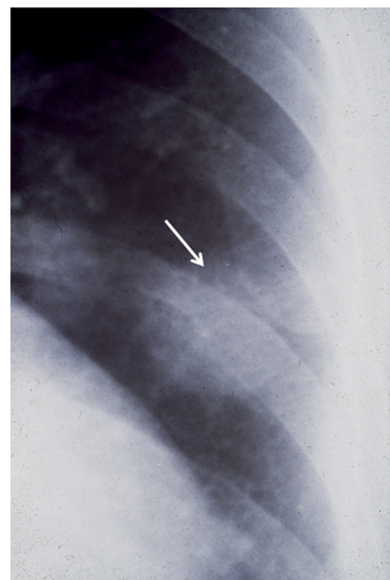

FIG 13 Human pulmonary dirofilariasis. Shown is a thoracic radiograph showing a pulmonary nodule attributed to *D. immitis* (arrow).

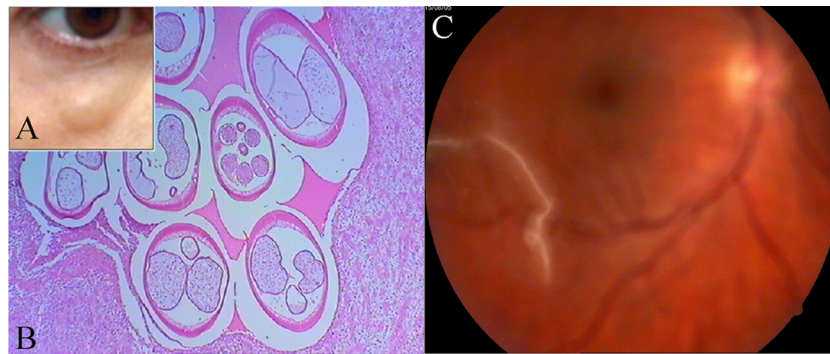

FIG 14 Human subcutaneous and ocular dirofilariasis. (A) External appearance of a subcutaneous nodule in the ocular region. (B) Histological section of a nodule showing sections of adult *D. repens* worms. (C) Intravitreal location of an adult *D. repens* worm in a human patient. (Panels A and B courtesy of Vladimir Kartashev, University of Rostov Na Donu, Rostov, Russia; panel C reprinted from reference 208 with permission.)

mation rather than infarction stemming from embolism formation. Necrotic regions with pulmonary artery disruption due to exiting worms are also frequently observed (12).

Although single nodules appear most frequently, multiple lesions have also been described, with a maximum of five occurring in the same individual (206). In general, radiological characteristics—spherical or ovoid nodules with well-defined borders and a homogeneous density—suggest a benign profile (301). Residual calcified lesions have also been described, which are consistent with the angiocentric lesions typical of dirofilariasis (97). In previous reports, times to nodule formation of 2, 3, and 8 months have been reported (191, 206, 304). To date, the longest-known residence of a single nodule is 13 years (42), during which the nodule underwent calcification, whereas a 2-year follow-up of a single nodule did not reveal any modifications to its radiological features (301). These lesions often disappear with time, suggesting that pulmonary dirofilariasis can present with transient lesions (98).

There is evidence that nodules tend to be most frequently found in the right lung although with no differences in lobar distribution. Nodules are commonly found in peripheral locations, usually in subpleural regions. Pulmonary dirofilariasis is detected at the highest frequencies in male adults with a mean age of 53 years, although infected patients range in age from 10 to 79 years (301). Only a small number of patients present with symptoms associated with pulmonary dirofilariasis. When these symptoms do arise, they are nonspecific and include coughing with pleural or nonpleural thoracic pain (at comparable frequencies), purulent or hemoptoic sputum with hemoptysis and dyspnea in the minority of cases, fever, and other nonspecific signs such as malaise and myalgia. Only one case was initially diagnosed as a pulmonary embolism. Nevertheless, this diagnosis is considered a possible cause of the symptoms in most symptomatic cases that show nodules on an X ray. Auscultation is almost always normal, with crepitation, stertor, and wheezing being the most frequent signs among abnormal profiles. When present, pleural effusion is of a low magnitude (301).

Subcutaneous/ocular dirofilariasis. Subcutaneous dirofilariasis, which is caused by adult and preadult *D. repens* worms in subcutaneous tissues, presents as a subcutaneous nodule (Fig. 14A and B) that grows gradually over a period of weeks or months. It has a firm, elastic consistency and is associated with erythema. Histology reveals four types of nodules, with diverse contents and

characteristics (327). Although the highest incidence of subcutaneous cases occurs in individuals aged 40 to 49 years, infections in patients of all ages have been described, most notably in Sri Lanka, where 33.6% of the reported infections have occurred in children under 10 years of age. In contrast to pulmonary dirofilariasis, women seem to be more susceptible to subcutaneous dirofilariasis than men (55.4% versus 44.6%).

The percentage of reported cases of ocular dirofilariasis has been increasing in recent years. Between 30% and 35% of *D. repens*-related infections occur in ocular regions (orbital zone, eyelids, and subconjunctival and intravitreal tissues) (Fig. 14C) (148, 328). Some of these cases have serious consequences, with symptoms including damaged vision, floaters, or loss of sight (148). Permanent complications, such as retinal detachment, glaucoma, opacity of the vitreous humor, crystalline lens, or other losses of visual acuity, will develop in 10% of patients (21). Additional risks and side effects are associated with the surgical extraction of worms from sensitive areas, such as the optic nerve (208). In cases with orbital localization, symptoms such as blepharodema, palpebral ptosis, and moderate ocular discomfort occur (404). Worms in the ocular conjunctiva can also cause inflammation in addition to hyperemic conjunctival tumefaction (364).

Questionable paradigms related to human dirofilariasis. The traditional picture of human dirofilariasis includes three concepts: (i) *D. immitis* is associated with pulmonary nodules, and *D. repens* is associated with subcutaneous nodules and ocular locations; (ii) human infections are caused only by immature worms; and (iii) human infections are sporadic and accidental. These paradigms are currently changing as a consequence of the data obtained in the last 10 years.

It is not infrequent to find worms of both species in anatomical locations distinct from those commonly associated with each species. *D. immitis* worms have been found in cranial, hepatic, intra-ocular, and mesenteric adipose tissues; testicular arteries; and conjunctival tissues (22, 423), and *D. repens* worms have been found in the lungs, scrotum, penis, spermatic cord, epididymis, and female mammary glands (148, 328). A questionable identification of the species causing dirofilariatic nodules (330) can be due to alterations in the parasite structures or to the decomposition of worms inside nodules. Under these conditions, the automatic attribution to a particular species due to the location of the nodule lesion and the use of diagnostic techniques with a reduced predictive value to confirm diagnosis, such as serological tech-

niques, seem inadequate to ascertain the causative *Dirofilaria* species in each particular case.

Regarding worm development in human patients, intact worms have been collected from subcutaneous nodules or ocular conjunctiva in some infections by *D. repens* (214, 315, 343, 364). Some of the collected *D. repens* worms were mature females carrying intrauterine embryos or microfilariae (214, 343). Moreover, at least three cases of subcutaneous human dirofilariasis showing circulating microfilariae have been reported (reviewed in reference 150). These data demonstrate that the full development and fertilization of *D. repens* worms in human hosts are feasible, contradicting the commonly accepted belief that *Dirofilaria* worms cannot fully develop in human patients. The reasons why these findings are restricted to *D. repens* must be carefully analyzed. It is likely that, as mentioned above, a subcutaneous/ocular localization facilitates a fast detection of the infection, being frequently referred to by the patients themselves, and as a result, many worms may still be intact upon diagnosis. In contrast, *D. immitis* pulmonary nodules are internal, and most are asymptomatic; thus, when they are diagnosed, they are more likely to be due to old infections, with the worms which caused the infection being unidentifiable due to the destruction and decomposition of parasite tissues. However, there are other factors that could influence the lack of reports of fully developed worms in patients with *D. immitis* to be considered. A recent analysis of *D. immitis* and *D. repens* proteomes and immunomes showed that *D. immitis* stimulates more vigorous antibody production against its energy metabolism and detoxification machinery than *D. repens*. If these specific antibodies can block the activity of parasitic enzymes, these data could account for the limited capacity for survival of infective *D. immitis* larvae over the infection time in human patients, due to worm metabolism blockage, and, consequently, could account for a lack of worm maturation in this host (158).

Currently, human dirofilariasis is considered an emerging disease in some areas (214) because of the dramatic increase in the number of reported human cases (mostly subcutaneous/ocular cases) in the last 10 years. This contradicts the concept that human dirofilariasis is accidental and infrequent. Geographic expansion and the increased prevalence among canine populations are likely to run in parallel with the increase in numbers of human cases. The frequently asymptomatic character of *D. repens* in dogs and, thus, the lack of its clinical diagnosis could contribute to its silent spread through canine reservoirs, increasing the risk of infection in humans residing in the same areas (148). Some other factors that are not related directly with the epidemiology of the disease could have contributed to the detection of an increased number of human cases in the last years. In this respect, more than 80% of all human cases have been identified in a small set of countries (see "Dirofilariasis in Human Hosts"), countries in which research groups traditionally working with human dirofilariasis are found. Not surprisingly, other countries with frequent canine dirofilariasis infections show sporadic or no reports of human infections. This shows that the medical community's knowledge of and vigilance for these parasites can decisively influence the successful detection of human cases, the numbers of which are likely to be underestimated in many areas of endemicity.

A second point of discussion is that the increase in the number of human cases is due mostly to subcutaneous/ocular reports, with few pulmonary cases being reported in Europe. This has been attributed to the presence of two different variants of *D. immitis* in

America and in Europe, with the Old World variant exhibiting no pathogenic role in humans. Furthermore, it has been pointed out that cases attributed to *D. immitis* in European patients may not be well characterized and instead represent *D. repens* infections (330), thereby rendering *D. repens* almost exclusively responsible for human infections in Europe. However, some data contradict this hypothesis. For example, it was demonstrated that *D. immitis* worms from diverse geographical origins, including Old World and New World locations, display genetic homogeneity (38, 182). In addition, some of the pulmonary cases from Spain that were determined to be caused by *D. immitis* based on radiological and serological evidence (96, 97, 98) were those of patients who had resided exclusively in regions where only *D. immitis* has been detected in canine populations. Nevertheless, the difference in the numbers of human cases of *D. repens* and *D. immitis* infections are unquestionable. This difference cannot be attributed solely to the easier detection and diagnosis of *D. repens* nodules and the missed, asymptomatic *D. immitis* pulmonary cases. In this respect, more accurate and complete epidemiological and clinical information should be obtained to ascertain the fact(s) to which this disparity can be attributed.

Diagnosis

Laboratory diagnosis. Heartworm disease in dogs is diagnosed by the detection and specific identification of microfilariae and by using tests for the detection of circulating adult worm antigens, available only for *D. immitis*. Microfilariae in the blood are usually detected in concentrated blood specimens by microscopy using the Knott test or other tests to concentrate microfilariae (435). However, given the variety of canine filariae, the detection of microfilariae alone does not give an accurate diagnosis, because although filarial species can be identified by an evaluation of cephalic and caudal morphologies, these features are often difficult to differentiate. Species can also be defined by the histochemical staining of anatomical regions with phosphatase activity (84, 338) and by the amplification of microfilaria DNA by PCR (130, 131). *D. immitis* microfilariae harbor two phosphatase activity zones near the anal and excretory pores, whereas *D. repens* has only one near the anal pore. Other canine filariae exhibit different, distinguishable patterns of phosphatase activity. In PCR-based identification assays, primers based on the sequence of a *D. immitis* cuticle antigen-encoding gene with multiple tandem repeats (342) and also based on a second, highly repetitive sequence that constitutes 3% of the *D. repens* genome (86) have been used. Recently, a duplex real-time PCR able to detect *D. immitis* and differentiate it from *D. repens* in dogs and mosquitoes (223) and a multiplex PCR for the simultaneous detection of filarioids in dogs (224) have been described. Highly specific and sensitive enzyme-linked immunosorbent assays (ELISAs) or immunochromatography-based assays that detect circulating antigens of adult *D. immitis* females are commercially available for the diagnosis of cardiopulmonary dirofilariasis (389, 435). Serological tests allow the detection of amicrofilaremic infections, which are not detectable by using the techniques described above. In most cases, the use of a combination of the above-mentioned techniques allows the accurate detection of dirofilariasis. A positive microfilaria test followed by a positive antigen test conclusively confirms an infection with *D. immitis*. If microfilaria testing is positive but antigenic testing is negative, the infection is caused by a species other than *D. immitis*, which can be determined by histochemical phosphatase

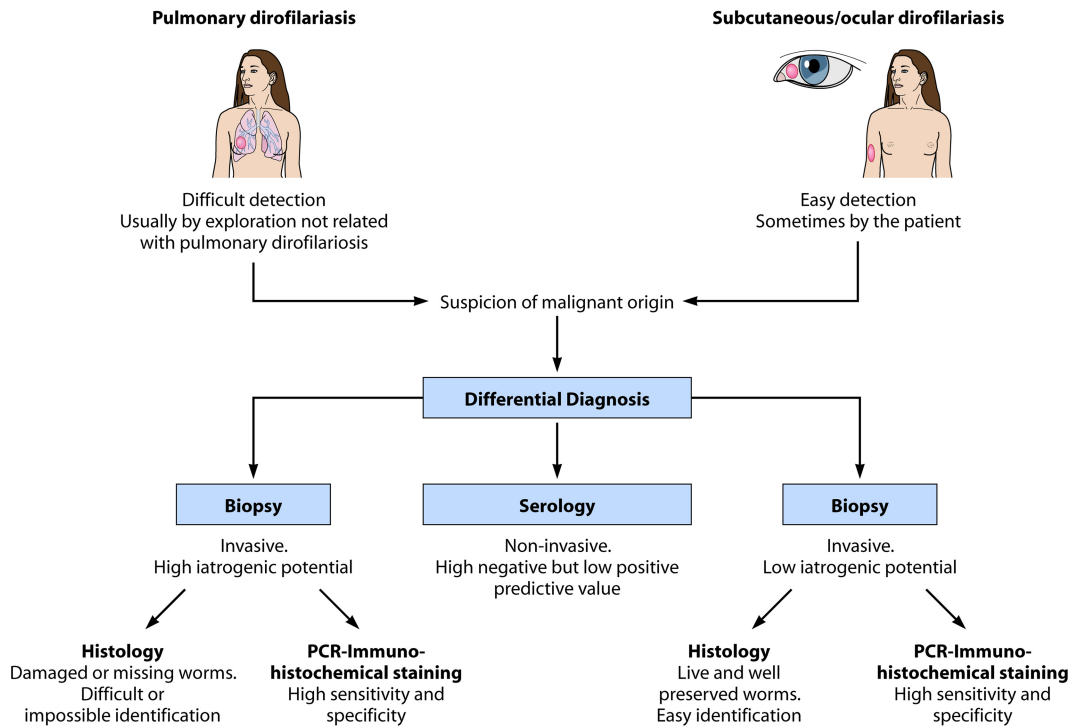

FIG 15 Management of human pulmonary and subcutaneous dirofilariasis.

testing or by PCR. This potential diagnostic alternative is also useful in cases where the infection is caused by very few female worms or when adult parasites have died by natural causes or by treatment with adulticides, which leaves only circulating microfilariae in the peripheral blood. Moreover, both the transplacental and transfusion-based transmissions of microfilariae lead to a positive microfilaria test with a negative antigen test. A positive antigen test without the detection of circulating microfilariae indicates an amicrofilaremic infection with *D. immitis*.

Feline cardiopulmonary dirofilariasis is seldom diagnosed due to its asymptomatic nature. When diagnosed, the erratic progression of many infections and the lack of microfilariae in most cases (261) make the use of combined diagnostic techniques to diagnose the disease necessary. Antigen detection, which is regarded as the gold standard for detection in dogs due to its sensitivity and specificity, does not yield the same benefits for cats (121). In feline dirofilariasis, infections by few adult and preadult worms are common, resulting in low concentrations of antigens that can occasionally be derived exclusively from male worms and are therefore undetectable by antigen testing. Consequently, antigen detection usually produces false-negative results and underestimates the number of feline infections (40). However, it is important to highlight the diagnostic utility of antigen detection when the parasite load consists of a single female worm. Another diagnostic procedure is antibody testing, which indicates the presence of specific anti-*D. immitis* antibodies in infected hosts. The immune response in feline cardiopulmonary dirofilariasis is generally strong after approximately 2 m.p.i., thereby enabling the early detection of single-worm infections (346, 348). In contrast to antigen-detecting tests, circulating antibody tests can overestimate the number of infected animals by yielding false-positive results (40). Post-mortem examinations of animals that previously yielded negative

results by antibody tests have illustrated that false-negative results also occur. Moreover, cats with cardiopulmonary dirofilariasis without clinical symptoms may be more likely to produce negative antibody tests (307). Despite these limitations, serological testing is still a highly useful tool and can be employed in combination with other techniques to increase diagnostic precision in cats.

In ferrets, due to transient microfilaremia, the detection of microfilariae is not a valid method of detection in most cases. Tests for the detection of circulating antigens become positive 1 month earlier than tests for detection in dogs, probably due to their higher concentrations in the small blood volume of this host (198, 406).

Diagnosis is the key point in the management of human dirofilariasis. Human pulmonary and subcutaneous/ocular dirofilariasis pose different diagnostic challenges (Fig. 15). In the case of subcutaneous nodules or an ocular localization of worms, it is usually the patient who first discovers the infection and requests medical attention. In contrast, pulmonary nodules are located deep within the body and are asymptomatic in a high percentage of cases, and only a fraction of lung nodules are accidentally identified during chest X-ray procedures (Fig. 13), which are generally performed for reasons unrelated to dirofilariasis (98). However, in both cases, when nodules are detected, a malignancy is usually suspected, which makes human dirofilariasis an essential component of the differential detection of subcutaneous and pulmonary nodules (391).

During the diagnostic process, two main issues must be addressed: adequate sample collection and the accurate identification of the causal agent. In the absence of microfilariae in the blood, detection is usually performed via biopsies that determine the presence of worms in nodules. This is an invasive procedure with a high iatrogenic potential, especially for pulmonary dirofi-

lariasis. After the biopsy is performed, successful worm identification depends on several factors. One potential problem that is highly relevant to pulmonary dirofilariasis is the degree of worm decomposition in nodules, which makes their identification more difficult. An additional issue of concern is the similar morphologies of the cuticles of various species (262). In addition, some key features that are considered for worm species identification, including cuticular ridge size, ridge numbers, and ridge-to-ridge distance, are highly variable at different body areas of the same worm and even within a single transverse section, thereby rendering these criteria unreliable for diagnosis (315). According to the authors of that study, the localization of worms with smooth cuticles in subcutaneous tissues poses problems of identification because all species of the genus *Dirofilaria*, especially those described to infect humans, have cuticular ridges, except *D. immitis* and *D. lutrae*. In this respect, and because *D. lutrae* has not been found in humans to date and the initial stages of *D. immitis* develop within subcutaneous tissues, subcutaneous worms with smooth cuticles are usually identified as *D. immitis*.

Molecular and immunological techniques are currently available as an alternative or complement to morphology-based diagnostic techniques. For cases in which parasites exhibit altered morphologies due to the host reaction, parasite detection by PCR is an invaluable technique due to its high sensitivity and specificity. Positive reactions are obtained with minimal quantities of parasite DNA, even from samples conserved in different fixatives (131). Immunohistochemical staining to confirm the existence of *Wolbachia* or its molecules in nodules can also be helpful, because a positive reaction indicates the prior presence of *Dirofilaria* (390). Nevertheless, none of these techniques preclude surgical intervention to obtain biological material from nodules.

Despite the small number of worms that are required to cause infection, humans demonstrate a strong antibody response. Therefore, serology is used as a complementary technique to invasive methods. Different antigen complexes have been used to detect antibodies and diagnose human dirofilariasis (372, 395). ELISAs have been refined with *D. immitis* somatic antigen (DiSA) and excretory antigen (DiE/S) from adult worms, which can be relatively easily obtained. Nevertheless, those crude antigens can cross-react among different *Dirofilaria* species and with other parasitic helminths of humans, primarily *Toxocara canis* (agent of visceral larva migrans) (395). This problem of specificity can be resolved by using epitopes from polypeptide sequences found in antigen complexes with previously demonstrated specificity for *D. immitis* or *D. repens* (336, 397). The gene encoding Di35, a 35-kDa protein previously identified and characterized in its native state by Philipp and Davis (340), has already been cloned and produced as a recombinant antigen (405). When used in an ELISA, this recombinant protein demonstrated high sensitivity and specificity for human pulmonary dirofilariasis in studies of sera from patients with tropical filariasis. A group of molecules in the 22-kDa range (known as Di22) proved to be an excellent marker for pulmonary dirofilariasis (335) and has been used successfully in the diagnosis of clinical cases by Western blotting. In ELISAs, this protein exhibits 100% sensitivity and 90% specificity, with positive and negative predictive values of 75% and 100%, respectively (336). However, given the low pretest probability, positive results in serological studies need to be supplemented with other data, such as radiography, medical history, and region of residence, before any invasive diagnostic measures are initiated (302). With

respect to *D. repens*, many specific polypeptides have been identified in the range of 26 to 40 kDa. These molecules allow discrimination not only between subcutaneous dirofilariasis and other parasitic or nonparasitic diseases but also between clinical cases and infections without subcutaneous or ocular changes (397). Finally, there is a good correlation between PCR-based and serology-based results, as evidenced by a study of eight cases with subcutaneous nodules or ocular localization that were analyzed in parallel by using molecular techniques, ELISA, and Western blotting (78).

Clinical diagnosis. Visual assessments, such as chest X ray, echocardiography, and electrocardiography, provide insights into the clinical status of each individual patient. A chest X ray provides evidence of pulmonary artery enlargement (Fig. 10A), lung parenchymal changes, and right heart cardiomegaly in advanced stages of canine dirofilariasis (435, 443). This technique also allows the confirmation of the presence of pleural effusions (351), although it cannot be used to assess the parasite load (436). Using echocardiography, clinicians can visualize parasites, which are seen as two parallel hyperechoic lines in the main pulmonary artery, left and right interlobe branches, or right heart atrium and ventricle (26, 276). Doppler echocardiography enables the precise determination of the presence and severity of pulmonary hypertension. Echocardiography must be considered in cases in which clinical and radiographic features suggest a severe infection, because they provide data on the stage of the disease and the parasite load, which are key factors in the choice of appropriate therapy (435). For diseased dogs in terminal stages that exhibit severe enlargement of the right atrium, electrocardiography can reveal alterations in both the electrical axis and rhythm (deviations to the right side of the axis and atrial fibrillation) (435).

Several molecules released into the blood following cell damage in capillaries and myocardial tissue (311), inadequate perfusion (56), or lysis of thrombi (153) can serve as early markers for cardiovascular ailments and thereby assist in the treatment decision-making process (56, 298). Levels of troponins T and I, myoglobin, and D-dimer in dogs with heartworm disease have recently been studied (80). The preliminary results obtained indicate the feasibility of the use of troponin I and myoglobin as markers of cardiac damage and of D-dimer as a confirmatory tool for the diagnosis of pulmonary thromboembolism in dogs (80).

In feline cardiopulmonary dirofilariasis, a chest X ray allows a presumptive diagnosis and the evaluation of the severity of the infection based on characteristic changes of arteries and the lung parenchyma (Fig. 10B). Experimentally infected animals present with radiographic alterations 6 months after inoculation with infectious larvae (231). The presence of interstitial pulmonary patterning and radiodense zones in the lung parenchyma with enlargement, blunting, and tortuosity of one (usually the right) or both caudal pulmonary arteries must be regarded as suggestive of cardiopulmonary dirofilariasis in cats (18). Alterations in the cardiac silhouette are rare. It is also worth noting that radiographic profiles look normal in some cases despite the infection, and alterations in radiographic profiles may be transient (384), resulting in an erroneous diagnosis. Infections produced by a single parasite can also induce alterations that are not visible by radiography (437). Thus, it is essential that clinicians consider the advantages and limitations of each diagnostic technique and use all of the resources that they have at their disposal to reach an unequivocal diagnosis.

Echocardiography allows detection when filariae are located in anatomical regions accessible to ultrasound, such as the right heart chambers, main pulmonary artery, proximal tracts of the right and left pulmonary arteries, and the distal portion of the caudal vena cava (277). The dimensions of adult filariae are significant compared to those of the pulmonary arteries of cats, facilitating their identification (26, 71, 439). Finally, necropsy is recommended for suspected cases in which death preceded diagnosis or for those cases in which cardiopulmonary dirofilariasis cannot be excluded despite a negative diagnosis. In addition to the predictable anatomical locations, other regions should be examined to exclude the presence of filariae in ectopic sites, including the systemic arterial circuit, body cavity, and brain and spinal cord, in cases with neurological symptoms.

Radiographic changes in ferrets typically consist of cardiomegaly and severe pleural effusion (198, 406). Ultrasound can detect adult worms 5 months postinfection, 1 1/2 months earlier than in cats (384).

Treatment and Prevention

Heartworm disease treatment in dogs is complex and frequently risky due to the side effects of the massive destruction of worms in the bloodstream. Therefore, it is necessary to choose an appropriate therapeutic strategy, and it may be best to withhold treatment in some cases.

Before treatment, the individual situation of each animal must be evaluated, considering factors such as parasite load, age, and size. Other concomitant risk factors are the severity of pulmonary disease and the restrictions on physical activity that the dog can realistically endure (122, 438). Based on all of these factors, the animal's risk of thromboembolic complications and the presence of VCS can be determined. Dogs in the low-risk group exhibit a low parasite load, the absence of lung parenchyma and/or capillary lesions, normal clinical symptomatology and chest X ray, low levels of circulating antigens or negative microfilaremic antigen tests, negative parasite tests by echocardiography, the absence of concomitant ailments, and the ability to limit physical activity. Dogs with one or more of the following conditions must be included in the high-risk group for thromboembolic complications: symptoms related to the disease (coughing, exercise intolerance, and ascites), abnormal chest X ray, high levels of circulating antigens, visualization of parasites by echocardiography, concomitant ailments, or the impossibility of limiting physical activity (435).

Supportive therapy is indicated for dogs with signs of cardiopulmonary dirofilariasis for which causal therapy is not recommended or for dogs before receiving adulticide or surgical therapy. This therapeutic approach includes the administration of drugs and/or the restriction of physical activity by crating (119). Corticosteroid use, such as prednisone at 1 mg/kg of body weight daily for 4 to 5 days, can control pulmonary inflammation and thromboembolic phenomena. Diuretics can be used to reduce pulmonary edema and pleural effusion when congestive heart failure is present, and digoxin is administered exclusively to control atrial fibrillation in severe cases. Oxygen therapy is advised when the animal exhibits respiratory difficulties.

Treatment with adulticides must be performed exclusively with melarsomine hydrochloride. The standard protocol dictates the administration of two intramuscular injections every 24 h in doses of 2.5 mg/kg. This two-injection protocol kills only about 90% of the adult worms. The three-dose alternate protocol (a single dose

followed by two injections, which are administered at least 30 days after the initial injection and 24 h apart) kills 98% of worms; besides, the first single dose of melarsomine eliminates 90% of male parasites and 10% of females, leading to a safe 50% reduction in the overall parasite load and thereby lessening the chance for embolic complications and allowing the recovery of the organism prior to the next 2-dose regimen, which will eliminate the rest of the adult worms (7). Adulticide therapy unavoidably leads to the development of pulmonary thromboembolism, especially in cases with high systemic levels of dead parasites. The risk of this condition can be reduced by restricting physical activity for 30 to 40 days following adulticide treatment and by administering heparin and glucocorticoids when necessary (433). It is known that some macrocyclic lactones have adulticide potential (259). Ivermectin has a partial adulticide effect if administered at a dose of 6 to 12 mg/kg of body weight monthly for 16 months, and the efficiency can reach 100% if treatment is extended to 30 months (259). Nevertheless, macrocyclic lactone administration is not recommended as the therapy of choice because the adulticide effect requires an extremely long treatment period. Throughout this period, the disease continues to progress, leading to damage to the dog's health and, potentially, the development of thrombi, which can occur unpredictably. Indeed, some researchers have observed that the health of animals treated with ivermectin for 24 months can worsen (438). Surgical therapy is performed on dogs with VCS using flexible alligator forceps introduced via the jugular vein. This instrument, guided with the aid of a fluoroscope, reaches into the right cardiac cavity and the pulmonary artery down to its lobar branches to extract the infective worms (187). The intraoperative mortality risk is very low, and survival and recovery rates are positively correlated with the number of parasites removed. Unlike adulticide treatments, the surgical extraction of filariae can potentially avoid the risk of the formation of a pulmonary thromboembolism (297).

Considering the severity of the disease and the difficulty and risks of therapy in infected dogs, prophylaxis is very important. The prophylactic treatment of choice in terms of safety and efficacy consists of the administration of macrocyclic lactones such as ivermectin, milbemycin oxime, moxidectin, or selamectin (205, 260, 268). Prophylaxis must start 1 month prior to the transmission period and finish 1 month after this period ends. In zones of endemicity or in regions where the climate allows transmission throughout the year, the continuous annual administration of prophylaxis is recommended. The above-mentioned drugs do not prevent the inoculation of larvae, but they do impede larval development. Testing for microfilaremia and circulating antigens is necessary in dogs undergoing chemoprophylaxis for the first time, in dogs over 1 year old without prior medical history, and at the beginning and end of each season in animals receiving routinely scheduled chemoprophylaxis (146). In addition, the American Heartworm Society recommends that animals receiving ongoing continuous chemoprophylaxis be tested once per year. Currently, researchers are debating whether the possible loss of efficacy of macrocyclic lactones is due to the development of resistance (57) or the improper use of the drug during treatment.

The prevention of patent infections by *D. repens* with macrocyclic lactones is questionable, and to date, only continuous-release moxidectin microspheres have demonstrated full efficacy in experimental studies (152).

The characteristics of feline cardiopulmonary dirofilariasis

complicate the diagnosis and assessment of the clinical status in many cases, hampering the selection of a treatment regimen. If the cat does not exhibit symptoms despite the presence of other evidence of dirofilariasis, adulticide treatment should be avoided, because cats can heal spontaneously. In such cases, examination of the patient at 6- to 12-month intervals, including repeated antigen and antibody detection and chest X ray, is recommended (307).

Adulticide therapy as performed on dogs (by the administration of melarsomine dihydrochloride) is not used on cats due to the elevated risk of pulmonary thromboembolism and potential anaphylactic-like reactions caused by the simultaneous death of the infecting parasites and the low therapeutic index of this product in cats. Thus, adulticide therapy is considered a treatment of last resort for cats in stable condition that present with clinical signs that a corticosteroid-based therapy cannot control. In addition, although feline infections are caused by a limited number of worms, the small volume of the right heart chambers and pulmonary arterial circuit favors the unexpected appearance of severe cardiopulmonary decompensation during the death of the adult worms, which can have serious and potentially fatal consequences. The literature on melarsomine-based therapy in cats is very limited to date. Preliminary data suggest that melarsomine is toxic to cats, even at dosages as low as 3.5 mg/kg of body weight (159, 267). Some studies reported 36% to 86% reductions in filariae depending on the dosage protocol (229, 238). For similar reasons, alternative treatments used on dogs, such as those based on 2-year ivermectin administration schedules, should also be excluded (435). Monthly ivermectin treatment by oral administration for 2 years at a dose of 24 µg/kg of body weight was shown to reduce the parasite load by 65% compared to that of untreated cats (169). Because most infected cats experience low parasite loads, the issue is not only the parasitic mass but also anaphylactic reactions that follow the death of the worms. This issue most likely occurs with ivermectin treatment as well, with the intensities of these potential reactions being unpredictable.

Surgical therapies are highly dangerous in cats, given the reduced dimensions of the feline jugular veins, which do not allow parasite retrieval from the right heart chambers without tissue damage in most cases. The accidental rupture of adult worms during surgical intervention due to these limitations may lead to the release of parasite products and anaphylactic shock, followed by death.

Due to the above-mentioned limitations of therapy, cats with symptoms of dirofilariasis should receive only corticosteroid-based supportive therapy to control the signs and symptoms of the infection while awaiting the completion of the parasite life cycle and spontaneous healing (439). The regression of radiographic signs and conversion to negative antigen test results are evidence of the spontaneous regression of the infection (307).

The administration of decreasing dosages of prednisone is usually effective in symptomatic and asymptomatic infected cats that exhibit radiographic evidence of disease and when antigen and/or antibody tests are positive. An initial daily dosage of 1 to 2 mg/kg of body weight every 12 to 24 h is recommended, gradually decreasing to 0.5 mg/kg every 2 days for 2 weeks, followed by observation with no treatment for an additional 2 weeks. At this point, the effect of treatment must be evaluated clinically and via chest X ray. This treatment regimen should be repeated in cats with recurring clinical signs (15).

Cats that exhibit acute signs must be stabilized quickly with the

appropriate supportive therapy to prevent shock. Depending on the particular circumstances, intravenous corticosteroids, electrolyte-balanced solutions, bronchial dilators, and oxygen can be applied. Diuretics are contraindicated, even for infected cats with severe interstitial or alveolar patterns. Aspirin and other non-steroidal anti-inflammatory drugs (NSAIDs) have not produced demonstrable benefits and can actually exacerbate lung parenchymal disease (15).

Monthly chemoprophylaxis is the only effective option for cats that reside in regions where canine dirofilariasis is endemic (52). Even cats that live exclusively indoors, according to their owners, are at risk for *D. immitis* infection. There are various medications for prophylaxis. Monthly oral doses of ivermectin or milbemycinolime, topical selamectin, or moxidectin with the addition of imidacloprid are highly effective and safe for routine use (261). These drugs must be administered to all cats living in regions of endemicity during the entire transmission period of the disease, beginning at 8 weeks of age. Monthly dosages of preventive drugs are as follows: 24 µg/kg of body weight of ivermectin, 2 mg/kg of milbemycinolime, 1 mg/kg of moxidectin, and 6 to 12 mg/kg of selamectin. The administration of these drugs to cats does not prevent antibody seropositivity. However, the use of preventive drugs does have certain advantages, including complementary activity against some intestinal parasites and, in the case of topical treatments, against ectoparasites. Annual administration is simple for owners and demonstrates retroactive efficacy as a safeguard against a missed monthly dose. As for dogs, prior diagnostic testing to rule out potential ongoing infections is recommended (146).

Regarding the treatment of ferrets, due to posttreatment thromboembolism with low survival rates, adulticide therapy is not an acceptable alternative in most cases (434). The best option for clinical management is prophylaxis with macrocyclic lactones (ivermectin, selamectin, or imidacloprid-moxidectin), which in various doses and with different routes of application have high therapeutic success rates (261, 434). More information can be found in several extensive reviews of heartworm disease in ferrets (258, 259, 261, 434).

Chemotherapy is not recommended for human dirofilariasis. When treated, surgery is usually used, in most cases due to the suspicion of a malignant origin of the nodule or the presence of worms in ocular locations. The removal of subcutaneous nodules or worms from the ocular conjunctiva is a simple procedure, but surgical intervention is much more complex for pulmonary, ocular, retro-ocular, or other internal locations (138, 208, 317). This intervention could be avoided in many cases of a lung location; thus, the most important point in the management of human dirofilariasis is its differentiation from other causes of nodules susceptible to being removed by surgery (391).

***Wolbachia* as a Therapeutic Target**

The symbiotic relationship between *Wolbachia* and various species of filariae, including *D. immitis* and *D. repens*, has provided promising new options for the treatment of filariasis using *Wolbachia* as a therapeutic target (422). The objective of these strategies is to block filarial development (29) and decrease or eliminate the secondary reactions that are derived from bacterial elimination by the host organism when worms are destroyed by filaricides (216). Symbiotic *Wolbachia* bacteria are susceptible to tetracyclines, a finding which has inspired research on the effects of these antibi-

otics, alone or in combination with other drugs, on human and animal filariae (180, 261). Various studies using diverse experimental models, drugs, and treatment regimens have obtained significant, although somewhat discordant, results. Initial studies reported that tetracycline blocked the intrauterine development of *Brugia pahangi* and *D. immitis* microfilariae (29), dramatically depleting the *Wolbachia* population in filariae when applied for 2 weeks prior to the L4-to-L5 molting of *B. pahangi* in the Mongolian gerbil (*Meriones unguiculatus*) model, although a regrowth of bacterial populations was observed after 160 days (82). In contrast, Chirgwin et al. (90) did not find any changes in molting in the same model following tetracycline treatment, although the parasite load decreased after treatment. In BALB/c mice infected with *Litomosoides sigmodontis* and treated with rifampin alone or with doxycycline for 14 days, the elimination of *Wolbachia* from worms and the inhibition of development and embryogenesis were shown, and few worms survived after treatment (446). Microfilaricide and adulticide activity (163) and the total elimination of microfilariae for at least 4 months were found when tetracycline treatment was followed by the administration of acaciasides (*Acacia auriculiiformis*-derived saponins) (104). The effects of antibiotic treatment on *D. immitis*-infected dogs have also been studied. Doxycycline in combination with ivermectin or ivermectin plus melarsomine lowered the incidence of inflammatory pulmonary lesions and thrombi compared with controls treated with either doxycycline or melarsomine alone (213, 261). Other studies have shown that interfering with dirofilarial transmission using antibiotics is feasible (261, 363). Recently, research has focused on the potential mechanisms involved in the decreased production of microfilariae following *Wolbachia* depletion in filarial tissues after treatment with antibiotics (222). Those studies showed that the elimination of *Wolbachia* induces the extensive apoptosis of germ cells in adults and of somatic cells in embryos, microfilariae, and L4 larvae but not in hypodermal cords, suggesting that symbiotic bacteria regulate apoptosis in the nematodes that host them. Nevertheless, further research on the long-term administration of medications and the likelihood of *Wolbachia* population regrowth is needed to ascertain the efficacy of antibiotic treatment against dirofilariasis. The American Heartworm Society nonetheless recommends doxycycline therapy due to its beneficial effects. Research exploring the possibility of the administration of novel antibiotics and the identification of relevant genes and enzymes involved in *Wolbachia* physiology may reveal new targets for future clinical trials (180, 414).

THE HOST-PARASITE RELATIONSHIP IN DIROFILARIASIS

The host-parasite relationship in dirofilariasis is complex due mainly to (i) the capacity of *D. immitis* and *D. repens* to infect different hosts in which parasites achieve different levels of development and give rise to different pathologies and (ii) the presence of *Wolbachia* symbiotic bacteria in both the larvae and adult worms of both of the above-mentioned species, with hosts with dirofilariasis being exposed to antigens from both the nematodes and the bacteria (393). The types of responses induced by the two antigenic sets and the predominance of one over the other are related to the survival or death of the parasite and to the inflammatory response typically found in cases of dirofilariasis (390).

Immune Response: Basic Facts

Before the discovery of *Wolbachia* and prior to considerations of the consequences of the presence of these bacteria, exceptional work that answered some important questions about the host-parasite relationship in dirofilariasis was performed with canine hosts and experimental models. Some of those data and conclusions were compatible with those obtained later, in which the existence of symbiotic bacteria represents a fundamental element of the research design. The immune response against *D. immitis* infections shows apparently contradictory data for dogs. The development from infective larvae to adult worms and the chronic nature of most of these infections seem to suggest a scarce efficiency of the immune response and the ability of the parasite to avoid the host's control mechanisms by reducing its immunogenicity or by inducing a state of immunotolerance in the host. However, it is generally accepted that the host is often able to control the worm burden and maintain it within limits compatible with its own survival, destroying most of the larvae acquired from reinfections (389). Different antibody isotypes (IgM, IgG, and IgE) against every developmental stage of the parasite are found, with the highest levels of antibodies being found in microfilaremic infections (109, 145, 166–168, 272, 415). It has been postulated that antibody-mediated mechanisms are efficient in the elimination of microfilariae, with both IgM and IgG mediating neutrophil adhesion to the surface of microfilariae. This has lethal cytotoxic effects on larvae (447) yet is ineffective against adult worms. In chronic infections, a progressive suppression of cellular immunity is observed, with antibody responses being preserved (167, 449).

An increase in antibody responses after treatment with adulticides has been reported (416), and the subsequent massive antigen release after treatment correlates with increasing immunopathogenic responses (111). Currently, there is evidence that dead adult worms and microfilariae release *Wolbachia* symbiotic bacteria into the blood, which then interact with host tissues. IgG antibodies specific for the dominant *Wolbachia* surface protein (WSP) have been detected in the blood and urine of dogs with various clinical presentations of dirofilariasis (216, 288), in naturally and experimentally infected cats (38, 289), and in humans diagnosed with pulmonary and subcutaneous dirofilariasis (162, 396). In addition, immunohistochemical staining with polyclonal antibodies against WSP has revealed the presence of *Wolbachia* in multiple tissues and immune cells of dogs with heartworm disease (215, 216, 288). Likewise, individuals with *D. repens* subcutaneous dirofilariasis exhibited a strong anti-WSP IgG response and positive immunohistochemical staining for WSP in granuloma inflammatory cells (162).

Both the Presence of Microfilariae and the Clinical Status of *Dirofilaria*-Infected Hosts Influence the Intensity of the Antibody Response

As mentioned above, various experimental studies indicated that a strong antibody response against microfilariae occurs in dogs infected with *D. immitis*. Both anti-*D. immitis* and anti-*Wolbachia* IgG levels are significantly higher in microfilaremic dogs than in dogs with amicrofilaremic infections (167, 255, 292).

Researchers have also assessed differences in antibody levels and their association with the clinical status of the infected host. There have been reports describing amicrofilaremic dogs with massive

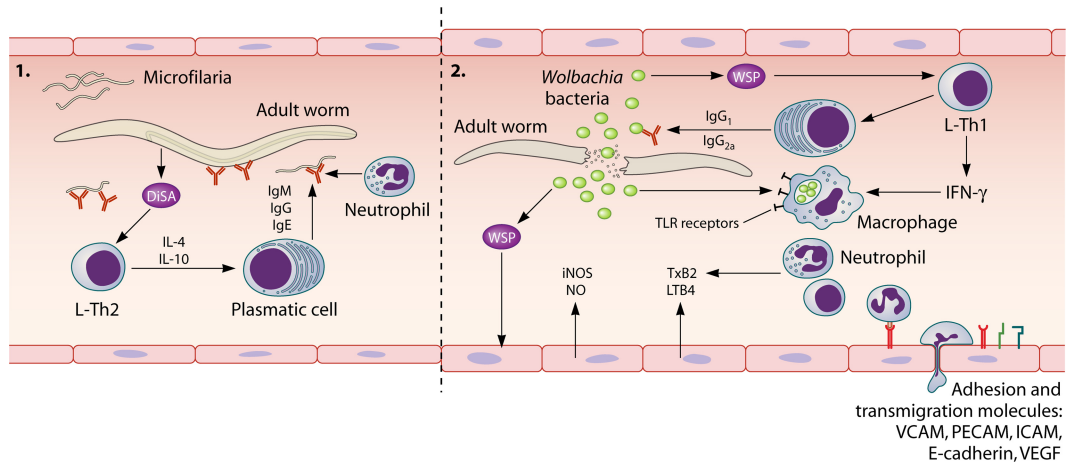

FIG 16 Predicted immune events occurring during *D. immitis* infections. A dual (Th2/Th1) host immune response is shown. (1) The Th2-type anti-inflammatory response is stimulated by *D. immitis* antigens and the presence of microfilariae. The expression levels of IL-4 and IL-10 are increased, and antibodies related to the Th2-type response arise: IgG1 (dogs) or IgE (humans). (2) The Th1-type proinflammatory response is stimulated by *Wolbachia* bacteria released from dying worms. The *Wolbachia* surface protein (WSP) stimulates the expression of IFN- γ interacting with monocytes (probably through Toll-like receptors [TLR]) and inhibits their apoptosis. *Wolbachia* also stimulates the production of the Th1-type antibody response and the expression of proinflammatory mediators by vascular endothelial cells. Endothelial cells also increase the expression levels of adhesion/transmigration molecules (intercellular adhesion molecule [ICAM], platelet endothelial cell adhesion molecule [PECAM], and migration vascular cell adhesion molecule [VCAM]) and cellular proliferation molecules (E-cadherin and vascular endothelial growth factor [VEGF]). Some of these stimuli are also triggered by *D. immitis* somatic antigen (DiSA).

pulmonary thromboembolisms that exhibited stronger anti-*D. immitis* and anti-*Wolbachia* IgG antibody responses than those of asymptomatic amicrofilaremic dogs (390). Among dogs with glomerulonephritis and proteinuria linked to dirofilariasis, higher levels of anti-WSP IgG antibodies were detected in the urine of microfilaremic animals than in amicrofilaremic animals (288).

A strong IgG response against *D. immitis* and *Wolbachia* in cats with heartworm disease is also elicited (38, 346). In cats experimentally infected with L3 larvae, a moderate and short-term IgG response against L3 antigens develops at 0 to 2 m.p.i. (347), whereas IgG production in response to adult worm antigens is detected from 2 m.p.i. until 6 m.p.i. In cats treated with ivermectin at 30 d.p.i., anti-*D. immitis* IgG levels decreased after the elimination of larvae (from 45 d.p.i. onward), whereas anti-*Wolbachia* IgG levels continued to increase, consistent with the depletion of larvae and the release of *Wolbachia* into the host's body (346). Human patients diagnosed with pulmonary dirofilariasis exhibit IgG or IgM responses against somatic and E/S antigens of adult *D. immitis* worms (395), whereas IgE antibodies predominate in asymptomatic individuals (129, 374). Significantly, high levels of anti-WSP IgG have consistently been detected in patients with pulmonary dirofilariasis but not in asymptomatic seropositive individuals (396) or in patients with *D. repens*-associated subcutaneous dirofilariasis (162). All of these data suggest that the antibody response is linked to both the parasitological status and the clinical status of the host (216).

Immunopathogenic Mechanisms in Dirofilariasis

An analysis of immune responses in BALB/c mice immunized with antigenic extracts from *D. immitis* adult worms (DiSA), which simulate the death of worms in the pulmonary arteries, revealed a dual Th1/Th2 response at both the cytokine and antibody levels (Fig. 16). The Th2 response was directed mainly against *D. immitis* antigens, whereas the Th1 response was stimulated by *Wolbachia* (256). This polarization of the immune re-

sponse has also been shown for natural infections. A Th2 response characterized by high levels of interleukin 4 (IL-4) and IL-10 mRNAs and IgG1 production predominates in microfilaremic canine infections. On the other hand, a Th1 response characterized by a lack of IL-10 expression and elevated levels of expression of inducible nitric oxide (NO) synthase (iNOS) and IgG2 production occurs in amicrofilaremic canine infections (287). IL-10 expression is related to hyporesponsiveness in lymphatic filariasis (248, 316, 350), and the lack of a cellular response in helminth infections has been associated with Th3/TR1 cell types that produce the anti-inflammatory cytokines IL-10 and transforming growth factor beta (TGF- β) (125). These data suggest that, as for other filariases, circulating microfilariae in dirofilariasis can induce an immune bias toward nonresponsiveness (Th2) in dogs with heartworm disease, allowing adult worms to survive over the long term (292). Inflammation is a main and frequent consequence of dirofilariasis (324, 328, 390, 423). Many data confirm the link between *Wolbachia* and inflammation when adult worms die. Most patients diagnosed with pulmonary dirofilariasis demonstrate an exclusively IgG1-based (Th1) proinflammatory response to WSP (390, 396), whereas individuals exposed to *D. immitis* without pulmonary nodules exhibit a predominantly IgE-based (Th2) response (129, 344) that is specifically stimulated by both a galectin and an aldolase from the parasite but not by *Wolbachia* (344). In agreement with these data, the immunization of BALB/c mice with recombinant WSP induced the expression of iNOS and gamma interferon (IFN- γ) mRNA and the production of NO and IgG2a (Th1), which are related to macrophage-mediated proinflammatory responses (55, 287). Macrophages play a role in the activation and regulation of this innate response and link the innate and adaptive responses (421). Macrophages and neutrophils are present in canine *D. immitis* infections (216) and in cases of human dirofilariasis, and both cell types have been described to be the most abundant cell types in pulmonary and

subcutaneous nodules (328, 388). Together with neutrophils, the key role of macrophages in the inflammation associated with onchocerciasis and lymphatic filariasis has been demonstrated (61, 421). In this respect, some studies indicated that WSP induces the chemotaxis of neutrophils (37) and can inhibit their apoptosis *in vitro*, which could contribute to the extension of the inflammatory state (36). Moreover, the presence of *Wolbachia* or of its molecules in the cytoplasm of leukocytes of dogs and humans with cardiopulmonary or subcutaneous dirofilariasis has been shown by immunohistochemistry (162, 216) (see Fig. S3 in the supplemental material). Some other observations, such as the downregulation of intravascular pulmonary macrophages in cats with live worms, in contrast to the upregulation of macrophages in those with dead worms, link the release of *Wolbachia* antigens to the presence of proinflammatory macrophages (118). Interactions between *Wolbachia* molecules and macrophages occurring through the Toll-like receptor (TLR) family (TLR2, TLR4, or TLR6) have been shown in cases of onchocerciasis and filariasis (60, 429). These findings suggest that *Wolbachia* interacts with macrophages via the same receptors as those for lipopolysaccharides (LPSs), which are molecules that are usually involved in bacterium-driven inflammation (421) and that *Wolbachia* does not possess (454).

Other data that demonstrate the participation of *Wolbachia* in inflammation during dirofilariasis have been gathered by analyzing eicosanoid production during natural infections with *D. immitis*. Eicosanoids are lipid mediators derived from arachidonic acid that intervene in the regulation of inflammatory processes and modulate interactions between blood cells and endothelial cells (241). In experimental feline infections, both thromboxane B2 (TxB2), which stimulates vasoconstriction, platelet aggregation, and the proinflammatory Th1 response, and leukotriene B4 (LTB4), which is active in chemotactic and leukocyte activation (369), reach their maximal levels at 180 d.p.i., when inflammatory and obstructive reactions begin as preadult worms reach the pulmonary arteries (295). TxB2 is present at high levels in both feline and canine chronic infections and in human patients with pulmonary dirofilariasis but not in exposed asymptomatic individuals. In all cases, the presence of TxB2 correlates with elevated levels of anti-WSP IgG (291, 293, 295). In this respect, a considerable increase in intravascular TxB2 levels during septic shock has been demonstrated (27). All of these studies suggested that TxB2 production during dirofilariasis may be associated with the release of *Wolbachia* upon parasite damage and death.

As mentioned above, the vascular endothelium is altered during *D. immitis* infection, undergoing inflammation and endothelial cell disorganization (394). Vascular endothelial cell cultures stimulated with WSP exhibit significant increases in the expression levels of enzymes responsible for eicosanoid synthesis (cyclooxygenase 2 [COX2] and 5-lipoxygenase [LO]) and of TxB2 and LTB4 (296, 394), which suggests that symbiotic bacteria stimulate proinflammatory eicosanoid production in the vascular endothelium. In endothelial cells activated by *Wolbachia* antigens, increased expression levels of molecules associated with leukocyte adhesion and migration, including vascular cell adhesion molecule (VCAM), intercellular adhesion molecule (ICAM), and platelet endothelial cell adhesion molecule (PECAM); cell proliferation (E-cadherin and vascular endothelial growth factor [VEGF]); iNOS; and endothelial nitric oxide synthase (eNOS) have also been shown. Nevertheless, the facts that many of these molecules are also produced by endothelial cell cultures treated

with DiSA (394) and that filariae such as *Loa loa* that lack *Wolbachia* also induce inflammation suggest that *Wolbachia* itself is only partially responsible for the inflammatory responses triggered by filariasis and that parasite molecules may also participate in this process.

Pathogenic Mechanisms Unrelated to the Immune Response

The concept that filariae show pathogenic mechanisms mediated by adult worms that affect endothelial cells was formulated by a multidisciplinary research team at Michigan State University in the 1980s and 1990s. Such mechanisms are thought to be due to excretions by filariae that alter the physiological functions of endothelial cells but not of arterial smooth muscle cells, thereby altering the capacity of the vascular wall to contract and relax. Those authors also suggested that the derived altered dilation of major arteries could explain, at least in part, the inability of dogs infected with *D. immitis* to adapt to circulatory demands during physical exertion (193). Data obtained by these and other researchers in multiple studies support this hypothesis. In healthy dogs, femoral artery stimulation by acetylcholine treatment produces increased guanylate cyclase levels in vascular smooth muscle cells and results in relaxation due to a non-prostaglandin-derived factor released by vascular endothelial cells. In contrast, in *D. immitis*-infected dogs, these relaxation mechanisms in response to acetylcholine differ, since at least two relaxation factors derived from endothelial cells are seemingly involved in the process. The most important factor is a prostaglandin synthesized through the cyclooxygenase pathway, and the second factor functions via vascular smooth muscle GMP (cyclic GMP [cGMP]). These results suggest that *D. immitis* secretes pharmacologically active factors that can alter endothelial cell function (193). Later studies provided evidence that products of the cyclooxygenase pathway in filariae, such as prostaglandin D2 (PGD2), induce the depression of endothelium-dependent relaxation at low, but not at high, acetylcholine concentrations (192). Changes observed for the arterial wall *in vivo* are short-lived and are completely dependent upon the presence of high concentrations of molecules released by female parasites (425). Endothelial cell-dependent relaxation was analyzed with and without inhibitors of NO synthase, cyclooxygenase, and guanylate cyclase. Responses to vasoconstrictive agents such as methacholine, substance P, and A-23187 were suppressed in the pulmonary arteries of dogs with dirofilariasis compared with healthy controls, indicating that behavioral changes in endothelial cells, but not smooth muscle cells, contribute to vessel relaxation. It has also been shown that histamine, which causes vasoconstriction in healthy dogs, induced vasodilation in the arteries of dirofilariasis-infected dogs, which switched to vasoconstriction when arterial endothelial cells were eliminated (194). More recently, Kitoh et al. (202) identified specific molecules in adult somatic antigens of *D. immitis* responsible for the shock induced by *D. immitis* products. One of the identified molecules led to vasoconstriction through a direct action on the smooth muscle in the vascular wall, and a second one induced vasodilation as a consequence of NO production by endothelial cells. All of these data are consistent with the hypothesis that the interaction of *D. immitis* products with vascular endothelial cells causes alterations in the arterial dilation response in dogs with heartworm disease.

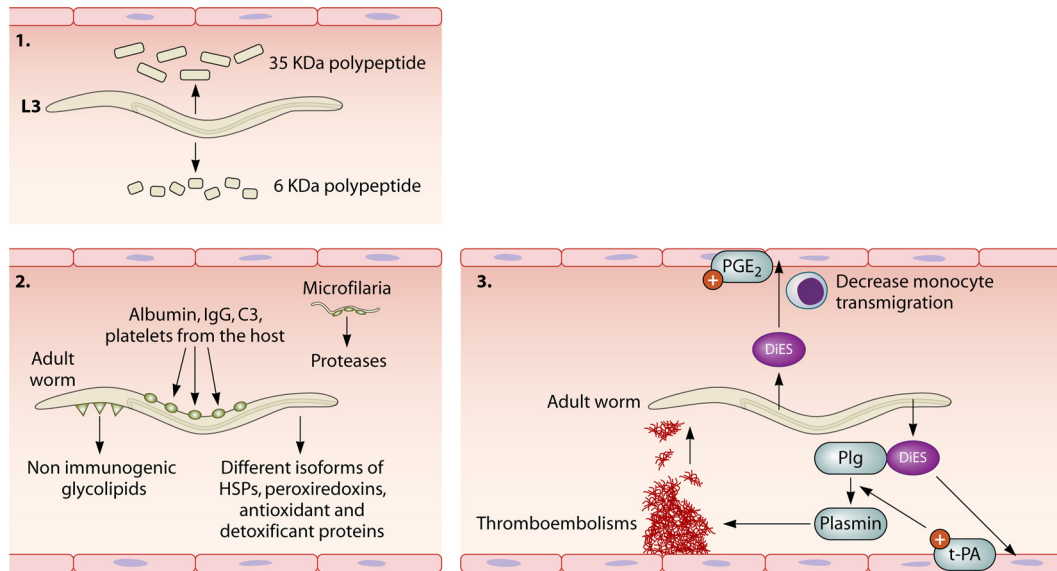

FIG 17 Mechanisms of survival and immune evasion in *D. immitis*. (1) Short-term immune evasion by L3 larvae. Infective larvae avoid the host immune response, releasing large amounts of two surface antigens, of 6 and 35 kDa. (2) Long-term immune evasion. Preadult/adult worms mask their surface, adsorbing different host molecules and cells. They have surface nonimmunogenic glycolipids and many isoforms of heat shock proteins (HSPs) and detoxificant enzymes that eliminate toxic products synthesized by macrophages and neutrophils. Microfilariae have surface proteases that digest host antibodies. (3) Modulation of the vascular environment. Live adult worms release metabolic products (E/S antigens) that stimulate anti-inflammatory prostaglandin E₂ (PGE₂) eicosanoid and decrease monocyte transmigration. Additionally, E/S antigens bind plasminogen and activate plasmin to eliminate thromboembolisms in the presence of the tissue plasminogen activator (t-PA), whose expression is also stimulated by E/S antigens in vascular endothelial cells. DiES, *D. immitis* excretory/secretory products; PLG, plasminogen.

Parasite Survival Mechanisms

Because many of the threats to the survival of *D. immitis* worms are of immunological origin and are derived from the degradation of the vascular environment, the parasite must trigger mechanisms to both evade immunity and retard arterial damage. Existing data demonstrate that *D. immitis* deploys several different immune evasion strategies in each of its developmental stages (Fig. 17) (389). Both *in vivo* and *in vitro* evidences indicate that L3 larvae, quickly transforming to L4 larvae, eliminate between 10% and 20% of their surface antigens, constituted primarily of two molecules of 35 kDa and 6 kDa. These antigens are not replenished, allowing the larvae to maintain a low antigenic profile that is difficult for the immune system to detect (184). This observation is consistent with the low intensity and short duration of antibody responses to L3 antigens in dogs (347). Adult worms also seem to reduce their immunogenicity by preventing the exposure of glycosylation sites on their external surface glycoproteins, as mentioned above. This structural characteristic may constitute a specialized way of protection against host immune responses. Adult worms have developed additional long-term immune evasion mechanisms. The external surface of *D. immitis* adults can capture platelets and adsorb albumin, IgG, and complement fraction 3 (C3) in dogs (48, 190), thereby masking the worms and preventing the recognition of cuticular antigens. A nonimmunogenic 6- to 10-kDa glycolipid associated with the surface of adult worms may constitute a barrier against protease activity at the epicuticle-host interface, also contributing to the evasion mechanisms (381). Microfilariae are also able to evade immune responses. They present surface-linked proteases that lyse epicuticle-binding IgG antibodies, which suggests that microfilariae can avoid host humoral responses (415). In addition, both *D. immitis* and *D. repens* produce

numerous proteins that may be related to survival, such as heat shock proteins and enzymes with antioxidant or detoxification and glycolytic functions, all of which have been linked to stress responses and the ability of parasites to interfere with reactive oxygen species released by macrophages and neutrophils (157). It is unknown to what extent antibodies against parasite molecules can block the parasites' activity during a natural infection and thereby limit the utility of parasite survival mechanisms. Nevertheless, the presence of various isoforms of these proteins seems to indicate that *Dirofilaria* species possess redundant biochemical systems that make the deleterious effects of the immune response more difficult to be reached.

Few other studies suggested the participation of some E/S antigens in mechanisms linking *D. immitis* with its vascular environment. Endothelial cell cultures stimulated with DiE/S showed a significant increase in prostaglandin E₂ (PGE₂) levels and a significant decrease in monocyte transmigration compared with unstimulated cultures (290). PGE₂ stimulates anti-inflammatory activity (43), induces vasodilation, and decreases vascular permeability (50), suggesting that DiE/S can modify the vascular environment and limit the damage from inflammation in the perivascular spaces. Moreover, cats experimentally infected with *D. immitis* showed the highest serum PGE₂ levels at 60 d.p.i., followed by a dramatic decrease, associating high PGE₂ levels with parasite survival during the critical migration phase of the parasite (295). PGE₂ has also been detected during different developmental stages of filariae in humans and in monocytes from hyporeactive individuals with onchocerciasis (62, 63, 242), with its detection being related in all of those cases to the containment of inflammation.

Noteworthy, it has been shown that DiE/S activates the fibrino-

TABLE 4 Key aspects of dirofilariasis in different hosts^a

Aspect of dirofilariasis	Host		
	Dogs	Cats	Humans
Biological features	Mf ⁺ or Mf ⁻ infections Sexual maturity at 4 m.p.i. Adult worms live over 7 yr Low to high parasite burden	Mf ⁻ infections Sexual maturity at 8 m.p.i. Adult worms live a maximum of 2 yr Few worms (1 to 3 worms)	Mf ⁻ infections No sexual maturity in <i>D. immitis</i> infections Generally 1 immature worm Quite mature worms are detected in <i>D. repens</i> infections
Immunology	Mf ⁺ infections; Th2-type response Mf ⁻ infections; Th1-type response IgG antibody response against <i>Wolbachia</i> can be present	Low antibody response against L3 antigens Strong antibody response against adult worm antigens and <i>Wolbachia</i>	Th1-type response against WSP in patients with pulmonary nodule IgE (Th2) antibody response in healthy exposed individuals
Clinical aspects	Most infections have chronic development Simultaneous deaths of many worms can cause acute episodes Most symptoms related to respiratory and cardiac alterations	Less predictable evolution of disease than in canine infections Respiratory, gastrointestinal, cardiovascular, and neurological signs	Benign pulmonary or subcutaneous nodules that can be confused with cancer Most pulmonary cases are asymptomatic; when they appear, they are nonspecific Serious ocular cases are appearing with increasing frequency
Diagnosis options	Knott test Circulating antigen detection tests Image diagnostic techniques	Antibody or antigen tests together with image diagnostic techniques	Detection by causes unrelated to <i>Dirofilaria</i> Histology, serology, and molecular techniques Direct or indirect detection of <i>Wolbachia</i> can be a complementary tool
Treatment	Adulticide treatment with melarsomine hydrochloride, simultaneous doxycycline treatment to decrease <i>Wolbachia</i> levels Prophylaxis with macrocyclic lactones Surgical therapy in cases of VCS	Adulticide therapy is the last resort in cats with clinical signs Prophylaxis with macrocyclic lactones	No chemotherapy treatment Surgical removal of nodules or worms when necessary

^a Mf⁺, microfilaremic; Mf⁻, amicrofilaremic; WSP, *Wolbachia* surface protein; VCS, vena cava syndrome.

lytic system *in vitro* and binds plasminogen, resulting in plasmin generation in a manner that is dependent on tissue plasminogen activator (t-PA). Vascular endothelial cells stimulated with DiE/S significantly increased their t-PA expression levels, thus potentially involving the vascular endothelium in the fibrinolytic activity of some of the worm molecules. The plasminogen-binding capacities of several molecules present in DiE/S, such as HSP60, actin, GAPDH, galectin, and P22U, have been demonstrated (156). These data indicate that some metabolic products of adult *D. immitis* worms can activate thrombus removal, one of the most severe complications of cardiopulmonary dirofilariasis, in which the vascular endothelium plays a key role. Given that t-PA overexpression in the damaged endothelium induces the proliferation and migration of smooth muscle cells in humans (457), the possibility that the proliferative endarteritis that develops during dirofilariasis is related to this mechanism is worth investigation.

CONCLUSIONS AND FUTURE TRENDS

The presence of two different species, *D. immitis* and *D. repens*, that infect three main hosts, humans, dogs, and cats, resulting in different pathologies, and the presence of several wild reservoirs potentially interacting with the anthropogenic environment con-

fer a high level of biological, clinical, and epidemiological complexity to dirofilariasis (Table 4). There are clear imbalances in the knowledge of the different elements of this parasitological mosaic. Human dirofilariasis is likely the branch with the greatest dearth of knowledge. Issues such as the small number of cases that develop pulmonary or subcutaneous nodules and the apparent differences in the capacities for the development of *D. immitis* and *D. repens* in humans must be examined.

From an epidemiological perspective, dirofilariasis is considered an emergent parasitic disease of humans and animals. Rapid and significant changes in the distribution and prevalence of canine reservoirs are being reported around the world, and these changes in turn change the epidemiological parameters for human and feline dirofilariasis. Global warming influences the stages of the parasite life cycle that take place in vectors. This, together with pet management and human intervention in the environment that affect vector and vertebrate hosts, could account for substantial increases in numbers of dirofilarial infections in the near future. This has already resulted in more frequent reports of cases of dirofilariasis, which, together with its severity in some human cases, especially in cases of subcutaneous/ocular dirofilariasis in some European regions, has raised concern about and in-

terest in this disease and heightened vigilance in recent years among physicians and researchers. GIS and RS techniques are contributing to the precise determination of how dirofilariasis is distributed and should be used for the reliable prediction of its changes and the potential emergence of new areas of endemicity, making these techniques invaluable for the design of parasite control measures.

Knowledge of the genome, proteome, biochemistry, metabolism, molting, pathogenesis, and survival mechanisms of *D. immitis* and *D. repens* is limited to date. Further in-depth studies of these topics may provide information on novel therapeutic and infection control targets and explain the differences in the relationships between these parasites and their different hosts.

New tools that allow the acquisition of objective parameters to evaluate and describe the damage in infected animals are being developed. These tools should contribute to improve prognosis and thus to define appropriate guidelines for the clinical management of dirofilariasis in different hosts.

Knowledge of the role of *Wolbachia* in immune and immunopathogenic mechanisms of dirofilariasis and in treatment constitutes part of the most significant advancement in dirofilariasis research, e.g., by giving clues to improve the quality of life of treated animals by minimizing the inflammatory side effects of treatment. Research on additional antibiotics and routes of administration will most likely lead to improvements in treatment outcomes. Moreover, research that extends our knowledge of the symbiotic relationships between *Wolbachia* and filariae may yield further information on how to manipulate these relationships to avoid parasite development. This should not preclude further studies focused on *Dirofilaria* sp. antigens, since the available data suggest that they play important roles not only in parasite survival but also in pathogenic processes.

Research on the development of vaccines for dirofilariasis has not progressed since the first tests were performed with irradiated larvae (393). The great molecular complexity and large number of isoforms of many antigens and the lack of immunogenicity of some proteins in natural infections are issues that require further investigation. This knowledge will enable researchers to perform protection studies with a more rational approach aimed toward interfering with multiple key processes in the life of the parasite simultaneously.

ACKNOWLEDGMENTS

We are grateful to Vladimir V. Kartashev, from the Rostov on Don University, Rostov, Russia, for providing and translating publications on dirofilariasis from Russia.

Economic support was provided by the Gobierno de Canarias (grant C20080100093) and the Junta de Castilla y León (grant SA090/A09).

REFERENCES

- Abraham D, Grieve RD, Oaks JA. 1990. *Dirofilaria immitis*: moulting process of third-stage larvae. *Exp. Parasitol.* 70:314–322.
- Abramowsky CR, Powers KG, Aikawa M, Swinehart G. 1981. *Dirofilaria immitis*. 5. Immunopathology of filarial nephropathy in dogs. *Am. J. Pathol.* 104:1–12.
- Adhami J, Reiter P. 1998. Introduction and establishment of *Aedes (Stegomyia) albopictus skuse* (Diptera: Culicidae) in Albania. *J. Am. Mosq. Control Assoc.* 14:340–343.
- Ahid SM, Lourenço-De-Oliveira R. 1999. Mosquitoes potential vectors of canine heartworm in the Northeast Region from Brazil. *Rev. Saude Publica* 33:560–565.
- Aiello A, Aiello P, Aiello F. 2005. A case of palpebral dirofilariasis. *Eur. J. Ophthalmol.* 15:407–408.
- Alves LC, et al. 1999. Survey of canine heartworm in the city of Recife, Pernambuco, Brazil. *Mem. Inst. Oswaldo Cruz* 94:587–590.
- American Heartworm Society. 2012. Current canine guidelines for the diagnosis, prevention, and management of heartworm (*Dirofilaria immitis*) infection in dogs. American Heartworm Society, Wilmington, DE. <http://www.heartwormsociety.org/>.
- Ando K, Mitsuhashi J, Kitamura S. 1980. Uptake of amino acids and glucose by microfilariae of *Dirofilaria immitis* 'in vitro'. *Am. J. Trop. Med. Hyg.* 29:213–216.
- Angeli L, et al. 2007. Human dirofilariasis: 10 new cases in Piedmont, Italy. *Int. J. Dermatol.* 46:844–847.
- Aranda C, Panyella O, Eritja R, Castella J. 1998. Canine filariasis. Importance and transmission in the Baix Llobregat area, Barcelona (Spain). *Vet. Parasitol.* 77:267–275.
- Araujo AM. 1996. Canine and human *Dirofilaria immitis* infections in Portugal. A review. *Parassitologia* 38:366.
- Araya J, et al. 2007. Allergic inflammatory reaction is involved in necrosis of human pulmonary dirofilariasis. *Histopathology* 51:484–490.
- Artamonova A. 1989. Cases of dirofilariasis in the Rostov Region, p 92–95. *In* Helminthiasis in humans. VMedA, St Petersburg, Russia.
- Artamonova A, Nagorny S, Strelnikova G, Levchenko L. 1997. Human and canine dirofilariasis in Rostov Region, p 326–327. *In* Proceedings of the 7th USSR Congress of the Society of Epidemiologists, Microbiologists, Parasitologists. USSR Congress of the Society of Epidemiologists, Microbiologists, Parasitologists, Moscow, Russia.
- Atkins CE, et al. 1998. Guidelines for the diagnosis, treatment and prevention of heartworm (*Dirofilaria immitis*) infection in cats, p 265–271. *In* Seward RL (ed), Recent advances in heartworm disease: Symposium '98. American Heartworm Society, Batavia, IL.
- Atkins CE, De Francesco T, Miller M, Meurs K, Keene BW. 1996. Prevalence of heartworm infection in cats with cardiorespiratory abnormalities, abstr 50. *Abstr. 14th ACVIM Forum*, San Antonio, TX.
- Atkins CE, Litster AL. 2006. Heartworm disease, p 323–330. *In* August JR (ed), Consultations in feline internal medicine, vol 5. Elsevier-Saunders, Philadelphia, PA.
- Atwell RB, Rezakhani A. 1986. Preliminary assessment of Dirocult, a latex agglutination test for detection of *Dirofilaria immitis* infection in the dog. *Aust. Vet. J.* 63:127.
- Auer H. 2003. Cases of human dirofilariasis in Austria. *In* Auer H, Hörweg C, Prosl H, Sattmann H (ed), Helminthological colloquium. Naturhistorisches Museum Wien, Vienna Austria.
- Auer H, Susani M. 2008. The first autochthonous case of subcutaneous dirofilariasis in Austria. *Wien. Klin. Wochenschr.* 120:104–106.
- Avdiukhina TI, Lysenko AI, Supriaga VG, Postnova VF. 1996. Dirofilariasis of the vision organ: registry and analysis of 50 cases in the Russian Federation and in countries of the United Independent States. *Vestn. Oftalmol.* 112:35–39.
- Avellis FO, et al. 2011. A case of human conjunctival dirofilariasis by *Dirofilaria immitis* in Italy. *Vector Borne Zoonotic Dis.* 11:451–452.
- Azari-Hamidian S, et al. 2009. Distribution and ecology of mosquitoes in a focus of dirofilariasis in northwestern Iran, with the first finding of filarial larvae in naturally infected local mosquitoes. *Med. Vet. Entomol.* 23:111–121.
- Azari-Hamidian S, Yaghoobi-Ershadi MR, Javadian E, Mobedi I, Abai MR. 2007. Review of dirofilariasis in Iran. *J. Med. Fac. Guilan Univ. Med. Sci.* 15:102–113.
- Babal P, Kobzova D, Novak I, Dubinsky P, Jalili N. 2008. First case of cutaneous human dirofilariasis in Slovak Republic. *Bratisl. Lek. Listy* 109:486–488.
- Badertscher RR, Losonsky JM, Paul AJ, Kneller SK. 1988. Two dimensional echocardiography for diagnosis of dirofilariasis in nine dogs. *J. Am. Vet. Med. Assoc.* 7:843–846.
- Ball HA, Cook JA, Wise WC, Halushka PV. 1986. Role of thromboxane, prostaglandins and leukotrienes in endotoxic and septic shock. *Intensive Care Med.* 12:116–126.
- Bandi C, Dunn AM, Hurst GD, Rigaud T. 2001. Inherited microorganisms, sex-specific virulence and reproductive parasitism. *Trends Parasitol.* 17:88–94.
- Bandi C, et al. 1999. Effects of tetracycline on the filarial worms *Brugia pahangi* and *Dirofilaria immitis* and their bacterial endosymbiont *Wolbachia*. *Int. J. Parasitol.* 29:357–364.
- Bargues MD, et al. 2006. Ribosomal DNA second internal transcribed

- spacer sequence studies of culicid vectors from an endemic area of *Dirofilaria immitis* in Spain. *Parasitol. Res.* 99:205–213.
31. Barker GC, Mercer JG, Rees HH, Howells RE. 1991. The effect of ecdysteroids on the microfilarial production of *Brugia pahangi* and the control of meiotic reinitiation in the oocytes of *Dirofilaria immitis*. *Parasitol. Res.* 77:65–71.
 32. Barker GC, Rees HH. 1990. Ecdysteroids in nematodes. *Parasitol. Today* 6:384–387.
 33. Barret J. 1993. Biochemistry of filarial worms. *Helminthol. Abstr.* 82: 1–16.
 34. Barriga OO. 1982. Dirofilariasis, p 93–110. In Steele JH, Schultz MG (ed), Handbook series in zoonoses, vol 2. CRC Press Inc, Boca Raton, FL.
 35. Bartokova AD, Poliakova LF, Ermolenko AV. 2011. Human dirofilariasis in the Primorye Territory. *Med. Parazitol. (Mosk.)* 1:47–48.
 36. Bazzocchi C, et al. 2007. *Wolbachia* surface protein (WSP) inhibits apoptosis in human neutrophils. *Parasite Immunol.* 29:73–79.
 37. Bazzocchi C, et al. 2003. Immunological role of the endosymbionts of *Dirofilaria immitis*: the *Wolbachia* surface protein activates canine neutrophils with production of IL-8. *Vet. Parasitol.* 117:73–83.
 38. Bazzocchi C, et al. 2000. WSP gene sequences from the *Wolbachia* of filarial nematodes. *Curr. Microbiol.* 41:96–100.
 39. Beaver P, Orihel T, Leonard G. 1990. Pulmonary dirofilariasis: restudy of worms reported gravid. *Am. J. Trop. Med. Hyg.* 43:167–169.
 40. Berdoulay P, et al. 2004. Comparison of serological tests for the detection of natural heartworm infection in cats. *J. Am. Anim. Hosp. Assoc.* 40:376–384.
 41. Bernard NP, Bauche J. 1913. Conditions de propagation de la filariose sous-cutanée du chien. *Stegomyia fasciata* hôte intermédiaire de *Dirofilaria repens*. *Bull. Soc. Pathol. Exot.* 2:89–99.
 42. Beskin CA, Colvin SH, Jr, Beaver PC. 1966. Pulmonary dirofilariasis. Cause of pulmonary nodular disease. *JAMA* 198:665–667.
 43. Betz M, Fox BS. 1991. Prostaglandin E2 inhibits production of Th1 lymphokines but not of Th2 lymphokines. *J. Immunol.* 146:108–113.
 44. Bezić J. 2009. Human dirofilariasis in Croatia. *Acta Dermatovenerol. Croat.* 17:82–83.
 45. Bhat KG, Wilson G, Mallya S. 2003. Human dirofilariasis. *Indian J. Med. Microbiol.* 21:223.
 46. Bidgood A, Collins GH. 1996. The prevalence of *Dirofilaria immitis* in dogs in Sydney. *Aust. Vet. J.* 73:103–104.
 47. Bielawski BC, Harrington D, Joseph E. 2001. A solitary pulmonary nodule with zoonotic implications. *Chest* 119:1250–1252.
 48. Bilge FH, Kadipasaoglu KA, McCormick CM, Baier RE. 1989. Surface characterization of the cuticle of *Dirofilaria immitis*. *J. Biomed. Mater. Res.* 23:1027–1047.
 49. Birago F. 1626. Trattato cinegetico, ovvero della caccia, p 77. Sfondrato V, Milan, Italy.
 50. Birukova AA, et al. 2007. Prostaglandins PGE2 and PGI2 promote endothelial barrier enhancement via PKA- and Epac1/Rap1-dependent Rac activation. *Exp. Cell Res.* 313:2504–2520.
 51. Bışın Z, Düzlü O, Yıldırım A, İnci A. 2010. The molecular diagnosis of *Dirofilaria immitis* in vector mosquitoes in Felahiye district of Kayseri. *Türkiye Parazitol. Derg.* 34:200–205.
 52. Blagburn BL. 2001. New trends and technologies in heartworm prevention, p 16–23. Advanstar Communications, Veterinary Group, Lenexa, KS. <http://www.dvmnewsmagazine.com/>.
 53. Blagburn BL, Dillon AR. 2007. Feline heartworm disease: solving the puzzle. *Vet. Med.* 2007(Parasitology Supplement):7–14.
 54. Böckle BC, Auer H, Mikuz G, Sepp NT. 2010. Danger lurks in the Mediterranean. *Lancet* 376:2040.
 55. Bogdan C. 2001. Nitric oxide and the immune response. *Nat. Immunol.* 2:907–916.
 56. Boswood A. 2009. Biomarkers in cardiovascular disease: beyond natriuretic peptides. *J. Vet. Cardiol.* 11:523–532.
 57. Bourguinat C, et al. 2011. Macrocyclic lactone resistance in *Dirofilaria immitis*. *Vet. Parasitol.* 181:388–392.
 58. Bowman D, et al. 2009. Prevalence and geographic distribution of *Dirofilaria immitis*, *Borrelia burgdorferi*, *Ehrlichia canis*, and *Anaplasma phagocytophilum* in dogs in the United States: results of a national clinic-based serologic survey. *Vet. Parasitol.* 160:138–148.
 59. Bradley TJ, Sauerman DM, Jr, Nayar JK. 1984. Early cellular response in the Malpighian tubules of the mosquito *Aedes taeniorhynchus* to infection with *Dirofilaria immitis* (Nematoda). *J. Parasitol.* 70:82–88.
 60. Brattig NW. 2004. Pathogenesis and host responses in human onchocerciasis: impact of *Onchocerca* filarial and *Wolbachia* endobacteria. *Microbes Infect.* 6:113–128.
 61. Brattig NW, et al. 2000. Lipopolysaccharide-like molecules derived from *Wolbachia* endobacteria of the filarial *Onchocerca volvulus* are candidate mediators in the sequence of inflammatory and antiinflammatory responses of human monocytes. *Microbes Infect.* 2:1147–1157.
 62. Brattig NW, Schwohl A, Hoerauf A, Büttner DW. 2009. Identification of the lipid mediator prostaglandin E2 in tissue immune cells of humans infected with the filaria *Onchocerca volvulus*. *Acta Trop.* 112:231–235.
 63. Brattig NW, Schwohl A, Rickett R, Büttner DW. 2006. The filarial parasite *Onchocerca volvulus* generates the lipid mediator prostaglandin E(2). *Microbes Infect.* 83:873–879.
 64. Brazier JB, Jaffe JJ. 1973. Two types of pyruvate kinase in schistosomes and filariae. *Comp. Biochem. Physiol.* 44:145–155.
 65. Brenes R, Beaver PC, Monge E, Zamora L. 1985. Pulmonary dirofilariasis in a Costa Rican man. *Am. J. Trop. Med. Hyg.* 34:1142–1143.
 66. Brine JA, Finlay-Jones LR, Charters AD. 1971. Pulmonary dirofilariasis—a case in Western Australia. *Med. J. Aust.* 2:1238–1241.
 67. Bronson E, Emmons LH, Murray S, Dubovi EJ, Deem SL. 2008. Serosurvey of pathogens in domestic dogs on the border of Noel Kempff Mercado National Park, Bolivia. *J. Zool. Wildl. Med.* 39:28–36.
 68. Brooks DR, Hoberg EP. 2007. How will global climate change affect parasite-host assemblages? *Trends Parasitol.* 23:571–574.
 69. Browne LE, Carter TD, Levy JK, Snyder PS, Johnson CM. 2005. Pulmonary arterial disease in cats seropositive for *Dirofilaria immitis* but lacking adult heartworms in the heart and lungs. *Am. J. Vet. Res.* 66: 1544–1549.
 70. Bryant C. 1986. The biochemistry of *Dirofilaria immitis*. In Boreham PFL, Atwell RB (ed), Dirofilariasis. CRC Press Inc, Boca Raton, FL.
 71. Bussadori C, Borgarelli M. 1993. Ecocardiografia ed eco-Doppler nella filariosi cardiopolmonare del cane del gatto. *Veterinaria* 7:46–49.
 72. Calvert CA, Rawlings CA. 1985. Pulmonary manifestation of heartworm disease. *Vet. Clin. North Am. Small Anim. Pract.* 15:991–1009.
 73. Cancrini G, et al. 2000. Canine dirofilariasis in two cities of southeastern Spain. *Vet. Parasitol.* 92:81–86.
 74. Cancrini G, Gabrielli S. 2007. Vectors of *Dirofilaria* nematodes: biology, behavior and host/parasite relationships, p 211. In Genchi C, Rinaldi L, Cringoli G (ed), *Dirofilaria immitis* and *D. repens* in dog and cat and human infections. Rolando Editore, Naples, Italy.
 75. Cancrini G, Kramer L. 2001. Insect vectors of *Dirofilaria* spp, p 63–82. In Simón F, Genchi C (ed), Heartworm infection in humans and animals. Ediciones Universidad de Salamanca, Salamanca, Spain.
 76. Cancrini G, et al. 2006. Natural vectors of dirofilariasis in rural and urban areas of the Tuscan region, central Italy. *J. Med. Entomol.* 43:574–579.
 77. Cancrini G, Pietrobello M, Frangipane di Regalbano AF, Tampieri MP, della Torre A. 1995. Development of *Dirofilaria* and *Setaria* nematodes in *Aedes albopictus*. *Parassitologia* 37:141–145.
 78. Cancrini G, et al. 1999. Serological assays on eight cases of human dirofilariasis identified by morphology and DNA diagnostics. *Ann. Trop. Med. Parasitol.* 93:147–152.
 79. Cancrini G, et al. 2003. First finding of *Dirofilaria repens* in a natural population of *Aedes albopictus*. *Med. Vet. Entomol.* 17:448–451.
 80. Carretón E, et al. 2011. *Dirofilaria immitis* infection in dogs: cardiopulmonary biomarker levels. *Vet. Parasitol.* 176:313–316.
 81. Casiraghi M, Anderson TJ, Bandi C, Bazzocchi C, Genchi C. 2001. A phylogenetic analysis of filarial nematodes: comparison with the phylogeny of *Wolbachia* endosymbionts. *Parasitology* 1:93–103.
 82. Casiraghi M, et al. 2002. Tetracycline treatment and sex-ratio distortion: a role for *Wolbachia* in the moulting of filarial nematodes? *Int. J. Parasitol.* 32:1457–1468.
 83. Castillo JC, Reynolds SE, Eleftherianos I. 2011. Insect immune response to nematode parasites. *Trends Parasitol.* 27:537–547.
 84. Chalifoux L, Hunt RD. 1971. Histochemical differentiation of *Dirofilaria immitis* and *Dipetalonema reconditum*. *J. Am. Vet. Med. Assoc.* 158:602–605.
 85. Chambers EW, et al. 2009. Xenomonitoring of *Wuchereria bancrofti* and *Dirofilaria immitis* infections in mosquitoes from American Samoa: trapping considerations and a comparison of polymerase chain reaction assays with dissection. *Am. J. Trop. Med. Hyg.* 80:774–781.
 86. Chandraseharan NV, Karunanayake EH, Franzen L, Abeyewick-Reme W, Peterson U. 1994. *Dirofilaria repens*: cloning and characterization of

- repeated DNA sequence for the diagnosis of dirofilariosis in dogs *Canis familiaris*. *Exp. Parasitol.* 78:279–286.
87. Chandrashekar R, Devarajan E, Mehta K. 2002. *Dirofilaria immitis*: further characterization of the transglutaminase enzyme and its role in larval molting. *Parasitol. Res.* 88:185–191.
 88. Chandrashekar R, et al. 2000. Removal of hydrogen peroxide by a 1-cysteine peroxiredoxin enzyme of the filarial parasite *Dirofilaria immitis*. *Parasitol. Res.* 86:200–206.
 89. Chauve CM. 1997. Importance in France of the infestation by *Dirofilaria (Nochtiella) repens* in dogs. *Parassitologia* 39:393–395.
 90. Chirgwin SR, Nowling JM, Coleman SU, Klei TR. 2003. *Brugia pahangi* and *Wolbachia*: the kinetics of bacteria elimination, worm viability, and host responses following tetracycline treatment. *Exp. Parasitol.* 103:16–26.
 91. Christensen BM, Huff BM, Miranpuri GS, Harris HL, Christensen LA. 1989. Hemocyte population changes during the immune response of *Aedes Aegypti* to inoculated microfilariae of *Dirofilaria immitis*. *Int. J. Parasitol.* 75:119–123.
 92. Christie W. 1977. *Dirofilaria tenuis* in Vermont. *N. Engl. J. Med.* 297:706–707.
 93. Cleator M, Delves CJ, Howells RE, Rees H. 1987. Identification and tissue localization of free and conjugated ecdysteroids in adults of *Dirofilaria immitis* and *Ascaris suum*. *Mol. Biochem. Parasitol.* 25:93–105.
 94. Coluzzi M, Cancrini G. 1974. Genetics of the susceptibility of *Aedes aegypti* to *Dirofilaria repens*. *Parassitologia* 16:239–256.
 95. Comiskey N, Wesson DM. 1995. *Dirofilaria* (Filarioidea: Onchocercidae) infection in *Aedes albopictus* (Diptera: Culicidae) collected in Louisiana. *J. Med. Entomol.* 32:734–737.
 96. Cordero M, Muñoz MR, Muro A, Simón F. 1990. Transient solitary pulmonary nodule caused by *Dirofilaria immitis*. *Eur. Respir. J.* 3:1070–1071.
 97. Cordero M, Muñoz MR, Muro A, Simón F, Perera Madrazo ML. 1992. Small calcified nodule: an undescribed radiologic manifestation of human pulmonary dirofilariosis. *J. Infect. Dis.* 165:398–399.
 98. Cordero M, Muro A, Simón F, Tapia JI, Espinoza E. 1992. Are transient pulmonary solitary nodules a common event in human dirofilariosis? *Clin. Invest.* 70:437–440.
 99. Crossgrove K, Laudet V, Maina CV. 2002. *Dirofilaria immitis* encodes Di-nhr-7, a putative orthologue of the *Drosophila* ecdysone-regulated E78 gene. *Mol. Biochem. Parasitol.* 119:169–177.
 100. Crossgrove K, Maina CV, Robinson-Rechavi M, Lochner MC. 2008. Orthologues of the *Drosophila melanogaster* E75 molting control gene in the filarial parasites *Brugia malayi* and *Dirofilaria immitis*. *Mol. Biochem. Parasitol.* 157:92–97.
 101. Custer JW, Pence DB, Carley CJ. 1981. Ectoparasites of wild canids from the Gulf Coastal Prairies of Texas and Louisiana. *J. Med. Entomol.* 18:409–412.
 102. Dantas-Torres F, et al. 2009. Ocular dirofilariosis by *Dirofilaria immitis* in a dog: first case report from Europe. *J. Small Anim. Pract.* 50:667–669.
 103. Darchenkova NN, et al. 2009. Prevalence of human dirofilariosis in Russia. *Med. Parazitol. (Mosk.)* 2:3–7.
 104. Datta S, Maitra S, Gayen P, Sinha Babu SP. 2009. Improved efficacy of tetracycline by acaciasides on *Dirofilaria immitis*. *Parasitol. Res.* 105:697–702.
 105. Davidson WR, Conroy MJ, Holzman S. 1992. Diseases, parasites and survival of coyotes in south-central Georgia. *J. Wildl. Dis.* 28:572–580.
 106. De Boysson H, Duhamel C, Heuzé-Lecornu L, Bonhomme J, de La Blanchardière A. 2012. Human dirofilariosis: a new French case report with *Dirofilaria repens*. *Rev. Med. Interne* 33:e19–e21.
 107. Debboun M, Green TJ, Rueda LM, Hall RD. 2005. Relative abundance of tree hole-breeding mosquitoes in Boone County, Missouri, USA, with emphasis on the vector potential of *Aedes triseriatus* for canine heartworm, *Dirofilaria immitis* (Spirurida: Filariidae). *J. Am. Mosq. Control Assoc.* 21:274–278.
 108. Demiaszkiewicz AW, Polańczyk G, Pyziel AM, Kuligowska I, Lachowicz J. 2009. The first foci of dirofilariosis of dogs evoked by *Dirofilaria repens* Railliet et Henry, 1911 in central Poland. *Wiad. Parazytol.* 55:367–370.
 109. Deplazes P, et al. 1995. Endoparasitenbefall bei Findel- und Verzicht-Hunden in der Sudschweiz. *Schweiz. Arch. Tierheilkd.* 137:172–179.
 110. Derzhavina T, Merteshva MA, Chernysheva AA, Chernikova EA. 2010. Human dirofilariosis in the Tula region. *Med. Parazitol. (Mosk.)* 1:46–47.
 111. Desowitz RS, Barnwell JW, Palumbo NE, Una SR, Perri SF. 1978. Rapid decrease of precipitating and reaginic antibodies in *Dirofilaria immitis*-infected dogs which develop severe adverse reactions following treatment with diethylcarbamazine. *Am. J. Trop. Med. Hyg.* 27:1148–1151.
 112. Desowitz RS, Rudoy R, Barnwell JW. 1981. Antibodies to canine helminth parasites in asthmatic and nonasthmatic children. *Int. Arch. Allergy Appl. Immunol.* 65:361–366.
 113. D'Heurle D, Kwa BH, Vickery AC. 1990. Ophthalmic dirofilariosis. *Ann. Ophthalmol.* 22:273–275.
 114. Dillon R. 1984. Feline dirofilariosis. *Vet. Clin. North Am. Small Anim. Pract.* 14:1185–1199.
 115. Dillon AR. 1996. Filariosi cardiopolmonare nel gatto. *Veterinaria* 2:69–74.
 116. Dillon R. 2009. Dispelling the myths about feline heartworm associated respiratory disease, p 454. In 2009 ACVIM Forum & Canadian VMA Convention Proceeding, 3 to 6 June 2009. Curran Associates, Inc., Red Hook, NY.
 117. Dillon R, et al. 2007. Immature heartworm infection produces pulmonary parenchymal, airway and vascular disease in cats. *J. Am. Vet. Int. Med.* 21:608–609.
 118. Dillon AR, Warner AE, Brawner W, Hudson J, Tillson M. 2008. Activity of pulmonary intravascular macrophages in cats and dogs with and without adult *Dirofilaria immitis*. *Vet. Parasitol.* 158:171–176.
 119. Dillon AR, Warner AE, Molina RM. 1995. Pulmonary parenchymal changes in dogs and cats after experimental transplantation of dead *Dirofilaria immitis*, p 97–101. In Soll MD (ed), Proceedings of the Heartworm Symposium '92. American Heartworm Society, Batavia, IL.
 120. Di Luca M, Severini F, Toma Romi LR. 2008. Twenty years of the presence of *Aedes albopictus* in Italy—from the annoying pest mosquito to the real disease vector. *Eur. Infect. Dis.* 2:98–101.
 121. Di Sacco B. 1993. Valutazioni comparative e problema nell'uso di diversi kit diagnostici per la filariosi. *Veterinaria* 7:69–74.
 122. Di Sacco B, Vezzoni A. 1992. Clinical classification of heartworm disease for the purpose of adding objectivity to the assessment of therapeutic efficacy of adulticidal drugs in the field, p 209–214. In Soll MD (ed), Proceedings of the Heartworm Symposium '92. American Heartworm Society, Batavia, IL.
 123. Dobesova R, Svobodova Z, Svobodova V. 2007. Dirofilariosis in dogs—the actual situation in the Czech Republic, p 198. In Genchi C, Rinaldi L, Cringoli G (ed), *Dirofilaria immitis* and *D. repens* in dog and cat and human infections. Rolando Editore, Naples, Italy.
 124. Doby JM, Guiguen C, Lefeuvre R. 1986. Présence de *Dirofilaria immitis* (Leidy, 1856) chez le chien en Bretagne. *Bull. Soc. Fr. Parasitol.* 4:51–54.
 125. Doetze A, et al. 2000. Antigen-specific cellular hyporesponsiveness in a chronic human helminth infection is mediated by T(h)3/T(r)1-type cytokines IL-10 and transforming growth factor-beta but not by a T(h)1 to T(h)2 shift. *Int. Immunol.* 12:623–630.
 126. Duscher G, et al. 2009. Detection of *Dirofilaria* in Austrian dogs. *Berl. Munch. Tierarztl. Wochenschr.* 122:199–203.
 127. Dzamić AM, et al. 2009. Human *Dirofilaria repens* infection in Serbia. *J. Helminthol.* 83:129–137.
 128. Eccher A, et al. 2008. Periorbital subcutaneous tumor-like lesion due to *Dirofilaria repens*. *Int. J. Surg. Pathol.* 16:101–103.
 129. Espinoza E, Cordero M, Muro A, Lorente F, Simón F. 1993. Anti-*Dirofilaria immitis* IgE: seroepidemiology and seasonal variation in an exposed human population. *Trop. Med. Parasitol.* 44:172–176.
 130. Favia G, Lanfrancotti A, della Torre A, Cancrini G, Coluzzi M. 1997. Advances in the identification of *Dirofilaria repens* and *Dirofilaria immitis* by a PCR-based approach. *Parassitologia* 39:401–402.
 131. Favia G, Tringali R, Cancrini G. 1997. Molecular diagnosis of human dirofilariosis. *Ann. Trop. Med. Parasitol.* 91:961–962.
 132. Fedianina L. 2010. Human dirofilariosis in Russia. *Med. Parazitol. (Mosk.)* 2:43–44.
 133. Fenn K, Blaxter M. 2004. Are filarial nematode *Wolbachia* obligate mutualist symbionts? *Trends Ecol. Evol.* 19:163–166.
 134. Fenn K, Blaxter M. 2006. *Wolbachia* genomes: revealing the biology of parasitism and mutualism. *Trends Parasitol.* 22:60–65.
 135. Ferri E, et al. 2011. New insights into the evolution of *Wolbachia* infection in filarial nematodes inferred from a large range of screened species. *PLoS One* 6:e20843. doi:10.1371/journal.pone.0020843.
 136. Fiorello CV, Deem SL, Gompper ME, Dubovi EJ. 2004. Seroprevalence

- of pathogens in domestic carnivores on the border of Madidi National Park, Bolivia. *Anim. Conserv.* 7:45–54.
137. Fioretti DP, Diaferia M, Grelloni V, Maresca C. 2002. Canine filariasis in Umbria: an update of the occurrence one year after the first observation of autochthonous foci. *Parassitologia* 45:79–83.
 138. Foroulis CN, Khaldi L, Desimonas N, Kalafati G. 2005. Pulmonary dirofilariasis mimicking lung tumor with chest wall and mediastinal invasion. *Thorac. Cardiovasc. Surg.* 53:173–175.
 139. Foster GW, et al. 2003. Parasitic helminths and arthropods of coyotes (*Canis latrans*) from Florida, USA. *Comp. Parasitol.* 70:162–166.
 140. Foster J, et al. 2005. The *Wolbachia* genome of *Brugia malayi*: endosymbiont evolution within a human pathogenic nematode. *PLoS Biol.* 3:e121. doi:10.1371/journal.pbio.0030121.
 141. Franon JC, Jorgenson RD, Boggess EK. 1976. Dirofilariasis in Iowa coyotes. *J. Wildl. Dis.* 12:165–166.
 142. Fuelleborn F. 1908. Über Versuche an hundefilarien und deren Übertragung durch Mücken. *Arc. Sciffs. Tropenbyg.* 12:309.
 143. Fujinami F, Tanaka H, Ohshima S. 1983. Prevalence of protozoans helminths among cats purchased for experimental use in the Kanto Area. *Jikken Dobutsu* 32:133–137.
 144. Furlanello T, Caldin M, Vezzoni A, Venco L, Kitagawa H. 1998. Patogenesi, p 31–46. In Genchi C, Venco L, Vezzoni A (ed), La filariosi cardiopolmonare del cane e del gatto. Editorial Scivac, Cremona, Italy.
 145. Gbakima AA, el-Sadr W, Greene BM. 1986. Delayed isotype switching in *Dirofilaria immitis* infection. *Trans. R. Soc. Trop. Med. Hyg.* 80:305–308.
 146. Genchi C, Guerrero J, McCall JW, Venco L. 2007. Epidemiology and prevention of *Dirofilaria* infections in dogs and cats, p 147–161. In Genchi C, Rinaldi L, Cringoli G (ed), *Dirofilaria immitis* and *D. repens* in dog and cat and human infections. Rolando Editore, Naples, Italy.
 147. Genchi C, Kramer LH, Prieto G. 2001. Epidemiology of canine and feline dirofilariasis: a global view, p 121–134. In Simón F, Genchi C (ed), Heartworm infection in humans and animals. Ediciones Universidad de Salamanca, Salamanca, Spain.
 148. Genchi C, Kramer LH, Rivasi F. 2011. Dirofilarial infection in Europe. *Vector Borne Zoonotic Dis.* 11:1307–1317.
 149. Genchi C, Rinaldi L, Cascone C, Mortarino M, Cringoli G. 2005. Is heartworm disease really spreading in Europe? *Vet. Parasitol.* 133:137–148.
 150. Genchi C, Rinaldi L, Mortarino M, Genchi M, Cringoli G. 2009. Climate and *Dirofilaria* infection in Europe. *Vet. Parasitol.* 163:286–292.
 151. Genchi C, Venco L, Vezzoni A. 1995. Feline heartworm infection. *Veterinaria* 9:53–58.
 152. Genchi M, Pengo G, Genchi C. 2010. Efficacy of moxidectin microsphere sustained release formulation for the prevention of subcutaneous filarial (*Dirofilaria repens*) infection in dogs. *Vet. Parasitol.* 170:167–169.
 153. Goggs R, Benigni I, Fuentes VI, Chan DI. 2009. Pulmonary thromboembolism. *J. Vet. Emerg. Crit. Care* 19:30–52.
 154. Gómez-Bautista M, Rojo-Vázquez F. 1990. Dirofilariasis animal y humana. *Med. Vet.* 7:71–74.
 155. Gómez-Merino E, et al. 2002. Pulmonary dirofilariasis mimicking lung cancer. *Monaldi Arch. Chest Dis.* 57:33–34.
 156. González-Miguel J, et al. 2011. Excretory/secretory antigens from *Dirofilaria immitis* adult worms interact with the host fibrinolytic system involving the vascular endothelium. *Mol. Biochem. Parasitol.* 181:134–140.
 157. González-Miguel J, Morchón R, Siles-Lucas M, Oleaga A, Simón F. 2010. Identification of *Dirofilaria immitis* immunoreactive proteins recognized by sera from infected cats using two-dimensional electrophoresis and mass spectrometry. *Mol. Biochem. Parasitol.* 174:78–82.
 158. González-Miguel J, Rosario L, Rota-Nodari E, Morchón R, Simón F. 2010. Identification of immunoreactive proteins of *Dirofilaria immitis* and *D. repens* recognized by sera from patients with pulmonary and subcutaneous dirofilariasis. *Parasitol. Int.* 59:248–256.
 159. Goodman DA. 1996. Evaluation of a single dose of melarsomine dihydrochloride for adulticidal activity against *Dirofilaria immitis* in cats. In MS thesis. University of Georgia, Athens, GA.
 160. Gorezis S, et al. 2006. Intravitreal dirofilariasis: a rare ocular infection. *Orbit* 25:57–59.
 161. Gortazar C, et al. 1994. Factors affecting *Dirofilaria immitis* prevalence in red foxes in northeastern Spain. *J. Wildl. Dis.* 30:545–547.
 162. Grandi G, Morchón R, Kramer L, Kartashev V, Simón F. 2008. *Wolbachia* in *Dirofilaria repens*, an agent causing human subcutaneous dirofilariasis. *J. Parasitol.* 94:1421–1423.
 163. Grandi G, et al. 2010. A combination of doxycycline and ivermectin is adulticidal in dogs with naturally acquired heartworm disease (*Dirofilaria immitis*). *Vet. Parasitol.* 169:347–351.
 164. Grandi G, Živičnjak T, Beck R. 2007. Pathogenesis of *Dirofilaria* spp. infection, p 59–66. In Cringoli G (ed), *Mappe parasitologiche*, vol 8. Università degli Studi di Napoli Federico II, Naples, Italy.
 165. Gratz NG. 2004. Critical review of the vector status of *Aedes albopictus*. *Med. Vet. Entomol.* 18:215–227.
 166. Grauer GF, et al. 1987. Clinicopathologic and histologic evaluation of *Dirofilaria immitis*-induced nephropathy in dogs. *Am. J. Trop. Med. Hyg.* 37:588–596.
 167. Grieve RB, Gebhardt BM, Bradley RE, Sr. 1979. *Dirofilaria immitis*: cell-mediated and humoral immune responses in experimentally-infected dogs. *Int. J. Parasitol.* 9:275–279.
 168. Grieve RB, Knight DH. 1985. Anti-*Dirofilaria immitis* antibody levels before and after anthelmintic treatment of experimentally infected dogs. *J. Parasitol.* 71:56–61.
 169. Guerrero J, McCall JW, Genchi C. 2002. The use of macrocyclic lactones in the control and prevention of heartworm and other parasites in dogs and cats, p 353–369. In Vercautruysse J, Rew RS (ed), *Macrocyclic lactones in antiparasitic therapy*. CABI Publishing, Oxon, United Kingdom.
 170. Guerrero J, Nelson CT, Carithers DS. 2006. Results and realistic implications of the 2004 AHS-Merial heartworm survey, p 62–63. In *Proceedings of the AAVP 51st Annual Meeting*, Honolulu, HI.
 171. Gunewardene K. 1956. Observations on the development of *Dirofilaria repens* in *Aedes (Stegomyia) albopictus* and other common mosquitoes of Ceylon. *Ceylon J. Med. Sci.* 9:45–53.
 172. Guterbock WM, Vestre WA, Tood, KS, Jr. 1981. Ocular dirofilariasis in the dog. *Mod. Vet. Pract.* 62:45–47.
 173. Gutierrez J, Paul GM. 1984. Breast nodule produced by *Dirofilaria tenuis*. *Am. J. Surg. Pathol.* 8:463–465.
 174. Harada P, et al. 1970. Electron-microscopical study on the mechanism of oogenesis in *Dirofilaria immitis*. In Sasa M (ed), *Recent advances in researches of filariasis and schistosomiasis in Japan*. Baltimore University Press, Baltimore, MD.
 175. Harris MT, Fuhrman JA. 2002. Structure and expression of chitin synthase in the parasitic nematode *Dirofilaria immitis*. *Mol. Biochem. Parasitol.* 122:231–234.
 176. Hawkins F, et al. 1975. Pulmonary dirofilariasis diagnosed by fine needle aspiration biopsy. *Acta Cytol.* 29:19–22.
 177. Hemmersbach-Miller M, Delmont J, Hours C, Brouqui P. 2005. Pseudo-tumor of the lung, a rare clinical presentation of dirofilariasis. *Presse Med.* 34:109–110.
 178. Hermsilla C, Pantchev N, Dyachenko V, Gutmann M, Bauer C. 2006. First autochthonous case of canine ocular *Dirofilaria repens* infection in Germany. *Vet. Rec.* 158:134–135.
 179. Herzberg AJ, Boyd P, Gutierrez Y. 1995. Subcutaneous dirofilariasis in Collier County, Florida, USA. *Am. J. Surg. Pathol.* 19:934–939.
 180. Hoerauf A. 2008. Filariasis: new drugs and new opportunities for lymphatic filariasis and onchocerciasis. *Curr. Opin. Infect. Dis.* 21:673–681.
 181. Huang CY, Christensen BM, Chen CC. 2005. Role of dopachrome conversion enzyme in the melanization of filarial worms in mosquitoes. *Insect Mol. Biol.* 14:675–682.
 182. Huang H, et al. 2009. Molecular characterization and phylogenetic analysis of *Dirofilaria immitis* of China based on COI and 12S rDNA genes. *Vet. Parasitol.* 160:175–179.
 183. Hussein M, Rodríguez P, Gil R, Herrero J. 2007. Pulmonary dirofilariasis. A cause of solitary pulmonary nodule. *Cir. Esp.* 82:369.
 184. Ibrahim MS, Tamashiro WK, Moraga DA, Scott AL. 1989. Antigen shedding from the surface of the infective stage larvae of *Dirofilaria immitis*. *Parasitology* 1:89–97.
 185. Infanger LC, et al. 2004. The role of phenylalanine hydroxylase in melanotic encapsulation of filarial worms in two species of mosquitoes. *Insect Biochem. Mol. Biol.* 34:1329–1338.
 186. IPCC. 2007. Climate Change 2007: synthesis report, p 104. In *Core Writing Team, Pachauri RK, Reisinger A (ed), Contribution of Working Groups I, II and III to the Fourth Assessment Report of the Intergovernmental Panel on Climate Change*. Intergovernmental Panel on Climate Change, Geneva, Switzerland.
 187. Ishihara K, Kitagawa H, Sasaky Y. 1990. Efficacy of heartworm removal

- in dogs with dirofilariar hemoglobinuria using flexible alligator forceps. *Jpn. J. Vet. Sci.* 53:591–599.
188. Jaffe JJ, Doremus HM. 1970. Metabolic patterns of *Dirofilaria immitis* microfilariae in vitro. *J. Parasitol.* 56:254–260.
 189. Jagusch MF, Roberts RM, Rea HH, Priestley DR. 1984. Human pulmonary dirofilariasis. *N. Z. Med. J.* 97:556–558.
 190. Kadispaoglu AK, Bilge FH. 1989. Partial characterization of the adsorbed protein layer on *Dirofilaria immitis* (nematode) cuticle. *Parasitol. Res.* 75:554–558.
 191. Kahn FW, Wester SM, Agger WA. 1983. Pulmonary dirofilariasis and transitional cell carcinoma. Benign lung nodules mimicking metastatic malignant neoplasms. *Arch. Intern. Med.* 143:1259–1260.
 192. Kaiser L, et al. 1992. *Dirofilaria immitis*: do filarial cyclooxygenase products depress endothelium-dependent relaxation in the in vitro rat aorta? *Exp. Parasitol.* 75:159–167.
 193. Kaiser L, Spickard RC, Sparks HV, Jr, Williams JF. 1989. *Dirofilaria immitis*: alteration of endothelium-dependent relaxation in the in vivo canine femoral artery. *Exp. Parasitol.* 69:9–15.
 194. Kaiser L, Williams JF. 1998. *Dirofilaria immitis*: heartworm infection converts histamine-induced constriction to endothelium-dependent relaxation in canine pulmonary artery. *Exp. Parasitol.* 88:146–153.
 195. Kang S. 1994. Characterization of the high mannose asparagine-linked oligosaccharides synthesized by microfilariae of *Dirofilaria immitis*. *Korean J. Parasitol.* 32:101–110.
 196. Kang S, Cummings RD, McCall JW. 1993. Characterization of the N-linked oligosaccharides in glycoproteins synthesized by microfilariae of *Dirofilaria immitis*. *J. Parasitol.* 79:815–828.
 197. Kartashev V, et al. 2011. Canine and human dirofilariasis in the Rostov Region (Southern Russia). *Vet. Med. Int.* 2011:685713.
 198. Kemmerer DW. 1998. Heartworm disease in the domestic ferret, p 87–89. In Seward RL (ed), Recent advances in heartworm disease: Symposium '98. American Heartworm Society, Batavia, IL.
 199. Kendall K, Collins GH, Pope SE. 1991. *Dirofilaria immitis* in cats from inner Sydney. *Aust. Vet. J.* 68:356–357.
 200. Kersten RC, Locastro AJ, Eberhard ML, Spaulding AG, Kulwin DR. 1994. Periorbital dirofilariasis. *Ophthalm. Plast. Reconstr. Surg.* 10:293–296.
 201. Khoramnia R, Wegner A. 2010. Images in clinical medicine: subconjunctival *Dirofilaria repens*. *N. Engl. J. Med.* 363:e37.
 202. Kito H, et al. 2001. Relaxing and contracting activities of heartworm extract on isolated canine abdominal aorta. *J. Parasitol.* 87:522–526.
 203. Klei TR, Crowell WA, Thompson PE. 1974. Ultrastructural glomerular changes associated with filariasis. *Am. J. Trop. Med. Hyg.* 23:608–618.
 204. Klotins KC, Martin SW, Bonnett BN, Peregrine AS. 2000. Canine heartworm testing in Canada: are we being effective? *Can. Vet. J.* 41:929–937.
 205. Knight DH. 1995. Guidelines for diagnosis and management of heartworm (*Dirofilaria immitis*) infection, p 879–887. In Bonagura JD (ed), Kirk's current veterinary therapy XII. Small animal practice. WB Saunders Co, Philadelphia, PA.
 206. Kochar AS. 1985. Human pulmonary dirofilariasis. Report of three cases and brief review of the literature. *Am. J. Clin. Pathol.* 84:19–23.
 207. Köhler P. 1991. The pathways of energy generation in filarial parasites. *Parasitol. Today* 7:21–25.
 208. Korkhov AP, et al. 2009. A case of the rare intraocular site of *Dirofilaria* spp. in man. *Med. Parazitol. (Mosk.)* 1:59.
 209. Korolev VA, Romashova MF. 2005. Dirofilariasis in the Autonomous Republic of Crimea. *Med. Parazitol. (Mosk.)* 1:50–51.
 210. Kozec WJ, Marroquin HF. 1977. Intracytoplasmic bacteria in *Onchocerca volvulus*. *Am. J. Trop. Med. Hyg.* 26:663–678.
 211. Kozek WJ, et al. 1995. Prevalence of canine filariae in Puerto Rico and the Caribbean, p 55–64. In Soll MD, Knight DH (ed), Proceedings of the Heartworm Symposium '95. American Heartworm Society, Batavia, IL.
 212. Kramer L, Genchi C. 2002. Feline heartworm infection: serological survey of asymptomatic cats living in northern Italy. *Vet. Parasitol.* 104:43–50.
 213. Kramer L, et al. 2008. *Wolbachia* and its influence on the pathology and immunology of *Dirofilaria immitis* infection. *Vet. Parasitol.* 158:191–195.
 214. Kramer LH, et al. 2007. Human subcutaneous dirofilariasis, Russia. *Emerg. Infect. Dis.* 13:150–152.
 215. Kramer LH, Passeri B, Corona S, Simóncini L, Casiraghi M. 2003. Immunohistochemical/immunogold detection and distribution of the endosymbiont *Wolbachia* of *Dirofilaria immitis* and *Brugia pahangi* using a polyclonal antiserum raised against WSP (*Wolbachia* surface protein). *Parasitol. Res.* 89:381–386.
 216. Kramer L, Simón F, Tamarozzi F, Genchi M, Bazzocchi C. 2005. Is *Wolbachia* complicating the pathological effects of *Dirofilaria immitis* infections? *Vet. Parasitol.* 133:133–136.
 217. Kucsera I, Szénási Z, Danka J. 2007. Review of human dirofilariosis diagnosed at the Department of Parasitology, National Center for Epidemiology, Budapest, Hungary, p 197. In Genchi C, Rinaldi L, Cringoli G (ed), *Dirofilaria immitis* and *D. repens* in dog and cat and human infections. Rolando Editore, Naples, Italy.
 218. Labarthe N, Almosny N, Guerrero J, Duque-Araújo AM. 1997. Description of the occurrence of canine dirofilariasis in the State of Rio de Janeiro, Brazil. *Mem. Inst. Oswaldo Cruz* 92:47–51.
 219. Labarthe N, Serrão ML, Melo YF, de Oliveira SJ, Lourenço-de-Oliveira R. 1998. Potential vectors of *Dirofilaria immitis* (Leidy, 1856) in Itacatiara, oceanic region of Niterói municipality, State of Rio de Janeiro, Brazil. *Mem. Inst. Oswaldo Cruz* 93:425–432.
 220. Labarthe N, Guerrero J. 2005. Epidemiology of heartworm: what is happening in South America and Mexico? *Vet. Parasitol.* 133:149–156.
 221. Lai CH, Tung KC, Ooi HW, Wang JS. 2001. Susceptibility of mosquitoes in central Taiwan to natural infections of *Dirofilaria immitis*. *Med. Vet. Entomol.* 15:64–67.
 222. Landmann F, Voronin D, Sullivan W, Taylor MJ. 2011. Anti-filarial activity of antibiotic therapy is due to extensive apoptosis after *Wolbachia* depletion from filarial nematodes. *PLoS Pathog.* 7:e1002351. doi: 10.1371/journal.ppat.1002351.
 223. Latrofa MS, et al. 2012. A duplex real-time polymerase chain reaction assay for the detection of and differentiation between *Dirofilaria immitis* and *Dirofilaria repens* in dogs and mosquitoes. *Vet. Parasitol.* 185:181–185.
 224. Latrofa MS, et al. 2012. A multiplex PCR for the simultaneous detection of species of filarioids infesting dogs. *Acta Trop.* 122:150–154.
 225. Lee AC, Atkins CE. 2010. Understanding feline heartworm infection: disease, diagnosis, and treatment. *Top. Companion Anim. Med.* 25:224–230.
 226. Lee AC, Montgomery SP, Theis JH, Blagburn BL, Eberhard ML. 2010. Public health issues concerning the widespread distribution of canine heartworm disease. *Trends Parasitol.* 26:168–173.
 227. Lee JC, Lee CY, Shin SS, Lee CG. 1996. A survey of canine heartworm infections among German shepherds in South Korea. *Korean J. Parasitol.* 34:225–231.
 228. Levy JK, et al. 2008. Infectious diseases of dogs and cats on Isabela Island, Galapagos. *J. Vet. Intern. Med.* 22:60–65.
 229. Levy JK, et al. 2007. Seroprevalence of *Dirofilaria immitis*, feline leukemia virus, and feline immunodeficiency virus infection among dogs and cats exported from the 2005 Gulf Coast hurricane disaster area. *J. Am. Vet. Med. Assoc.* 231:218–225.
 230. Levy DA, Scott LA, Hamilton RE, D'Antonio RD, Swindle MM. 1931. Dog heartworm infection potentials IgG in humans. *J. Allergy Clin. Immunol.* 71:155.
 231. Lewis R. 1986. Radiographic findings in feline dirofilariasis, p 155–161. In Proceedings of the Heartworm Symposium '86. American Heartworm Society, New Orleans, LA.
 232. Li JY, Christensen BM. 1990. Immune competence of *Aedes trivittatus* hemocytes as assessed by lecithin binding. *Int. J. Parasitol.* 76:276–278.
 233. Lichtenfels JR, Pilitt PA, Kotani L, Powers KG. 1985. Morphogenesis of development stages of *Dirofilaria immitis* (Nematoda) in the dog. *Proc. Helminthol. Soc. Wash.* 52:98–113.
 234. Lichtenfels JR, Pilitt PA, Wergin WP. 1987. *Dirofilaria immitis*: fine structure of cuticle during development in dog. *Proc. Helminthol. Soc. Wash.* 54:133–140.
 235. Licitra B, Chambers EW, Kelly R, Burkot TR. 2010. Detection of *Dirofilaria immitis* (Nematoda: Filarioidea) by polymerase chain reaction in *Aedes albopictus*, *Anopheles punctipennis*, and *Anopheles crucians* (Diptera: Culicidae) from Georgia, USA. *J. Med. Entomol.* 47:634–638.
 236. Lillibridge CD, Rudin W, Philipp MT. 1996. *Dirofilaria immitis*: ultrastructural localization, molecular characterization, and analysis of the expression of p27, a small heat shock protein homolog of nematodes. *Exp. Parasitol.* 83:30–45.
 237. Litster A, Atkins C, Atwell R. 2007. Acute death in heartworm-infected cats: unravelling the puzzle. *Vet. Parasitol.* 158:196–203.
 238. Litster A, Atwell R. 2006. Physiological and haematological findings and

- clinical observations in a model of acute systemic anaphylaxis in *Dirofilaria immitis*-sensitized cats. *Aust. Vet. J.* 84:151–157.
239. Litster AL, Atwell RB. 2008. Feline heartworm disease: a clinical review. *J. Feline Med. Surg.* 10:137–144.
 240. Liu J, et al. 2005. Serological and molecular survey of *Dirofilaria immitis* infection in stray cats in Gyeonggi province, South Korea. *Vet. Parasitol.* 130:125–129.
 241. Liu LX, Serhan CN, Weller PF. 1990. Intravascular filarial parasites elaborate cyclooxygenase-derived eicosanoids. *J. Exp. Med.* 172:993–996.
 242. Liu LX, Weller PF. 1992. Intravascular filarial parasites inhibit platelet aggregation. Role of parasite-derived prostanoids. *J. Clin. Invest.* 89:1113–1120.
 243. Loftin KM, Byford RL, Loftin MJ, Craig ME. 1995. Potential mosquito vectors of *Dirofilaria immitis* in Bernalillo County, New Mexico. *J. Am. Mosq. Control Assoc.* 11:90–93.
 244. Logar J, Novsak V, Rakovec S, Stanisa O. 2001. Subcutaneous infection caused by *Dirofilaria repens* imported to Slovenia. *J. Infect.* 42:72–74.
 245. Lok JB, Knight DH. 1998. Laboratory verification of a seasonal heartworm model, p 15–20. In Seward R, et al (ed), Recent advances in heartworm disease: Symposium '98. American Heartworm Society, Batavia, IL.
 246. Ludders JW, Grauer GF, Dubielzig RR, Ribble GA, Wilson JW. 1988. Renal microcirculatory and correlated histologic changes associated with dirofilariasis in dogs. *Am. J. Vet. Res.* 49:826–830.
 247. Magi M, et al. 2008. *Vulpes vulpes*: a possible wild reservoir for zoonotic filariae. *Vector Borne Zoonotic Dis.* 8:249–252.
 248. Mahanty S, et al. 1996. High levels of spontaneous and parasite antigen-driven interleukin-10 production are associated with antigen-specific hyporesponsiveness in human lymphatic filariasis. *J. Infect. Dis.* 173:769–773.
 249. Maki J, Yanagisawa T. 1980. Acid phosphatase activity in the nematodes, *Dirofilaria immitis* and *Angiostrongylus cantonensis* with special reference to the characters and distribution. *Parasitology* 80:23–38.
 250. Mañas F, Ferrer D, Castellà J, López-Martín, JM. 2005. Cardiopulmonary helminth parasites of red foxes (*Vulpes vulpes*) in Catalonia, north-eastern Spain. *Vet. J.* 169:118–120.
 251. Mancebo OA, Russo AM, Bulman GM, Carabajal LL, Villavicencio de Mancebo VI. 1992. *Dirofilaria immitis*: características, prevalencia y diagnóstico de la dirofilariasis en la población canina en áreas urbanas, suburbanas y rurales de la Prov. de Formosa (Argentina) y descripción de la enfermedad en el coati común (*Nasua solitaria*). *Ciencia Pet's* 8:95–117.
 252. Manfredi MT, Di Cerbo A, Genchi M. 2007. Biology of filarial worms parasitizing dogs and cats, p 39–47. In Genchi C, Rinaldi L, Cringoli G (ed), *Dirofilaria immitis* and *D. repens* in dog and cat and human infections. *Mappe parasitologica*, vol 8. Università degli Studi di Napoli Federico II, Naples, Italy.
 253. Manrique-Saide P, et al. 2010. Incrimination of the mosquito *Aedes taeniorhynchus*, as the primary vector of heartworm, *Dirofilaria immitis*, in coastal Yucatan, Mexico. *Med. Vet. Entomol.* 24:456–460.
 254. Marconcini A, Magi M, Macchioni G, Sasseti M. 1996. Filariosis in foxes in Italy. *Vet. Res. Commun.* 20:316–319.
 255. Marcos-Atxutegi C, Gabrielli S, Kramer LH, Cancrini G, Simón F. 2004. Antibody response against *Dirofilaria immitis* and the *Wolbachia* endosymbiont in naturally infected canine and human hosts, p 297–302. In Mas-Coma S (ed), Proceedings of the IX European Multicolloquium of Parasitology (EMOP IX). Editorial Medimond, Pianoro, Italy.
 256. Marcos-Atxutegi C, et al. 2003. Th1 response in BALB/c mice immunized with *Dirofilaria immitis* soluble antigens: a possible role for *Wolbachia*. *Vet. Parasitol.* 112:117–130.
 257. Marks CA, Bloomfield TE. 1998. Canine heartworm (*Dirofilaria immitis*) detected in red foxes (*Vulpes vulpes*) in urban Melbourne. *Vet. Parasitol.* 78:147–154.
 258. McCall JW. 1998. Dirofilariasis in the domestic ferret. *Clin. Tech. Small Anim. Pract.* 13:109–112.
 259. McCall JW. 2001. Experimental infections in animal models, p 147–150. In Simón F, Genchi C (ed), Heartworm infection in humans and animals. Ediciones Universidad de Salamanca, Salamanca, Spain.
 260. McCall JW, Dzimirsky TM, Plue RE, Seward L, Blair LS. 1986. Ivermectine in heartworm prophylaxis: study with experimentally induced and naturally acquired infections, p 9–14. In Otto GF (ed), Proceedings of the Heartworm Symposium '86. American Heartworm Society, Batavia, IL.
 261. McCall JW, Genchi C, Kramer LH, Guerrero J, Venco L. 2008. Heartworm disease in animals and humans. *Adv. Parasitol.* 66:193–285.
 262. McDougall LT, Magoon CC, Fritsche TR. 1992. *Dirofilaria repens* manifesting as a breast nodule: diagnostic problems and epidemiologic considerations. *Am. J. Clin. Pathol.* 97:625–630.
 263. McGarry HF, Egerton GL, Taylor MJ. 2004. Population dynamics of *Wolbachia* bacterial endosymbionts in *Brugia malayi*. *Mol. Biochem. Parasitol.* 135:57–67.
 264. McKenna PB. 2000. *Dirofilaria* infections in New Zealand. *Surveillance* 27:13–14.
 265. McLaren DJ. 1972. Ultrastructural studies on microfilariae (Nematoda: Filarioidea). *Parasitology* 65:317–332.
 266. McLaren DJ, Worms MJ, Laurence BR, Simpson MG. 1975. Microorganisms in filarial larvae (Nematoda). *Trans. R. Soc. Trop. Med. Hyg.* 69:509–514.
 267. McLeroy LW. 1998. Evaluation of melarsomine dihydrochloride for adulticidal activity against *Dirofilaria immitis* in cats with intravenously transplanted adult heartworms, p 95. MS thesis. University of Georgia, Athens, GA.
 268. McTier TL, et al. 1992. Prevention of heartworm infection in cats by treatment with ivermectin at one month post-infection, p 111–116. In Soll MD (ed), Proceedings of the Heartworm Symposium '92. American Heartworm Society, Batavia, IL.
 269. Medlock JM, Avenell D, Barrass I, Leach S. 2006. Analysis of the potential for survival and seasonal activity of *Aedes albopictus* (Diptera: Culicidae) in the United Kingdom. *J. Vector Ecol.* 31:292–304.
 270. Medlock JM, Barrass I, Kerrod E, Taylor MA, Leach S. 2007. Analysis of climatic predictions for extrinsic incubation of *Dirofilaria* in the United Kingdom. *Vector Borne Zoonotic Dis.* 7:4–14.
 271. Megat Abd Rani PA, et al. 2010. A survey of canine filarial diseases of veterinary and public health significance in India. *Parasit. Vectors* 3:30.
 272. Mejía JS, Carlow CKS. 1994. An analysis of the humoral immune response of dogs following vaccination with irradiated infective larvae of *Dirofilaria immitis*. *Parasite Immunol.* 16:157–164.
 273. Milániz de Campos JR, et al. 1997. Human pulmonary dirofilariasis: analysis of 24 cases from São Paulo, Brazil. *Chest* 112:729–733.
 274. Miliaras D, Meditskou S, Kelekb A, Papachristos I. 2010. Human pulmonary dirofilariasis: one more case in Greece suggests that *Dirofilaria* is a rather common cause of coin lesions in the lungs in endemic areas of Europe. *Int. J. Immunopathol. Pharmacol.* 23:345–348.
 275. Miyoshi T, et al. 2006. Human pulmonary dirofilariasis: a case report and review of the recent Japanese literature. *Respirology* 11:343–347.
 276. Moise NS. 1988. Echocardiography, p 113–156. In Fox PR (ed), Canine and feline cardiology. Churchill Livingstone Inc, New York, NY.
 277. Moise NS. 1991. Ecocardiografia, p 113–154. In Fox PR (ed), *Cardiologia nel cane en el gatto*. SBM Editore, Parma, Italy.
 278. Montañó JMF, Árraga de Alvarado CM, Morillo MA, Sandoval Martínez JE. 2002. Diagnóstico de la dirofilariosis canina: un estudio comparativo usando las pruebas de ELISA y WOO. *Rev. Cientif. FCV-LUZ* 5:351–357.
 279. Montoya JA, Morales M, Ferrer O, Molina JM, Corbera JA. 1998. The prevalence of *Dirofilaria immitis* in Gran Canaria, Canary Islands, Spain (1994–1996). *Vet. Parasitol.* 75:221–226.
 280. Montoya JA, Morales M, Juste MC, Corbera JA. 2007. Heartworm (*Dirofilaria immitis*) infection in dogs: current update in Spain, p 175–180. In Genchi C, Rinaldi L, Cringoli G (ed), *Dirofilaria immitis* and *D. repens* in dog and cat and human infections. Rolando Editore, Naples, Italy.
 281. Montoya-Alonso JA, et al. 2011. Current prevalence of *Dirofilaria immitis* in dogs, cats and humans from the island of Gran Canaria, Spain. *Vet. Parasitol.* 176:291–294.
 282. Montoya-Alonso JA, et al. 2010. Canine dirofilariosis caused by *Dirofilaria immitis* is a risk factor for the human population on the island of Gran Canaria, Canary Islands, Spain. *Parasitol. Res.* 107:1265–1269.
 283. Moorehouse DE, Abrahams EW, Stephens BJ. 1976. Human pulmonary dirofilariasis associated with pleural effusion. *Med. J. Aust.* 2:902–903.
 284. Moorehouse DE, Abrahams EW, Stephens BJ. 1971. Human pulmonary dirofilariasis in Queensland. *Med. J. Aust.* 2:1230–1233.
 285. Moore W, Franceschi D. 2005. PET findings in pulmonary dirofilariasis. *J. Thorac. Imaging* 20:305–306.

286. Morchón R, et al. 2007. Haplotype H1 of *Culex pipiens* implicated as a natural vector of *Dirofilaria immitis* in an endemic area of Western Spain. *Vector Borne Zoonotic Dis.* 7:653–658.
287. Morchón R, et al. 2007. iNOS expression is stimulated by the major surface protein (WSP) from *Wolbachia* symbiont bacteria of *Dirofilaria immitis* in a murine model of immunization. *Parasitol. Int.* 56:71–75.
288. Morchón R, et al. 2012. Anti-*Wolbachia* surface protein antibodies are present in the urine of dogs naturally infected with *Dirofilaria immitis* with circulating microfilariae but not in dogs with occult infections. *Vector Borne Zoonotic Dis.* 12:17–20.
289. Morchón R, et al. 2004. Specific IgG antibody response against antigens of *Dirofilaria immitis* and its *Wolbachia* endosymbiont bacterium in cats with natural and experimental infections. *Vet. Parasitol.* 125:313–321.
290. Morchón R, et al. 2010. Adult *Dirofilaria immitis* excretory/secretory antigens upregulate the production of prostaglandin E2 and downregulate monocyte transmigration in an “in vitro” model of vascular endothelial cell cultures. *Vet. Parasitol.* 170:331–335.
291. Morchón R, et al. 2009. Are microfilariae related to the production of eicosanoids in dogs naturally infected with *Dirofilaria immitis*? *Rev. Iber. Parasitol.* 1:21–24.
292. Morchón R, et al. 2007. Dogs with patent *Dirofilaria immitis* infection have higher expression of circulating IL-4, IL-10 and iNOS mRNA than those with occult infection. *Vet. Immunol. Immunopathol.* 115:184–188.
293. Morchón R, López-Belmonte J, Rodríguez-Barbero A, Simón F. 2006. High levels of serum thromboxane B2 are generated during human pulmonary dirofilariasis. *Clin. Vaccine Immunol.* 13:1175–1176.
294. Morchón R, Moya I, González-Miguel J, Montoya MN, Simón F. 2009. Zoonotic infections in La Rioja, Northern Spain. *Epidemiol. Infect.* 21:1–4.
295. Morchón R, et al. 2007. Changes in the levels of eicosanoids in cats naturally and experimentally infected with *Dirofilaria immitis*. *Vet. Parasitol.* 147:271–275.
296. Morchón R, Rodríguez-Barbero A, Velasco S, López-Belmonte J, Simón F. 2008. Vascular endothelial cell activation by adult *Dirofilaria immitis* antigens. *Parasitol. Int.* 57:441–446.
297. Morini S, Venco L, Fagioli P, Genchi C. 1998. Surgical removal of heartworms versus melarsomine treatment of naturally-infected dogs with risk of thromboembolisms, p 235–240. *In* Seward L (ed), *Proceedings of the American Heartworm Symposium '98*. American Heartworm Society, Batavia, IL.
298. Morrow DA, Lemos JA. 2007. Benchmarks for the assessment of novel cardiovascular biomarkers. *Circulation* 115:949–952.
299. Mulanovich EA, Mulanovich VE, Rolston KH. 2008. A case of *Dirofilaria* pulmonary infection coexisting with lung cancer. *J. Infect.* 56:241–243.
300. Mumtaz H, Ozdemir A, Schaefer RC. 2004. Case of the month. A case report of human pulmonary dirofilariasis in Arkansas. *J. Ark. Med. Soc.* 100:240–242.
301. Muro A, Cordero M. 2001. Clinical aspects and diagnosis of human pulmonary dirofilariasis, p 191–202. *In* Simón F, Genchi C (ed), *Heartworm infection in humans and animals*. Ediciones Universidad de Salamanca, Salamanca, Spain.
302. Muro A, Genchi C, Cordero M, Simón F. 1999. Human dirofilariasis in the European Union. *Parasitol. Today* 15:386–389.
303. Narine K, Brennan B, Gilfillan I, Hodge A. 1999. Pulmonary presentation of *Dirofilaria immitis* (canine heartworm) in man. *Eur. J. Cardiothorac. Surg.* 16:475–477.
304. Navarrete AR. 1972. Pulmonary dirofilariasis. *Chest* 61:51–54.
305. Negri I, et al. 2010. Sex and stripping. The key to the intimate relationship between *Wolbachia* and host? *Commun. Integr. Biol.* 3:110–115.
306. Nelson CT, et al. 2005. 2005 guidelines for the diagnosis, prevention and management of heartworm (*Dirofilaria immitis*) infection in dogs. *Vet. Parasitol.* 133:255–266.
307. Nelson CT, et al. 2007. Guidelines for the diagnosis, treatment and prevention of heartworm (*Dirofilaria immitis*) in cats. *American Heartworm Society*, Wilmington, DE. <http://www.heartwormsociety.org/>.
308. Nelson TA, Gregory DG, Laursen JR. 2003. Canine heartworms in coyotes in Illinois. *J. Wildl. Dis.* 39:593–599.
309. Newcombe KM, Ryan WG. 2002. Prevalence of feline heartworm disease—a global review. *In* *Proceedings of the WSAVA*, Granada, Spain.
310. Nogami S, Sato T. 1997. Prevalence of *Dirofilaria immitis* infection in cats in Saitama, Japan. *J. Vet. Med. Sci.* 59:869–871.
311. O'Brien PJ. 2008. Cardiac troponin is the most effective translational safety biomarker for myocardial injury in cardiotoxicity. *Toxicology* 245:206–218.
312. Oge H, Doğanay A, Oge S, Yildirim A. 2003. Prevalence and distribution of *Dirofilaria immitis* in domestic dogs from Ankara and vicinity in Turkey. *Dtsch. Tierärztl. Wochenschr.* 110:69–72.
313. Oleaga A, Pérez-Sánchez R, Pagés E, Marcos-Atxutegi C, Simón F. 2009. Identification of immunoreactive proteins from the dog heartworm (*Dirofilaria immitis*) differentially recognized by the sera from dogs with patent or occult infections. *Mol. Biochem. Parasitol.* 166:134–141.
314. Orihel TC, Ash LR. 1995. Parasites in human tissue, p 203. *American Society of Clinical Pathologists Press*, Chicago, IL.
315. Orihel TC, Eberhard ML. 1998. Zoonotic filariasis. *Clin. Microbiol. Rev.* 11:366–381.
316. Osborne J, Devaney E. 1999. Interleukin-10 and antigen-presenting cells actively suppress Th1 cells in BALB/c mice infected with the filarial parasite *Brugia pahangi*. *Infect. Immun.* 67:1599–1605.
317. Otranto D, et al. 2011. Human intraocular filariasis caused by *Dirofilaria* sp. nematode, Brazil. *Emerg. Infect. Dis.* 17:863–866.
318. Otto GF. 1972. Epizootiology of canine heartworm disease, p 148. *In* Bradley RE, Pacheco G (ed), *Canine heartworm disease—the current knowledge*. Proceedings of the 2nd University of Florida Symposium on Canine Heartworm Disease. University of Florida, Gainesville, FL.
319. Overgaauw PA, Van Dijk EP. 2009. A worm infection in the skin of a dog. First autochthonous *Dirofilaria repens* infection of a dog in the Netherlands. *Tijdschr. Diergeneesk.* 134:936–938.
320. Owhashi M, et al. 1993. Molecular cloning and characterization of a novel neutrophil chemotactic factor from a filarial parasite. *Mol. Immunol.* 30:1315–1320.
321. Paes-de-Almeida EC, Ferreira AMR, Labarthe NV, Caldas MLR, McCall JW. 2003. Kidney ultrastructural lesions in dogs experimentally infected with *Dirofilaria immitis* (Leidy, 1856). *Vet. Parasitol.* 113:157–168.
322. Page AP, Johnstone IL. 2005. The cuticle. *In* *Wormbook*. The online review of *C. elegans* biology. <http://www.wormbook.org/>.
323. Pampiglione S, Bortoletti G, Gustinelli A. 2004. Two new human cases of dirofilariasis in Sardinia. *Parassitologia* 46:303–305.
324. Pampiglione S, Canestri Trotti G, Rivasi F. 1995. Human dirofilariasis due to *Dirofilaria (Nochtiella) repens*: a review of world literature. *Parassitologia* 37:149–193.
325. Pampiglione S, Fioravanti ML, Piccolotti D, Pizzicannella G, Reale D. 2002. Human dirofilariasis in Italy: a new case in the spermatic cord. *Parassitologia* 44:93–96.
326. Pampiglione S, Orihel TC, Gustinelli A, Gatzemeier W, Villani L. 2005. An unusual parasitological finding in a subcutaneous mammary nodule. *Pathol. Res. Pract.* 201:475–478.
327. Pampiglione S, Rivasi F. 2007. Human dirofilariasis to *Dirofilaria (Nochtiella) repens*: an update of world literature from 1995–2000, p 83–116. *In* Genchi C, Rinaldi L, Cringoli G (ed), *Dirofilaria immitis* and *D. repens* in dog and cat and human infections. Rolando Editore, Naples, Italy.
328. Pampiglione S, Rivasi F. 2000. Human dirofilariasis due to *Dirofilaria (Nochtiella) repens*: an update of world literature from 1995 to 2000. *Parassitologia* 42:235–242.
329. Pampiglione S, et al. 2001. Dirofilariasis due to *Dirofilaria repens* in Italy, an emergent zoonosis: report of 60 new cases. *Histopathology* 38:344–354.
330. Pampiglione S, Rivasi F, Gustinelli A. 2009. Dirofilarial human cases in the Old World, attributed to *Dirofilaria immitis*: a critical analysis. *Histopathology* 54:192–204.
331. Pampiglione S, Rivasi F, Vakalis N. 2000. Human pulmonary dirofilariasis: the first case observed in Greece. *Ann. Pathol.* 20:626–628.
332. Pantchev N, et al. 2009. Current surveys on the prevalence and distribution of *Dirofilaria* spp. in dogs in Germany. *Parasitol. Res.* 105:63–74.
333. Papazahariadou MG, Koutinas AF, Rallis TS, Haralabidis ST. 1994. Prevalence of microfilaraemia in episodic weakness and clinically normal dogs belonging to hunting breeds. *J. Helminthol.* 68:243–245.
334. Patnaik MM. 1989. On filarial nematodes in domestic animals in Orissa. *Indian Vet. J.* 66:573–574.
335. Perera L, Muro A, Cordero M, Villar E, Simón F. 1994. Evaluation of a 22 kDa *Dirofilaria immitis* antigen for the immunodiagnosis of human pulmonary dirofilariasis. *Trop. Med. Parasitol.* 45:249–252.
336. Perera L, Perez-Arellano JL, Cordero M, Simón F, Muro A. 1998.

- Utility of antibodies against a 22 KD molecule of *Dirofilaria immitis* in the diagnosis of human pulmonary dirofilariasis. *Trop. Med. Int. Health* 3:151–155.
337. Pérez LC, Arce JD. 2007. Nódulos parasitarios cutáneos: estudio ultrasonográfico de tres casos poco frecuentes en la edad pediátrica. *Rev. Chil. Radiol.* 13:163–168.
 338. Peribáñez MA, et al. 2001. Histochemical differentiation of *Dirofilaria immitis*, *Dirofilaria repens* and *Acanthocheilonema dracunculoides* microfilariae by staining with a commercial kit, Leucognost-SP. *Vet. Parasitol.* 102:173–175.
 339. Petruschke G, Rossi L, Genchi C, Pollono F. 2001. Canine dirofilariasis in the canton of Ticino and in the neighboring areas of northern Italy. *Schweiz. Arch. Tierheilkd.* 143:141–147.
 340. Philipp M, Davis TB. 1986. Biochemical and immunologic characterization of a major surface antigen of *Dirofilaria immitis* infective larvae. *J. Immunol.* 136:2621–2627.
 341. Pónyai K, et al. 2007. *Dirofilaria repens* infection case in Hungary: a case report. *J. Dtsch. Dermatol. Ges.* 4:1051–1053.
 342. Poole CB, et al. 1992. Cloning of a cuticular antigen that contains multiple tandem repeats from the filarial parasite *Dirofilaria immitis*. *Proc. Natl. Acad. Sci. U. S. A.* 89:5986–5990.
 343. Poppert S, et al. 2009. *Dirofilaria repens* infection and concomitant meningoencephalitis. *Emerg. Infect. Dis.* 15:1844–1846.
 344. Pou-Barreto C, et al. 2008. Galectin and aldolase-like molecules are responsible for the specific IgE response in humans exposed to *Dirofilaria immitis*. *Parasite Immunol.* 30:596–602.
 345. Prieto G, Cancrini G, Muro A, Genchi C, Simón F. 2000. Seroepidemiology of *Dirofilaria immitis* and *Dirofilaria repens* in humans from three areas of Southern Europe. *Res. Rev. Parasitol.* 60:95–98.
 346. Prieto G, Ceciliani F, Venco L, Morchón R, Simón F. 2002. Feline dirofilariasis: antibody response to antigenic fractions containing specific 20 to 30 kDa polypeptides from the adult *Dirofilaria immitis* somatic antigen. *Vet. Parasitol.* 103:341–353.
 347. Prieto G, et al. 2001. IgG response against infective larvae of *Dirofilaria immitis* in experimentally infected cats. *Vet. Res.* 32:93–96.
 348. Prieto G, Simón F, Genchi C, McCall JW, Venco L. 1999. Utility of adult antigens of *Dirofilaria immitis* for the early detection of dirofilariasis and for the evaluation of chemoprophylactic treatment in experimentally infected cats. *Vet. Parasitol.* 86:5–13.
 349. Rapti D, Rehbein S. 2010. Seroprevalence of canine heartworm (*Dirofilaria immitis*) infection in Albania. *Parasitol. Res.* 107:481–485.
 350. Ravichandran M, Mahanty S, Kumaraswami V, Nutman TB, Jayaraman K. 1997. Elevated IL-10 mRNA expression and downregulation of Th1-type cytokines in microfilaraemic individuals with *Wuchereria bancrofti* infection. *Parasite Immunol.* 19:69–77.
 351. Rawlings CA. 1986. Heartworm disease in dogs and cats, p 329. WB Saunders Co, Philadelphia, PA.
 352. Reiter P. 1998. *Aedes albopictus* and the world trade in used tires, 1988–1995: the shape of things to come? *J. Am. Mosq. Control Assoc.* 14:83–94.
 353. Rena O, Leutner M, Casadio C. 2002. Human pulmonary dirofilariasis: uncommon cause of pulmonary coin-lesion. *Eur. J. Cardiothorac. Surg.* 22:157–159.
 354. Richer JK, Hunt WG, Sakanari JA, Grieve RB. 1993. *Dirofilaria immitis*: effect of fluoromethyl ketone cysteine protease inhibitors on the third- to fourth-stage molt. *Exp. Parasitol.* 76:221–231.
 355. Richer JK, Sakanari JA, Frank GR, Grieve RB. 1992. *Dirofilaria immitis*: proteases product by third- and fourth-stage larvae. *Exp. Parasitol.* 75:213–222.
 356. Rinaldi L, Genchi C, Musella V, Genchi M, Cringoli G. 2006. Geographical information systems as a tool in the control of heartworm infections in dogs and cats. *Vet. Parasitol.* 176:286–290.
 357. Rivasi F, Pampiglione S, Boldorini R, Cardinale L. 2006. Histopathology of gastric and duodenal *Strongyloides stercoralis* locations in fifteen immunocompromised subjects. *Arch. Pathol. Lab. Med.* 130:1792–1798.
 358. Rodrigues-Silva R, Guerra RJ, De Almeida FB, Machado-Silva JR, De Paiva DD. 2004. Human pulmonary dirofilariasis at Rio de Janeiro, Brazil: a case report. *Rev. Soc. Med. Bras. Trop.* 37:56–59.
 359. Roiz D, RosÀ R, Arnoldi D, Rizzoli A. 2007. Effects of temperature and rainfall on the activity and dynamics of host-seeking *Aedes albopictus* females in northern Italy. *Vector Borne Zoonotic Dis.* 10:811–816.
 360. Rojo-Vázquez FA, Ortega-Mora LM, Ródenas A, Guerrero J. 1988. Prevalence of infestation by *Dirofilaria immitis* in Spain. *Momentum* 3:9–10.
 361. Romi R, Severini F, Toma L. 2008. Cold acclimation and overwintering of female *Aedes albopictus* in Roma. *J. Am. Mosq. Control Assoc.* 22:149–151.
 362. Roncalli RA, Yamane Y, Nagata T. 1998. Prevalence of *Dirofilaria immitis* in cats in Japan. *Vet. Parasitol.* 75:81–89.
 363. Rossi MI, et al. 2010. Effects of doxycycline on the endosymbiont *Wolbachia* in *Dirofilaria immitis* (Leidy, 1856)-naturally infected dogs. *Vet. Parasitol.* 174:119–123.
 364. Ruiz-Moreno JM, et al. 1998. Subconjunctival infection with *Dirofilaria repens*: serological confirmation of cure following surgery. *Arch. Ophthalmol.* 116:1370–1372.
 365. Russell RC, Webb CE, Davies N. 2005. *Aedes aegypti* (L.) and *Aedes polynesiensis* Marks (Diptera: Culicidae) in Moorea, French Polynesia: a study of adult population structures and pathogen (*Wuchereria bancrofti* and *Dirofilaria immitis*) infection rates to indicate regional and seasonal epidemiological risk for dengue and filariasis. *J. Med. Entomol.* 42:1045–1056.
 366. Russell RC, Geary MJ. 1996. The influence of microfilarial density of dog heartworm *Dirofilaria immitis* on infection rate and survival of *Aedes notoscriptus* and *Culex annulirostris* from Australia. *Med. Vet. Entomol.* 10:29–34.
 367. Sacks BN, Caswell-Chen EP. 2003. Reconstructing the spread of *Dirofilaria immitis* in California coyotes. *In. J. Parasitol.* 89:319–323.
 368. Sako T, et al. 2000. Human pulmonary dirofilariasis presenting as a small nodule with a cavity. *J. Med. Invest.* 47:161–163.
 369. Sala A, Folco G. 2001. Neutrophils, endothelial cells and cysteinyl leukotrienes: a new approach to neutrophil-dependent inflammation? *Biochem. Biophys. Res. Commun.* 283:1003–1006.
 370. Salfelder K, Dávila de Arriaga A, Rujano J. 1976. Caso humano de dirofilariasis pulmonar. *Acta Med. Venez.* 23:87–90.
 371. Santa-Ana M, Khadem M, Capela R. 2006. Natural infection of *Culex theileri* (Diptera: Culicidae) with *Dirofilaria immitis* (Nematoda: Filarioidea) on Madeira Island, Portugal. *J. Med. Entomol.* 43:104–106.
 372. Santamaria B, Cordero M, Muro A, Simón F. 1995. Evaluation of *Dirofilaria immitis* excretory/secretory products for seroepidemiological studies on human dirofilariasis. *Parasite* 2:269–273.
 373. Sato K, Yamaguchi H, Waki S, Suzuki M, Nagai Y. 1995. *Dirofilaria immitis*: immunohistochemical localization of acid proteinase in the adult worm. *Exp. Parasitol.* 81:63–71.
 374. Sato M, Koyama A, Iwai K, Kawabata Y, Kojima S. 1985. Human pulmonary dirofilariasis with special reference to the ELISA for the diagnosis and follow-up study. *Z. Parasitenkd.* 71:561–563.
 375. Scaffner F, Karch S. 2000. First report of *Aedes albopictus* (Skuse, 1984) in metropolitan France. *C. R. Acad. Sci. III* 323:373–375.
 376. Scala A, Atzori F, Varcasia A, Grippa G, Genchi C. 2004. Filariasis in Sardinia: epidemiological updating (1998–2004). *Atti SISVET* 58:120–122.
 377. Scarzi M. 1995. Cutaneous dirofilariasis in dogs. *Obiettivi Doc. Vet.* 16:11–15.
 378. Scherr BA, Scherr GH. 1983. How many humans have canine heartworm? *Diagn. Med.* 1983:95–96.
 379. Schmidt LH, et al. 2011. Pulmonary dirofilariasis in a Caucasian patient with metastasised osteosarcoma in a non-endemic European region. *Thorax* 66:270.
 380. Scoles GA, Dickson SL, Blackmore MS. 1993. Assessment of *Aedes sierrensis* as a vector of canine heartworm in Utah using a new technique for determining the infectivity rate. *J. Am. Mosq. Control Assoc.* 9:88–90.
 381. Scott AL, et al. 1988. *Dirofilaria immitis*: biochemical and immunological characterization of the surface antigens from adult parasites. *Exp. Parasitol.* 67:307–323.
 382. Scott AL, Ibrahim MS, Tamashiro WK. 1990. Surface-associated antigens of second, third and fourth stage larvae of *Dirofilaria immitis*. *Acta Trop.* 47:339–353.
 383. Segovia JM, Torres J, Miquel J, Llana L, Feliu C. 2001. Helminths in the wolf, *Canis lupus*, from north-western Spain. *J. Helminthol.* 75:183–192.
 384. Selcer BA, Newell SM, Mansour AE, McCall JW. 1996. Radiographic and 2-D echocardiographic findings in eighteen cats experimentally exposed to *D. immitis* via mosquito bites. *Vet. Radiol. Ultrasound* 37:37–44.
 385. Shea C, Hough D, Xiao J, Tzertzinis G, Maina CV. 2004. An rxr/usp

- homolog from the parasitic nematode, *Dirofilaria immitis*. Gene 324: 171–182.
386. Shea C, Richer J, Tzertzinis G, Maina CV. 2010. An EcR homolog from the filarial parasite, *Dirofilaria immitis* requires a ligand-activated partner for transactivation. Mol. Biochem. Parasitol. 171:55–63.
 387. Siepmann S, Wannke B, Neumann D, Rohrbach JM. 2005. Subcutaneous tumor of the lower eyelid: a potential manifestation of a *Dirofilaria repens* infection. Eur. J. Ophthalmol. 15:129–131.
 388. Simón F, Genchi C. 2000. Dirofilariasis and other zoonotic filariases: an emerging public health problem in developed countries. Res. Rev. Parasitol. 60:1–16.
 389. Simón F, Genchi C, Prieto G, Allende E. 2001. Immunity in the vertebrate hosts, p 218. In Simón F, Genchi C (ed), Heartworm infection in humans and animals. Ediciones Universidad de Salamanca, Salamanca, Spain.
 390. Simón F, et al. 2007. Immunopathology of *Dirofilaria immitis* infection. Vet. Res. Commun. 31:161–171.
 391. Simón F, López-Belmonte J, Marcos-Atxutegi C, Morchón R, Martín-Pacho JR. 2005. What is happening outside North America regarding human dirofilariasis? Vet. Parasitol. 133:181–189.
 392. Simón F, Morchón R, González-Miguel J, Rodes-Moltó D. 2009. Dirofilariosis canina en La Coruña, Galicia. Argos 106:10–12.
 393. Simón F, Morchón R, González-Miguel J, Marcos-Atxutegi C, Siles-Lucas M. 2009. What is new about animal and human dirofilariosis? Trends Parasitol. 25:404–409.
 394. Simón F, et al. 2008. *Dirofilaria immitis* and *Wolbachia*-derived antigens: its effect on endothelial mammal cells. Vet. Parasitol. 158:223–231.
 395. Simón F, Muro-Alvarez A, Cordero-Sánchez M, Martín-Martín J. 1991. A seroepidemiologic survey of human dirofilariosis in Western Spain. Trop. Med. Parasitol. 42:106–108.
 396. Simón F, et al. 2003. Immunoglobulin G antibodies against the endosymbionts of filarial nematodes (*Wolbachia*) in patients with pulmonary dirofilariosis. Clin. Diagn. Lab. Immunol. 10:180–181.
 397. Simón F, et al. 1997. Human humoral immune response to *Dirofilaria* species. Parasitologia 39:397–400.
 398. Simsek S, Utuk AE, Koroglu E, Rishniv M. 2008. Serological and molecular studies on *Dirofilaria immitis* in dogs from Turkey. Int. J. Helminthol. 82:181–186.
 399. Sironi M, et al. 1995. Molecular evidence of close relative of the arthropod endosymbiont *Wolbachia* in a filarial worm. Mol. Biochem. Parasitol. 74:223–227.
 400. Skidmore JP, Dooley PD, Dewitt C. 2000. Human extrapulmonary dirofilariosis in Texas. South. Med. J. 93:1009–1010.
 401. Slocombe JO. 1989. Heartworm in dogs in Canada in 1989. Can. Vet. J. 31:499–505.
 402. Slocombe JO, Villeneuve A. 1993. Heartworm in dogs in Canada in 1991. Can. Vet. J. 34:630–633.
 403. Song KH, et al. 2003. Seroprevalence of canine dirofilariosis in South Korea. Vet. Parasitol. 114:231–236.
 404. Stringfellow GJ, Francis IC, Coroneo MT, Walker J. 2002. Orbital dirofilariosis. Clin. Exp. Ophthalmol. 30:378–380.
 405. Sun S, Sugane K. 1992. Immunodiagnosis of human dirofilariosis by enzyme linked immunosorbent assay using recombinant DNA-derived fusion protein. J. Helminthol. 66:220–226.
 406. Supakorndej P, Lewis RE, McCall JW, Dzimiński MT, Holmes RA. 1995. Radiographic and angiographic evaluations of ferrets experimentally infected with *Dirofilaria immitis*. Vet. Radiol. Ultrasound 36:23–29.
 407. Supakorndej P, et al. 1992. Biology, diagnosis and prevention of heartworm infection in ferrets, p 60–69. In Soll MD (ed), Proceedings of the Heartworm Symposium '92. American Heartworm Society, Batavia, IL.
 408. Supriaga VG, et al. 2011. Dirofilariosis in the Moscow Region, a low disease transmission risk area. Med. Parazitol. (Mosk.) 1:3–7.
 409. Svobodova V, Misonva P. 2005. The potential risk of *Dirofilaria immitis* becoming established in the Czech Republic by imported dogs. Vet. Parasitol. 128:137–140.
 410. Svobodova Z, Svobodova V, Genchi C. 2007. *Dirofilaria repens* infection in dogs in the Czech Republic, p 199–200. In Genchi C, Rinaldi L, Cringoli G (ed), *Dirofilaria immitis* and *D. repens* in dog and cat and human infections. Rolando Editore, Naples, Italy.
 411. Syed S, Xiao S, Schnadig VJ. 2002. Pathologic quiz case. Adolescent girl presenting with solitary pulmonary nodule. Arch. Pathol. Lab. Med. 126: 227–228.
 412. Szénási Z, et al. 2008. Human dirofilariosis in Hungary: an emerging zoonosis in central Europe. Wien. Klin. Wochenschr. 120:96–102.
 413. Tabachnick WJ. 2010. Challenges in predicting climate and environmental effects on vector-borne disease epizootics in a changing world. J. Exp. Biol. 213:946–954.
 414. Tamarozzi F, et al. 2011. Onchocerciasis: the role of *Wolbachia* bacterial endosymbionts in parasite biology, disease pathogenesis, and treatment. Clin. Microbiol. Rev. 24:459–468.
 415. Tamashiro WK, Powers KG, Levy DA, Scott AL. 1985. Quantitative and qualitative changes in the humoral response of dogs through the course of infection with *Dirofilaria immitis*. Am. J. Trop. Med. Hyg. 34: 292–301.
 416. Tanaka K, Atwell RB. 1991. The humoral response in natural *Dirofilaria immitis* infections in dogs. Aust. Vet. J. 68:396–399.
 417. Tarello W. 2011. Clinical aspects of dermatitis associated with *Dirofilaria repens* in pets: a review of 100 canine and 31 feline cases (1990–2010) and a report of a new clinic case imported from Italy to Dubai. J. Parasitol. Res. 2011:578385. doi:10.1155/2011/578385.
 418. Tarello W. 2010. Clinical aspects of dermatitis associated with *Dirofilaria repens* in pets. In Dermatitis linked with helminthic infections. Meril Pre-Congress of the ESVD-ECVD Meeting, Florence, Italy.
 419. Tarello W. 2002. Dermatitis associated with *Dirofilaria (Nochtiella) repens* microfilariae in dogs from central Italy. Acta Vet. Hung. 50:63–78.
 420. Tarello W. 2002. Dermatitis associated with *Dirofilaria repens* microfilariae in a dog in Dubai. Vet. Rec. 151:738–739.
 421. Taylor MJ, et al. 2001. *Wolbachia* bacteria in filarial immunity and disease. Parasite Immunol. 23:401–409.
 422. Taylor MJ, Hoerauf A. 1999. *Wolbachia* bacteria of filarial nematodes. Parasitol. Today 15:437–442.
 423. Theis JH. 2005. Public health aspects of dirofilariosis in the United States. Vet. Parasitol. 133:157–180.
 424. Theis JH, Kovaltchouk JG, Fujioka KK, Saviskas B. 2000. Vector competence of two species of mosquitoes (Diptera: Culicidae) from southern California for *Dirofilaria immitis* (Filariidae: Onchocercidae). J. Med. Entomol. 37:295–297.
 425. Tithof PK, et al. 1994. *Dirofilaria immitis*: depression of endothelium-dependent relaxation of canine femoral artery seen in vivo does not persist in vitro. Exp. Parasitol. 79:159–165.
 426. Traversa D, Di Cesare A, Conboy G. 2010. Canine and feline cardiopulmonary parasitic nematodes in Europe: emerging and underestimated. Parasit. Vectors 23:3–62.
 427. Trenberth KE. 2005. Global change: the ocean is warming, isn't it? Nature 465:304.
 428. Tripp C, et al. 1998. *Dirofilaria immitis*: molecular cloning and expression of a cDNA encoding a selenium-independent secreted glutathione peroxidase. Exp. Parasitol. 88:43–50.
 429. Turner JD, et al. 2009. *Wolbachia* lipoprotein stimulates innate and adaptive immunity through Toll-like receptors 2 and 6 to induce disease manifestations of filariosis. J. Biol. Chem. 284:22364–22378.
 430. Ueda T, Sawada T. 1968. Fatty acid and sugar compositions of helminths. Jpn. J. Exp. Med. 38:145–147.
 431. Venco L. 1996. Approccio diagnostico alla filariosi cardiopolmonare felina, p 89–97. In Atti del 30th Congresso di Medicina Felina. Editorial Scivac, Cremona, Italy.
 432. Venco L. 2007. Heartworm (*Dirofilaria immitis*) disease in dogs, p 117–125. In Genchi C, Rinaldi L, Cringoli G (ed), *Dirofilaria immitis* and *D. repens* in dog and cat and human infections. Rolando Editore, Naples, Italy.
 433. Venco L, Furlanello F, Vezzoni A. 1998. Orientamenti terapeutici, p 198. In Genchi C, Venco L, Vezzoni A (ed), La filariosi cardiopolmonare del cane e del gatto. Editorial Scivac, Cremona, Italy.
 434. Venco L, Genchi C. 2011. La dirofilariosis en el gato y en el hurón, p 61–82. In Simón F, Genchi C, Venco L, Montoya MN (ed), La filariosis en las especies domésticas y en el hombre. Meril Laboratorios, Barcelona, Spain.
 435. Venco L, Genchi C, Simón F. 2011. La filariosis cardiopolmonar (*Dirofilaria immitis*) en el perro, p 19–60. In Simón F, Genchi C, Venco L, Montoya MN (ed), La filariosis en las especies domésticas y en el hombre. Meril Laboratorios, Barcelona, Spain.
 436. Venco L, Genchi C, Vigevani Colson P, Kramer L. 2003. Relative utility of echocardiography, radiography, serologic testing and microfilariae counts to predict adult worm burden in dogs naturally infected with heartworms, p 111–124. In Seward RL, Knight DH (ed), Recent advances

- in heartworm disease: American Heartworm Society Symposium '01. American Heartworm Society, Batavia, IL.
437. Venco L, Ghelfi E, Calzolari D, Morini D. 1996. Tecniche diagnostiche strumentali (radiologia, elettrocardiografia, ecografia) in corso di filariosi cardiopolmonare del gatto. *Veterinaria* 1:23–27.
 438. Venco L, McCall JW, Guerrero J, Genchi C. 2004. Efficacy of long-term monthly administration of ivermectin on the progress of naturally acquired heartworm infection in dogs. *Vet. Parasitol.* 124:259–268.
 439. Venco L, Torti E, Biolzi R. 2006. La filariosi cardiopolmonare nel gatto. *Sett. Vet.* 527:23–24.
 440. Venco L, Vezzoni A. 2001. Heartworm (*Dirofilaria immitis*) disease in dogs and cats, p 161–177. In Simón F, Genchi C (ed), Heartworm infection in humans and animals. Ediciones Universidad de Salamanca, Salamanca, Spain.
 441. Vezzani D, et al. 2011. Epidemiology of canine heartworm in its southern distribution limit in South America: risk factors, inter-annual trend and spatial patterns. *Vet. Parasitol.* 176:240–249.
 442. Vezzani D, Eiras FD, Wisnivesky C. 2006. Dirofilariasis in Argentina: historical review and first report of *Dirofilaria immitis* in a natural mosquito population. *Vet. Parasitol.* 136:259–273.
 443. Vezzoni A, Venco L. 1998. Aspetti radiografici, p 198. In Genchi C, Venco L, Vezzoni A (ed), La filariosi cardiopolmonare del cane e del gatto. Editorial Scivac, Cremona, Italy.
 444. Vezzoni A, Venco L. 1998. Patogenesi, p 85–112. In Genchi C, Venco L, Vezzoni A (ed), La filariosi cardiopolmonare del cane e del gatto, Editorial Scivac, Cremona, Italy.
 445. Vieira C, et al. 1998. Dirofilaria immitis in Tikuna Indians and their dogs in the Colombian Amazon. *Ann. Trop. Med. Parasitol.* 92:123–125.
 446. Volkman L, Fischer K, Taylor M, Hoerauf A. 2003. Antibiotic therapy in murine filariasis (*Litomosoides sigmodontis*): comparative effects of doxycycline and rifampicin on *Wolbachia* and filarial viability. *Trop. Med. Int. Health* 8:392–401.
 447. Wakelin D. 1984. Immunity to parasites: how parasitic infections are controlled, 2nd ed. Cambridge University Press, Cambridge, United Kingdom.
 448. Wand A, Kasirajan LP, Sridhar S. 2000. Solitary pulmonary nodule due to dirofilariasis. *J. Thorac. Imaging* 15:198–200.
 449. Weil GH, Ottesen EA, Powers KC. 1981. *Dirofilaria immitis*: parasite-specific humoral and cellular immune responses in experimentally infected dogs. *Exp. Parasitol.* 51:80–86.
 450. Weissman BW. 1992. Raccoon heartworm causing a facial mass. *South. Med. J.* 85:845–846.
 451. Werth JA, Izzat NN, McClarin WM. 1971. Report of case in Texas. Subcutaneous nodules caused by *Dirofilaria tenuis*. *Tex. Med.* 67:86–88.
 452. Wixcom MJ, Green SP, Corwin RM, Fritzell EK. 1991. *Dirofilaria immitis* in coyotes and foxes in Missouri. *J. Wildl. Dis.* 27:166–169.
 453. Wu CC, Fan PC. 2003. Prevalence of canine dirofilariasis in Taiwan. *J. Helminthol.* 77:83–88.
 454. Wu M, et al. 2004. Phylogenomics of the reproductive parasite *Wolbachia pipiensis* wMel: a streamlined genome overrun by mobile genetic elements. *PLoS Biol.* 2:e69. doi:10.1371/journal.pbio.0020069.
 455. Yaman M, Guzel M, Koltas IS, Dermikazik M, Aktas H. 2009. Prevalence of *Dirofilaria immitis* in dogs from Hatay province, Turkey. *In. J. Helminthol.* 83:255–260.
 456. Yanagisawa T, Koyama T. 1970. Glucose utilization, lactic acid production and glycogen content of ligated and non-ligated *Dirofilaria immitis* and distribution of acid phosphatase activity, p 22–23. In The United States-Japan Cooperative Medical Science Program, the Joint Conference of Parasitic Diseases. Lake Yamanaka, Yamanashi, Japan.
 457. Yang Z, Eton D, Zheng F, Livingstone AS, Yu H. 2005. Effect of tissue plasminogen activator on vascular smooth muscle cells. *J. Vasc. Surg.* 42:532–538.
 458. Yates DM, Wolstenholme AJ. 2004. An ivermectin-sensitive glutamate-gated chloride channel subunit from *Dirofilaria immitis*. *Int. J. Parasitol.* 34:1075–1081.
 459. Yildirim A, Ica A, Atalay O, Duzlu O, Inci A. 2007. Prevalence and epidemiological aspects of *Dirofilaria immitis* in dogs from Kayseri Province, Turkey. *Res. Vet. Sci.* 82:358–363.
 460. Yildirim A, et al. 2011. *Aedes vexans* and *Culex pipiens* as the potential vectors of *Dirofilaria immitis* in Central Turkey. *Vet. Parasitol.* 178:143–147.
 461. Zarnowska-Prymek H, Cielecka D, Salamatin R. 2008. Dirofilariasis—*Dirofilaria repens*—first time described in Polish patients. *Przegl. Epidemiol.* 62:547–551.
 462. Zimmerman GL, Knapp SE, Foreyt WJ, Erekson NT, Mackenzie G. 1992. Heartworm infections in dogs in Northwestern United States and British Columbia, Canada, p 15–20. In Soll MD (ed), Proceedings of the Heartworm Symposium '92. American Heartworm Society, Batavia, IL.
 463. Zipfel PF, Schrum S, Bialonski A, Büttner DW. 1998. The peroxidoxin 2 protein of the human parasite *Onchocerca volvulus*: recombinant expression, immunolocalization, and demonstration of homologous molecules in other species. *Parasitol. Res.* 84:623–631.

Fernando Simón is Full Professor of Parasitology of the Department of Animal Biology and Parasitology, Faculty of Pharmacy and Institute of Biomedical Research of Salamanca (IBSAL), University of Salamanca, Salamanca, Spain.



Rodrigo Morchón is Assistant Professor Doctor (Ph.D.) of the Department of Animal Biology and Parasitology, Faculty of Pharmacy and Institute of Biomedical Research of Salamanca (IBSAL), University of Salamanca, Salamanca, Spain.



Mar Siles-Lucas is a Research Scientist in the Spanish National Research Council in Salamanca. She graduated from the Universidad Complutense (Madrid, Spain) and worked as a Postdoctoral and research fellow at the Institute of Parasitology in Berne, Switzerland, and the Rio Grande do Sul University (Porto Alegre, Brazil). She works with helminth parasites, focusing on the development of new diagnostic and control tools.



Continued next page

Javier González-Miguel graduated in Biology at the University of Salamanca, Salamanca, Spain, in 2007. He is currently a Ph.D. student with Professor Fernando Simón in the Laboratory of Parasitology at the Faculty of Pharmacy and Institute of Biomedical Research of Salamanca (IBSAL). His research is focused on the molecular aspects of the parasite-host relationships in cardiopulmonary dirofilariosis.



Elena Carretón is a graduate in Veterinary Medicine at the University of Las Palmas de Gran Canaria, Las Palmas, Spain. She is currently a Ph.D. student with Professor J. Alberto Montoya-Alonso, working on the cardiopulmonary pathology of small animals.



Isabel Mellado graduated in Biology at the University of Salamanca, Salamanca, Spain. She works at the spin-off Bioseguridad y Análisis Inmunológicos S.L.



Jose Alberto Montoya-Alonso is Full Professor of Animal Medicine of the Department of Animal Pathology at the Faculty of Veterinary Medicine and Head of the Veterinary Medicine Service of the University of Las Palmas de Gran Canaria, Las Palmas, Spain.

